

SPECIAL CASES
DEPARTMENT OF PROSTHODONTICS, CROWN BRIDGES AND
IMPLANTOLOGY

AUGUST-2026

Case No:1

Patient name: Mehaboob bi

Age: 70 years

Op no: 41890

Treatment done: Cu-sil denture



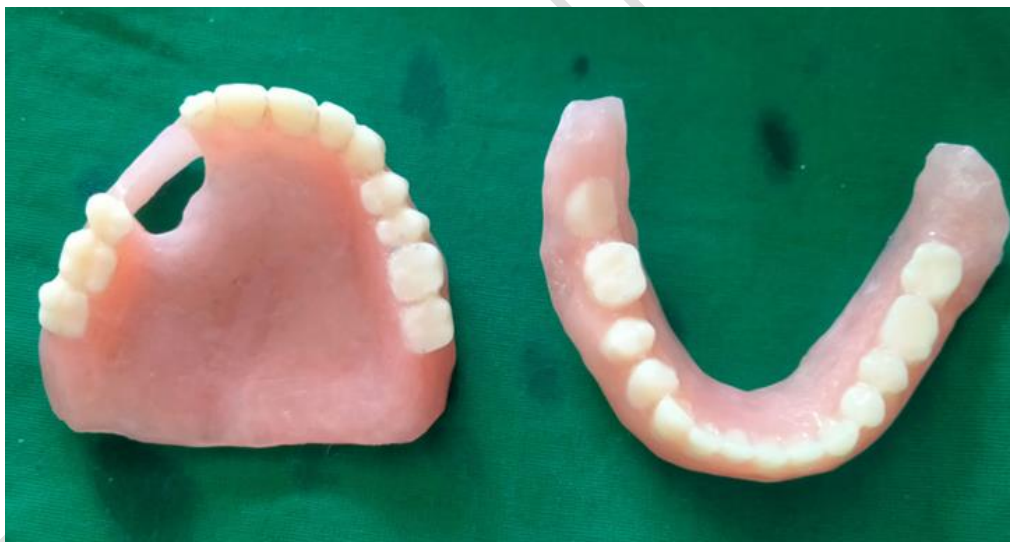

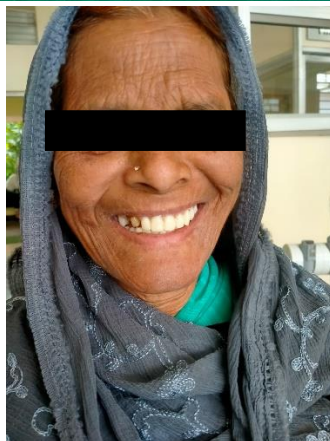

cu-sil denture

Case no :2

Patient name: Chandrashekar

Age: 70 years

Op No.:21284

Treatment done: Flabby ridge complete denture done using window technique



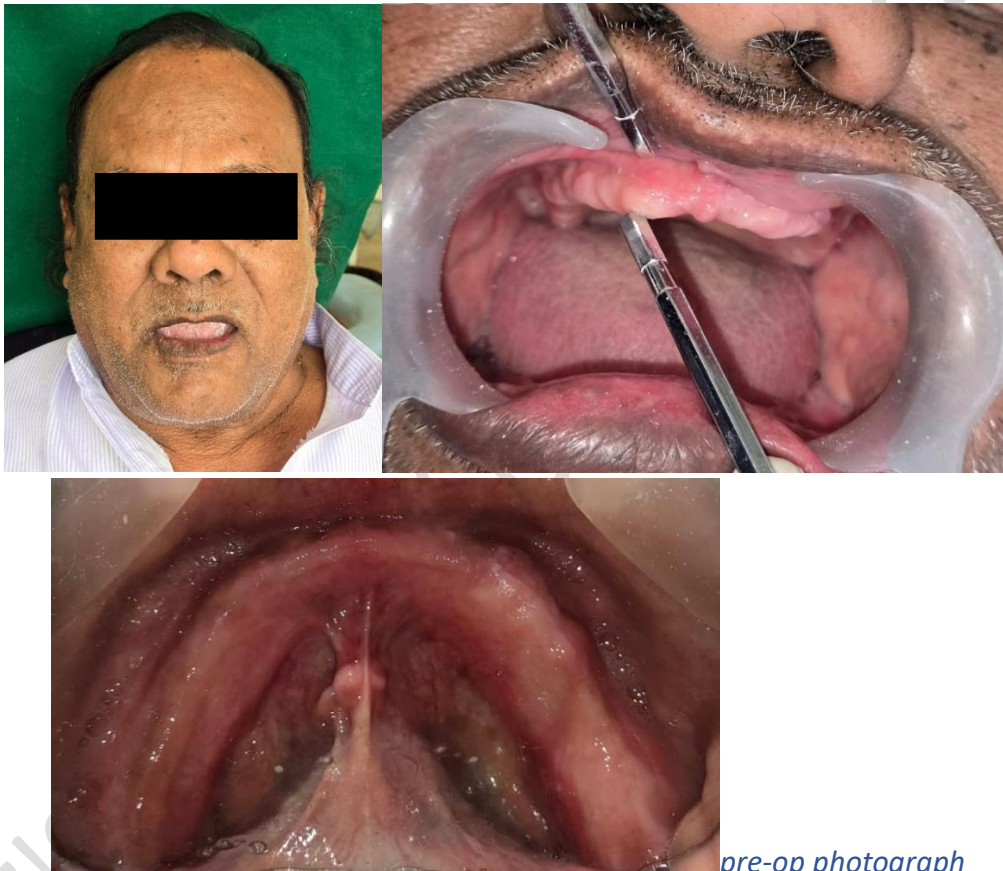

pre-op photograph



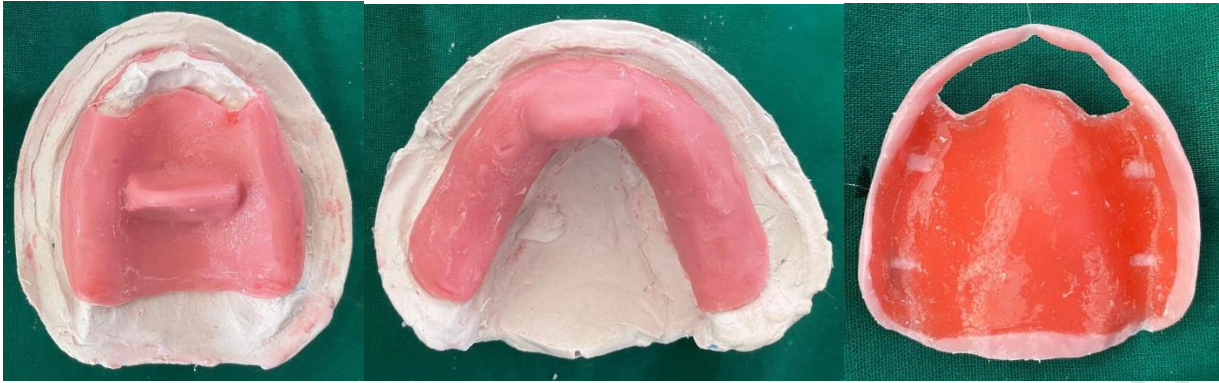

special tray prepared for flabby ridge case with window technique



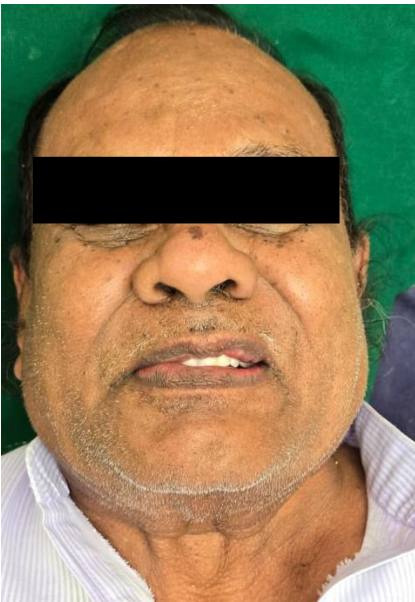

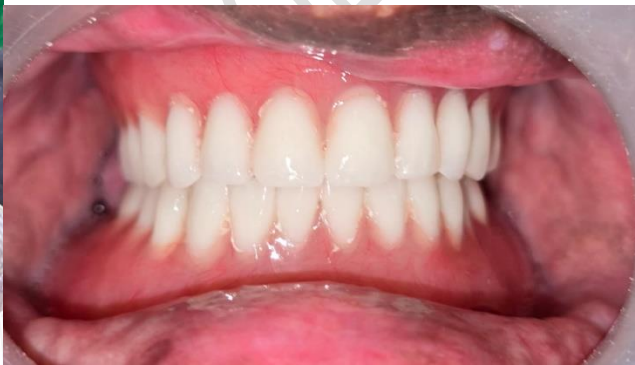

post-op photograph
