

SPECIAL CASES

DEPARTMENT OF PROSTHODONTICS, CROWN BRIDGES AND IMPLANTOLOGY

JULY-2026

CASE NO 1:

Patient name: Vinod Kumar

Age: 17years

OP No: 17861

Treatment done: Anterior Zirconia Bridge



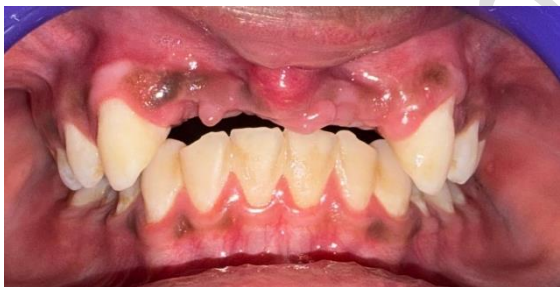

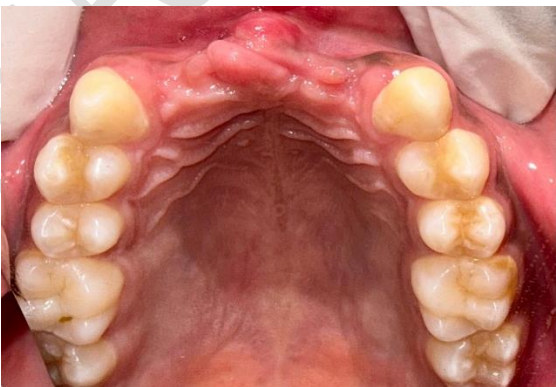

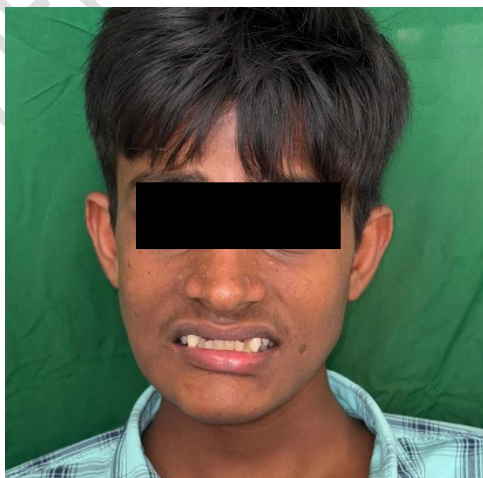

pre-op photographs



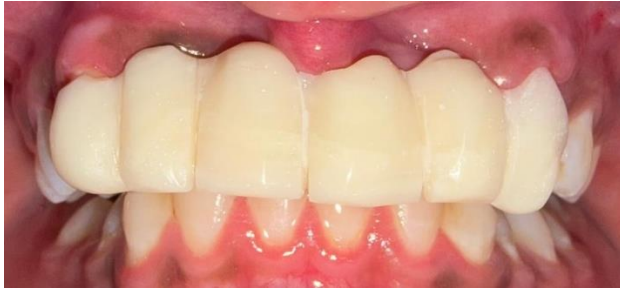

Temporary crown



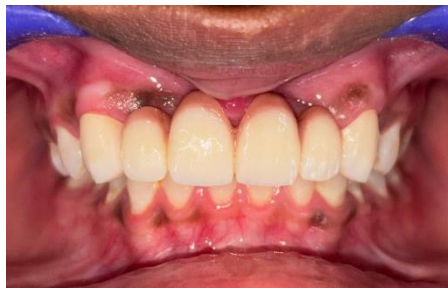

Post-Op Photographs

CASE No 2

Patient name: Tatha rao

Age: 55 years

OP.No.:

Treatment done: Over denture with ball and stud attachment irt mandibular arches and conventional maxillary arch



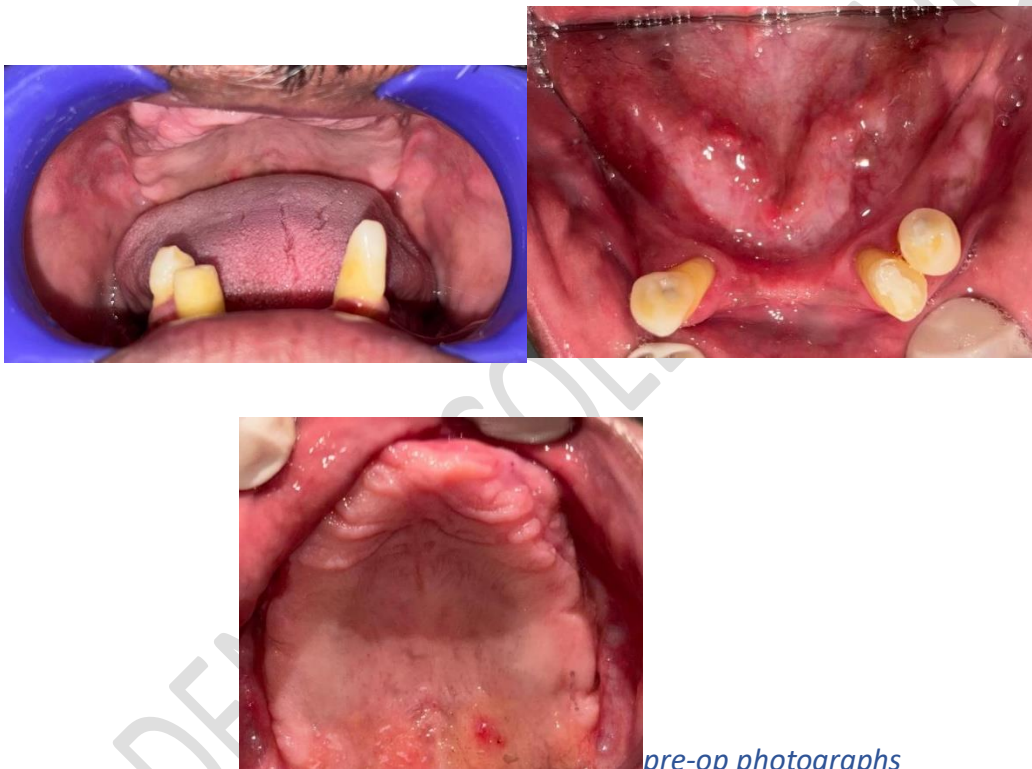

pre-op photographs



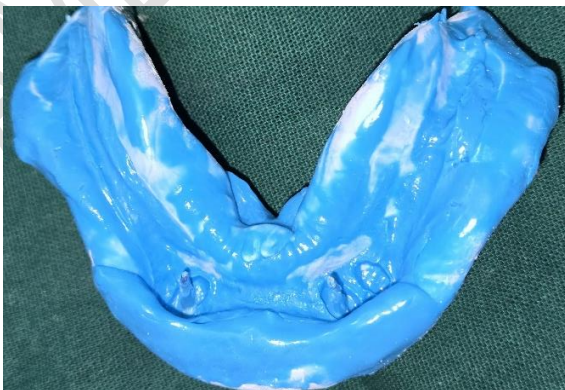

Custom post attachment impression



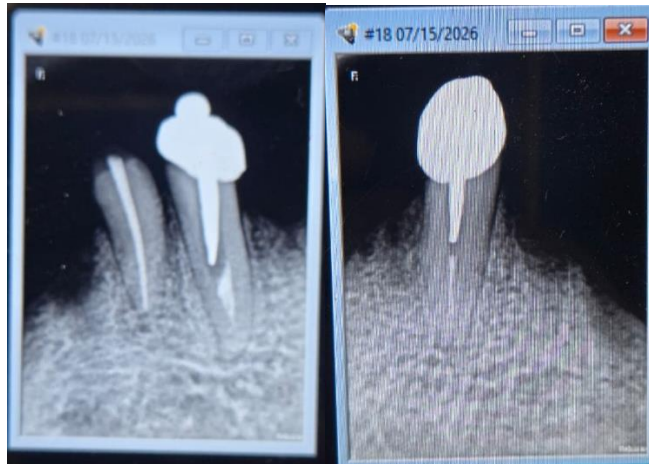

post space radiographs



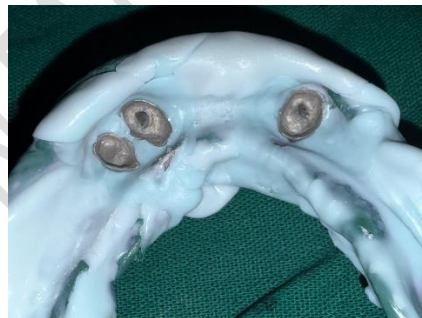

secondary impression with border moulding



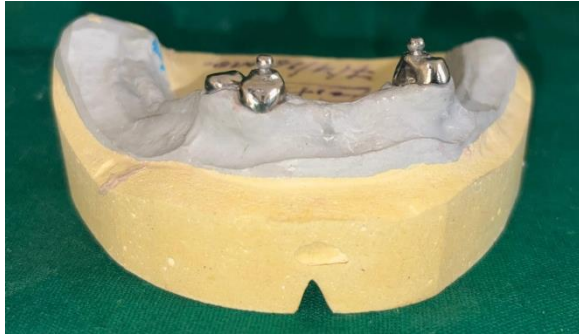

stud attachments fabricated



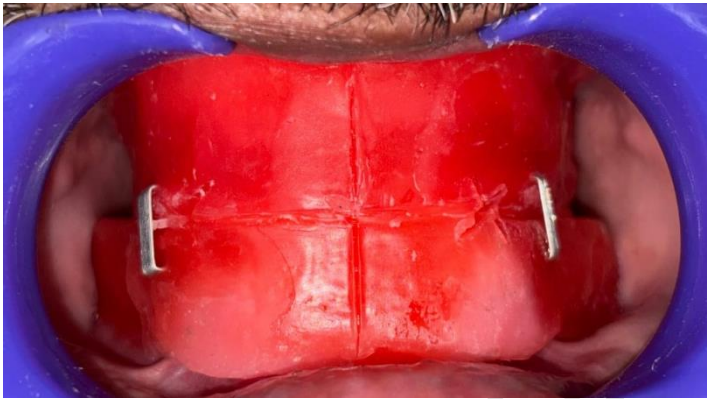

Jaw relation



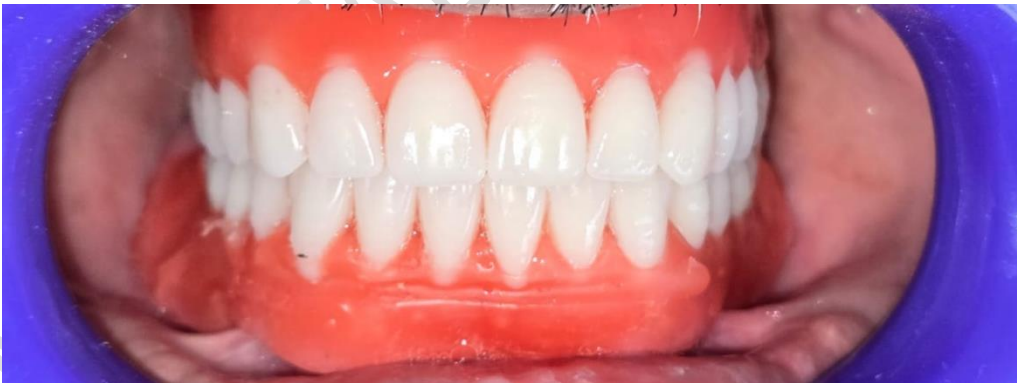

Try -in done



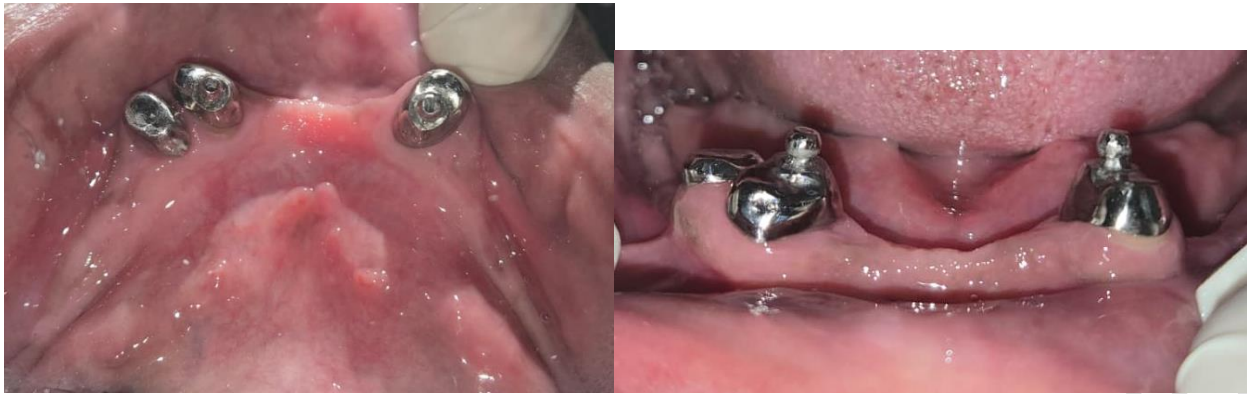

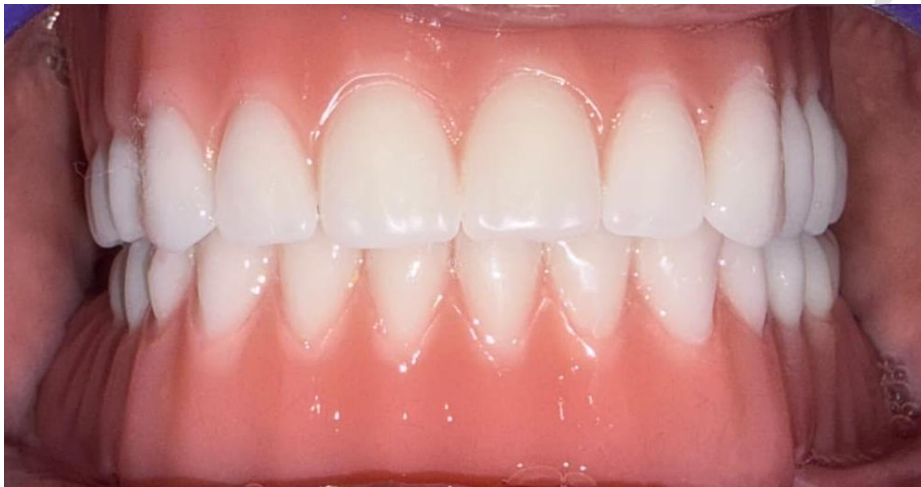

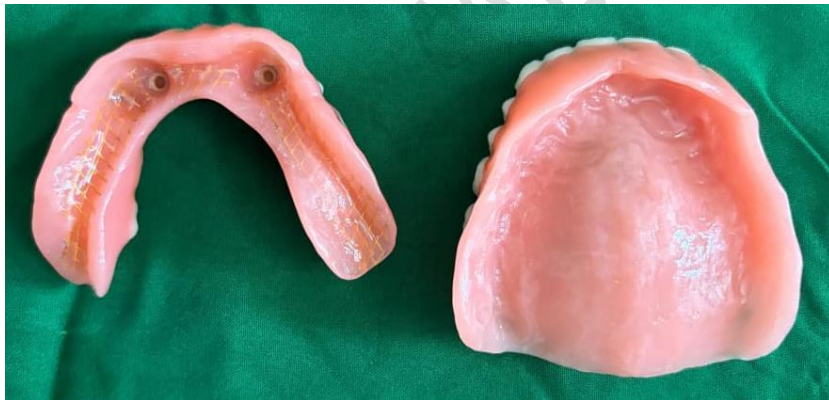

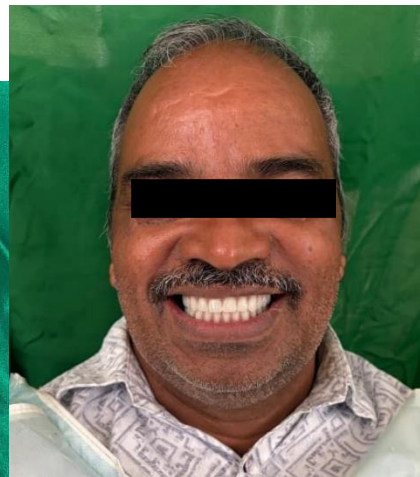

Post-op photographs -Maxillary conventional denture and mandibular over denture with ball and stud attachment
