

SPECIAL CASES
DEPARTMENT OF PROSTHODONTICS, CROWN BRIDGE AND
IMPLANTOLOGY

June 2026

Case No.1

1. Patient name: Sujatha
2. Age: 55 yrs
3. Op.No:5566
4. Treatment done: Cast partial denture with Precision attachment



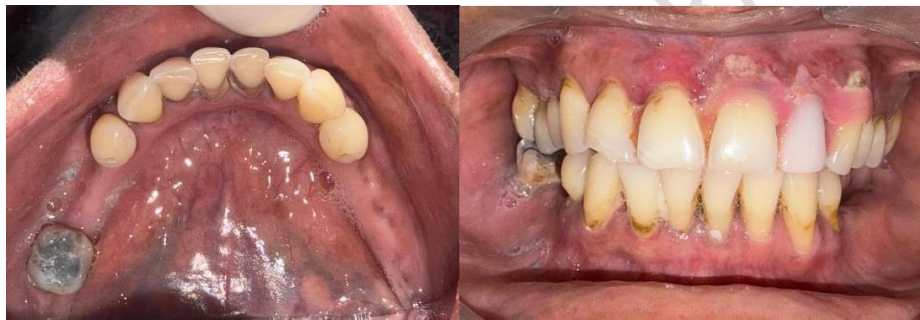

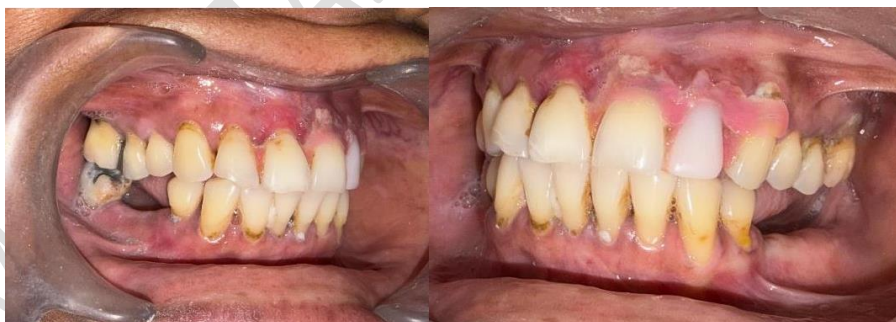

Pre-op photographs



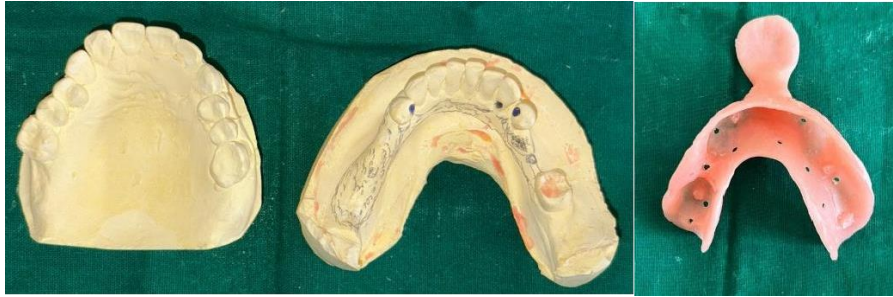

Casts and custom tray prepared



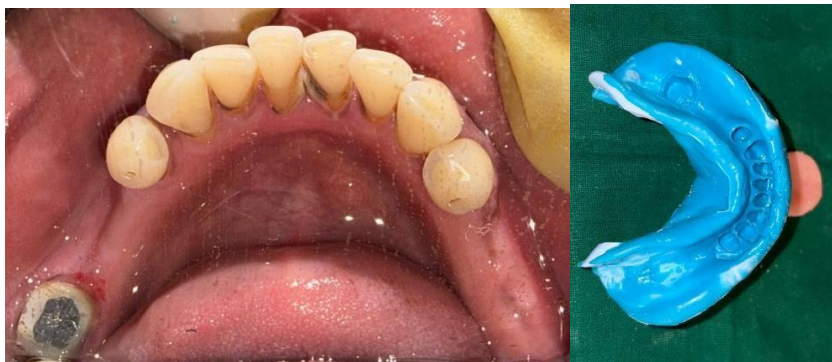

Rest seats prepared, tooth prepared irt 37 and secondary impression made



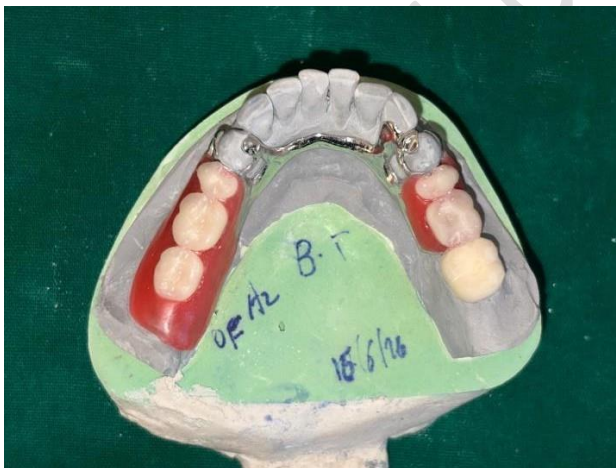

try-in done



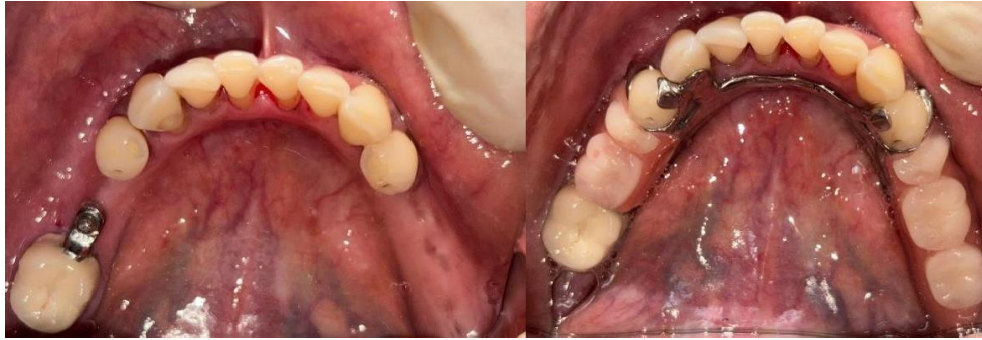

Crown irt 37 with precision attachment and cast partial denture irt mandibular arch

CASE NO.2

1. Patient name: Mahesh Mahtur
 2. Age: 54 yrs
 3. Op.No: 14826/526
 4. Treatment done: Metal Reinforced Complete denture
-



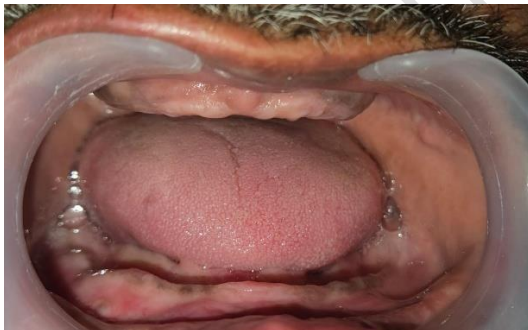

Pre-Op photograph



master casts prepared



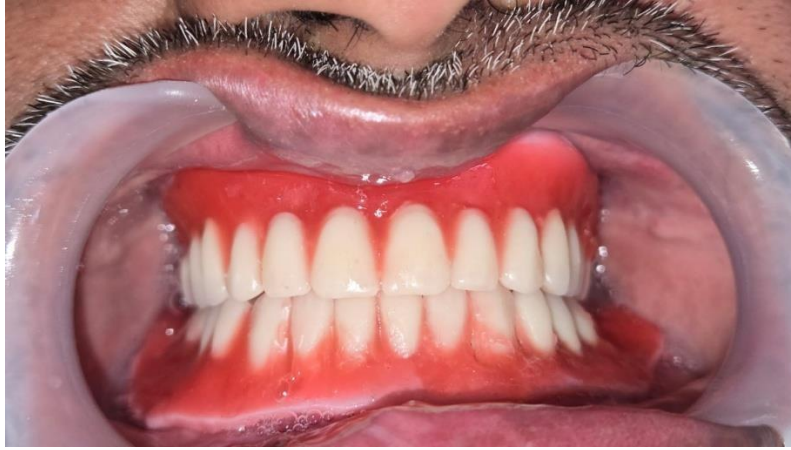

try-in done



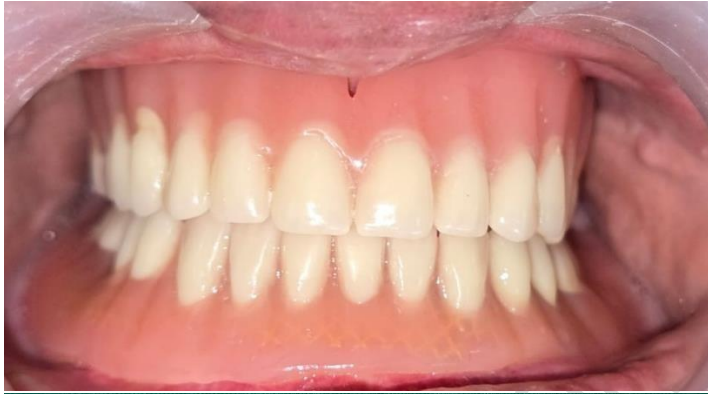

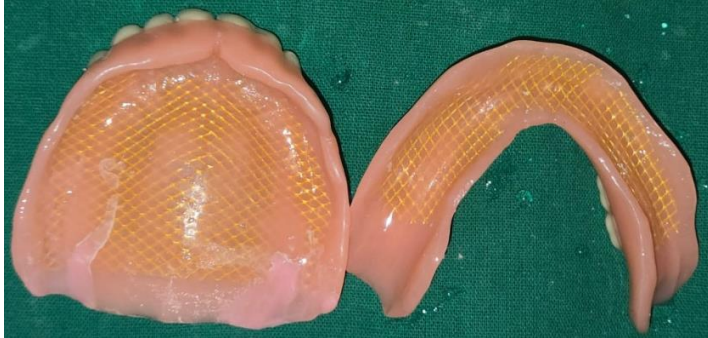

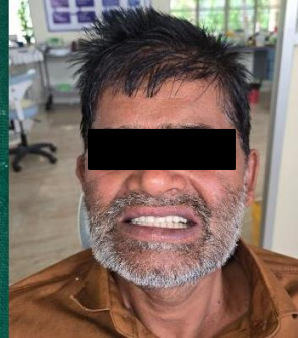

Final insertion done