

AME's DENTAL COLLEGE AND HOSPITAL, RAICHUR

**DEPARTMENT OF PERIODONTOLOGY AND ORAL
IMPLANTOLOGY**

[SPECIAL CASES DONE FROM JULY 2026]

WINGSPAN TECHNIQUE



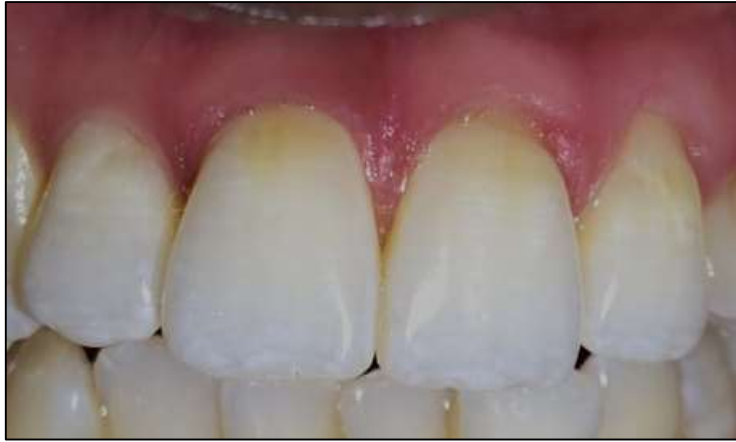

PRE OPERATIVE VIEW



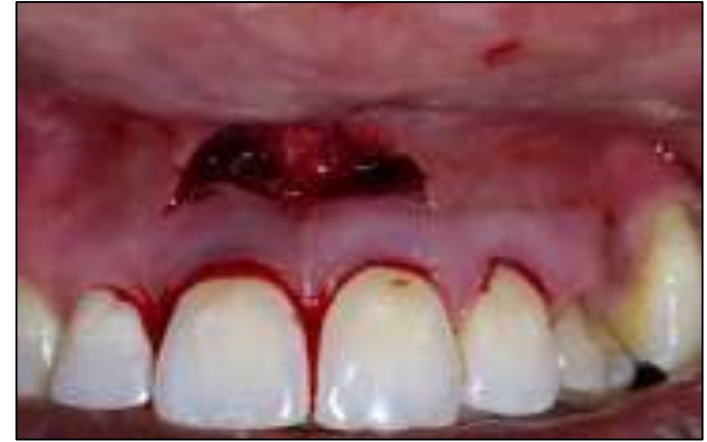

WINGSPAN INCISION



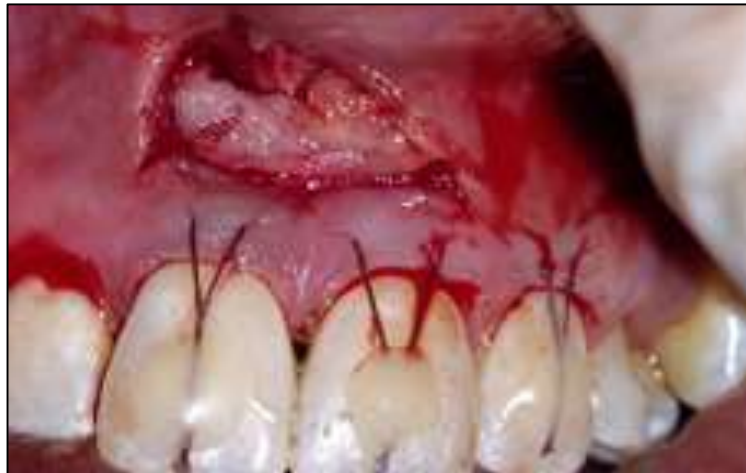

TPRF PLACED WITH ANCHOR SUTURES



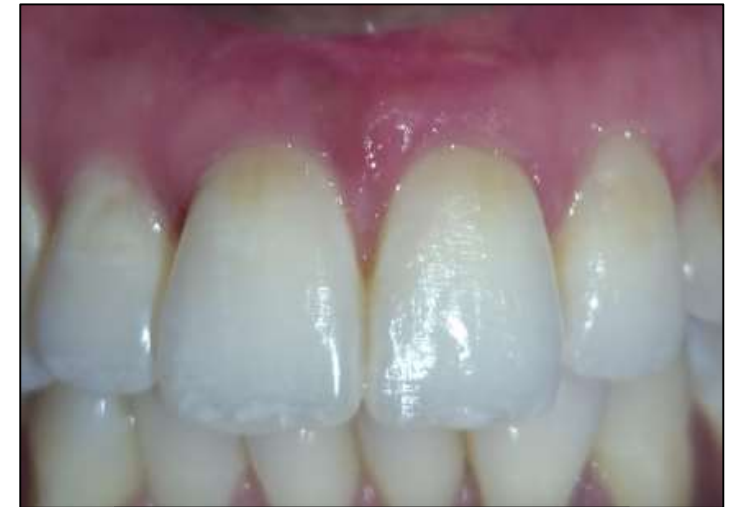

3 MONTH FOLLOW UP

GUM DROP TECHNIQUE



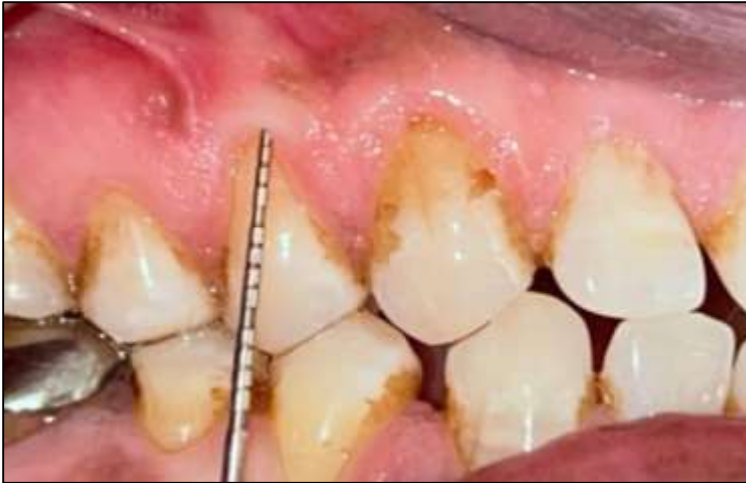

PRE OPERATIVE VIEW



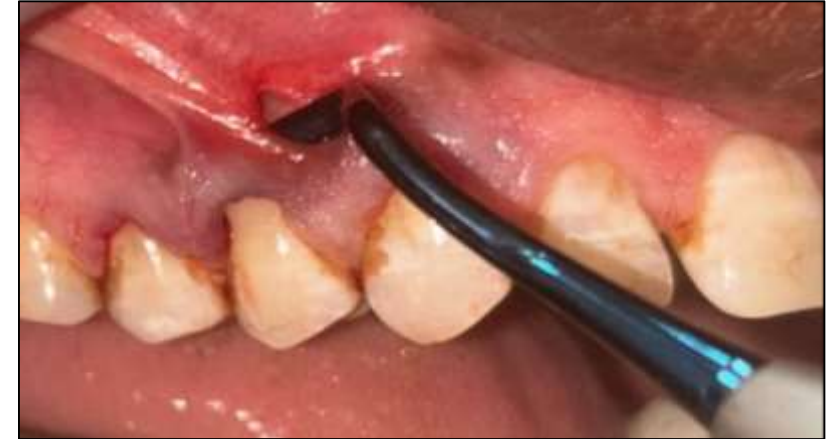

GDT WITH VISTA INSTRUMENT



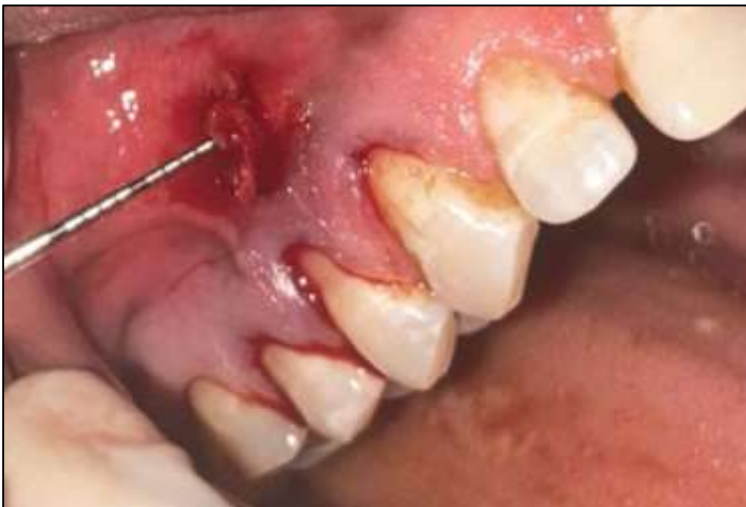

PLACEMENT OF TPRF



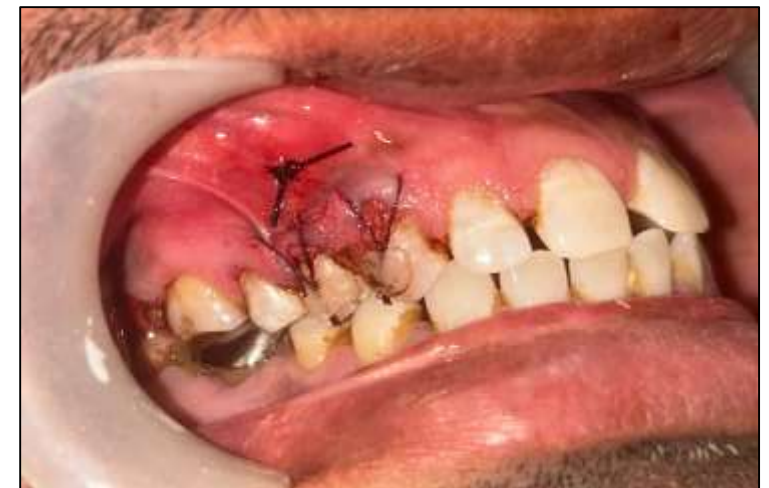

POST OPERATIVE VIEW

RIDGE AUGMENTATION



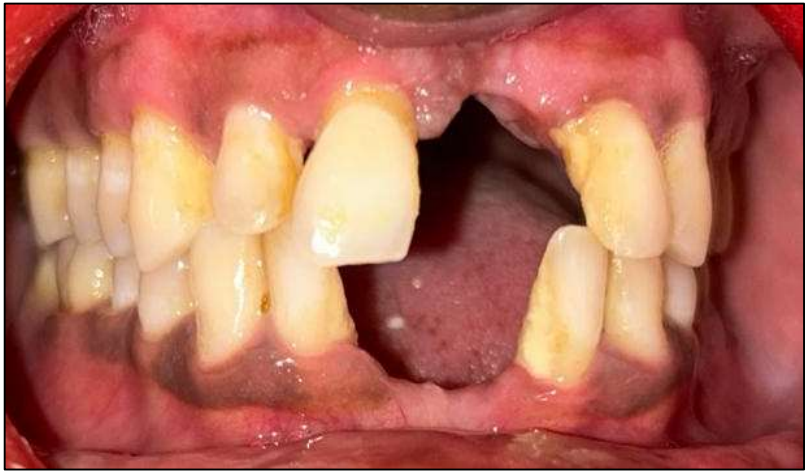

PRE OPERATIVE VIEW



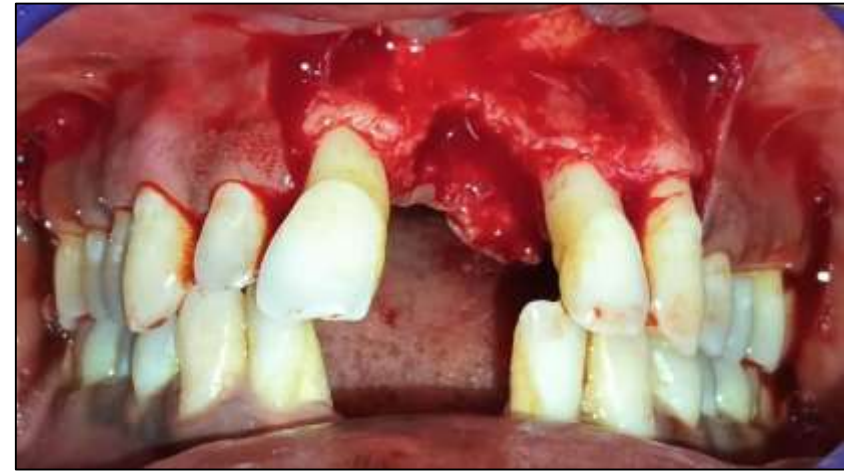

EXPOSED DEFECT



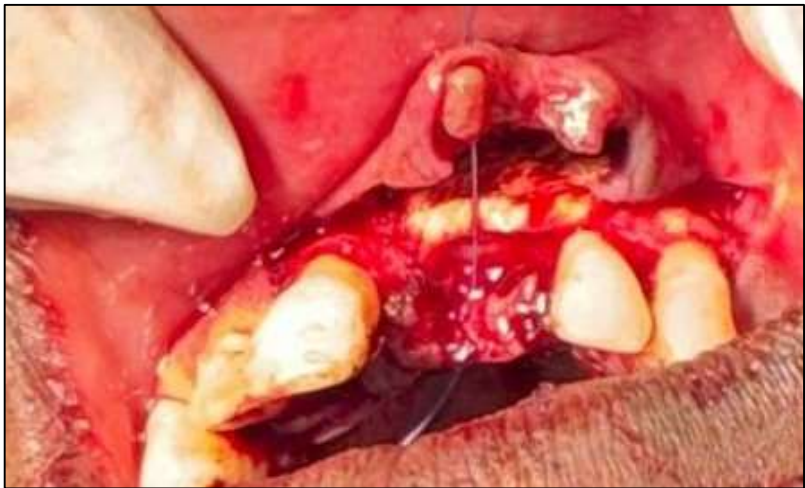

FREE GRAFT PLACED AND SUTURING
DONE



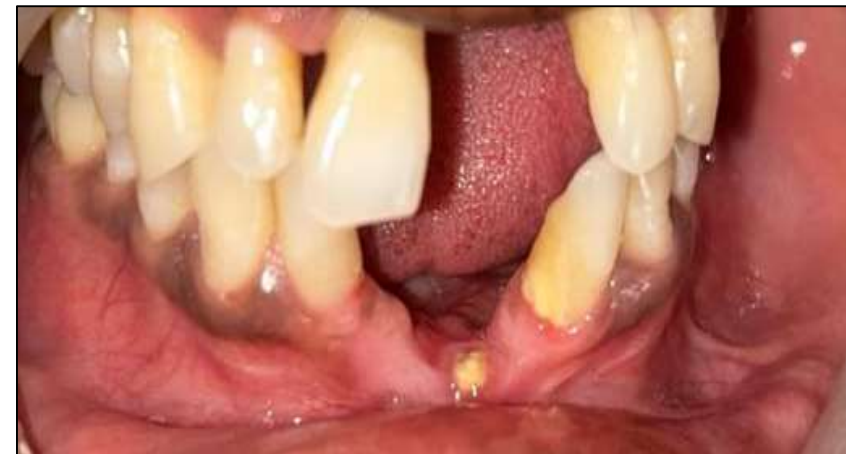

1 YEAR FOLLOW UP

BLEACHING



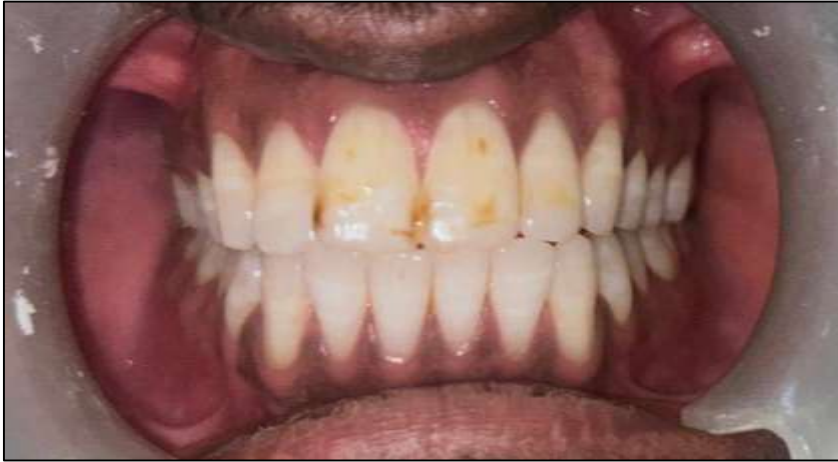

PRE OPERATIVE VIEW



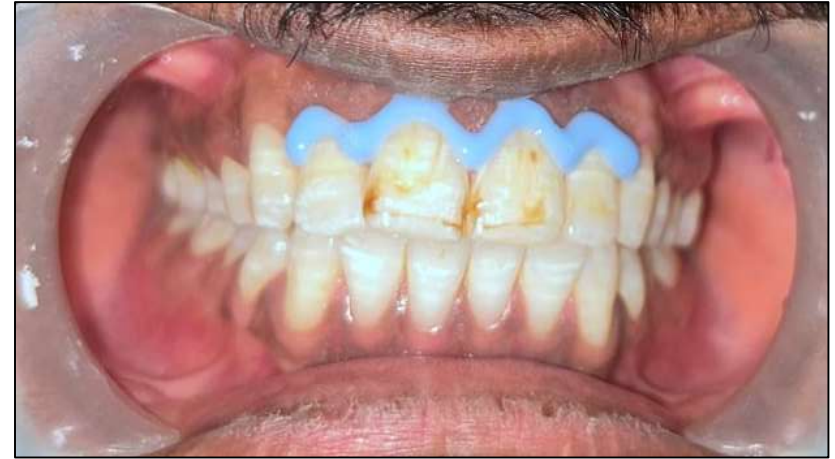

GINGIVAL ISOLATION WITH
LIGHT CURED RESIN BARRIER



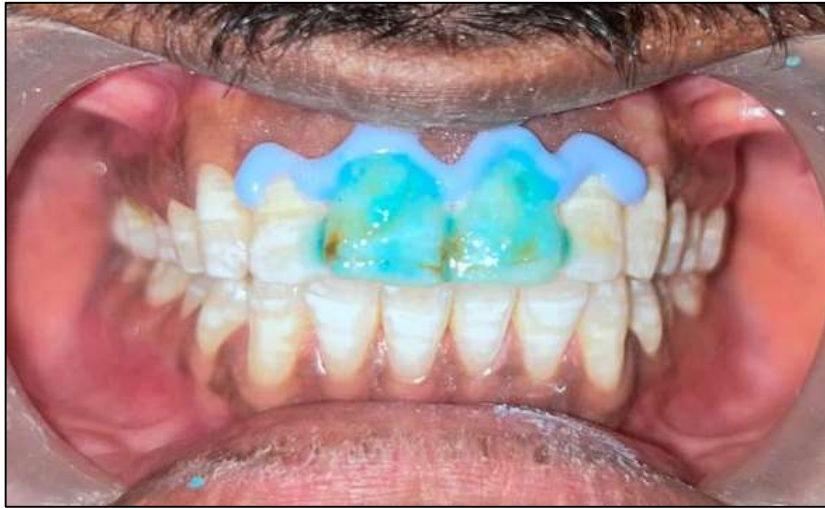

APPLICATION OF BLEACHING GEL



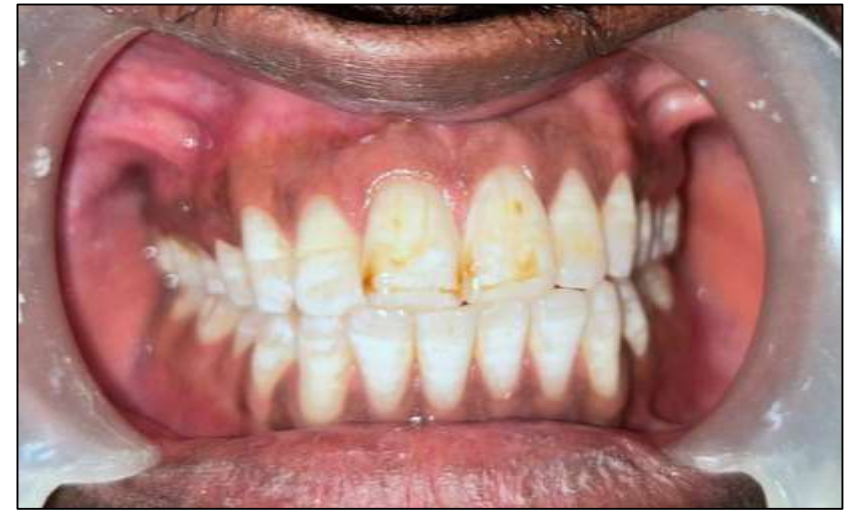

POST OPERATIVE VIEW

FULL MOUTH GINGIVECTOMY



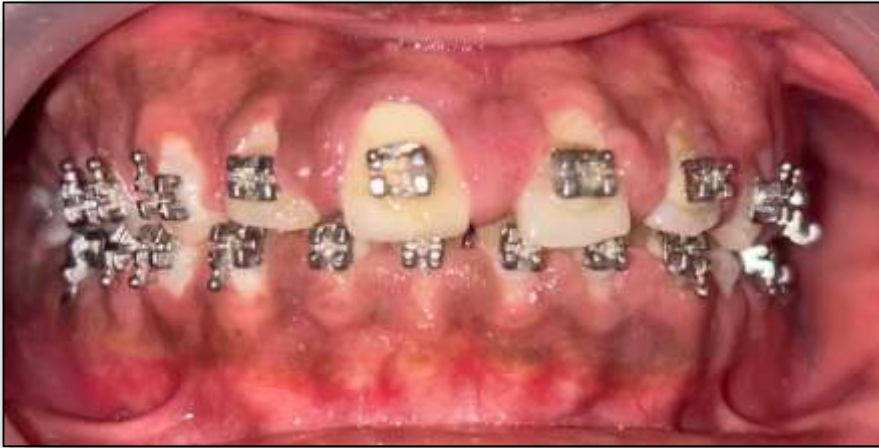

PRE OPERATIVE LABIAL VIEW



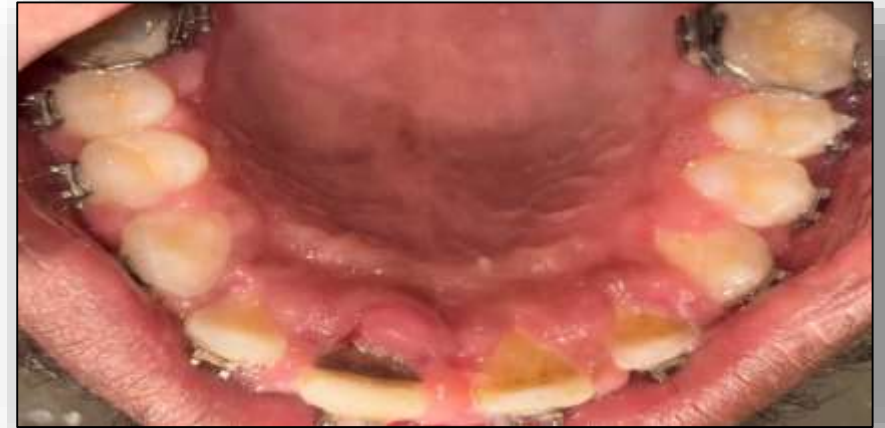

PRE OPERATIVE PALATAL VIEW



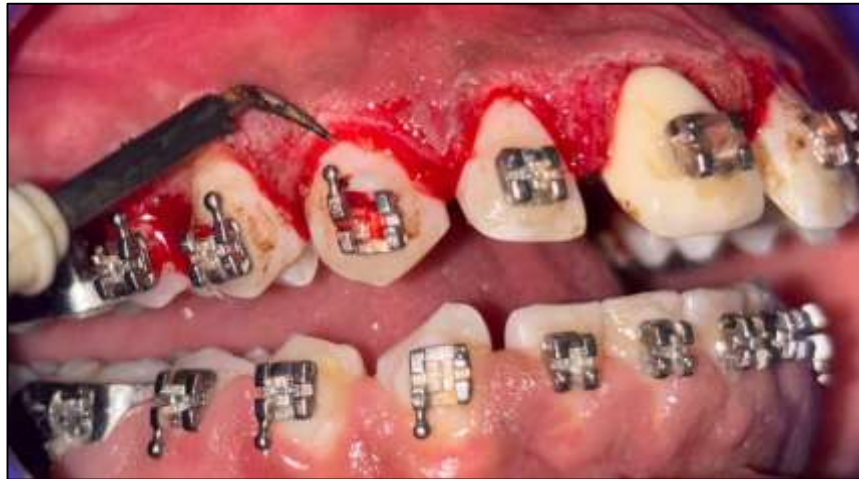

GINGIVECTOMY USING ELECTROCAUTERY



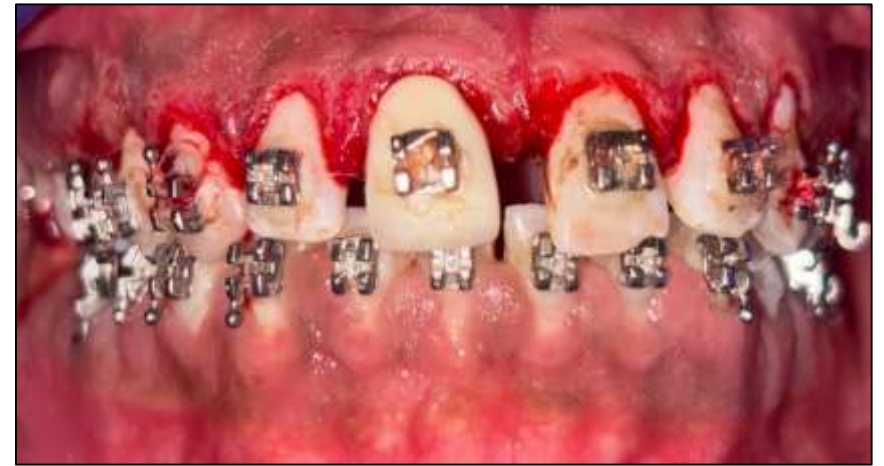

POST OPERATIVE VIEW

INTERLIG SPLINTING



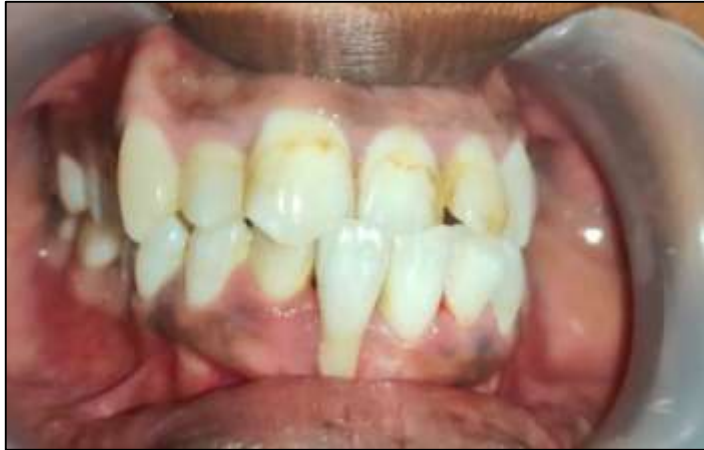

PRE OPERATIVE VIEW



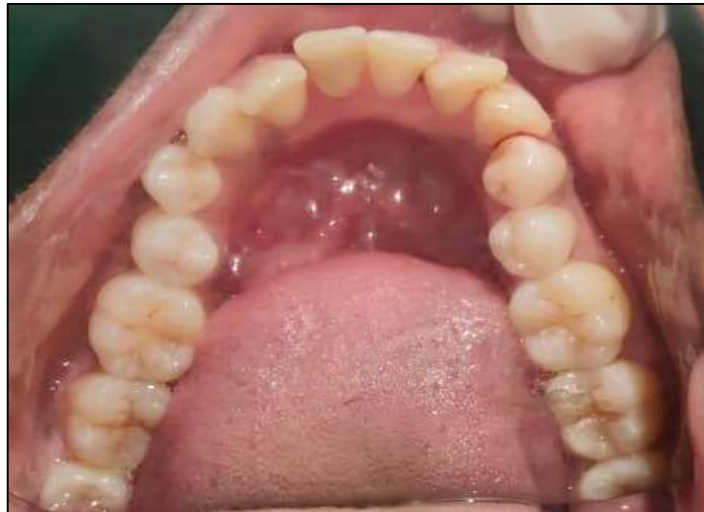

INTRA-ORAL VIEW



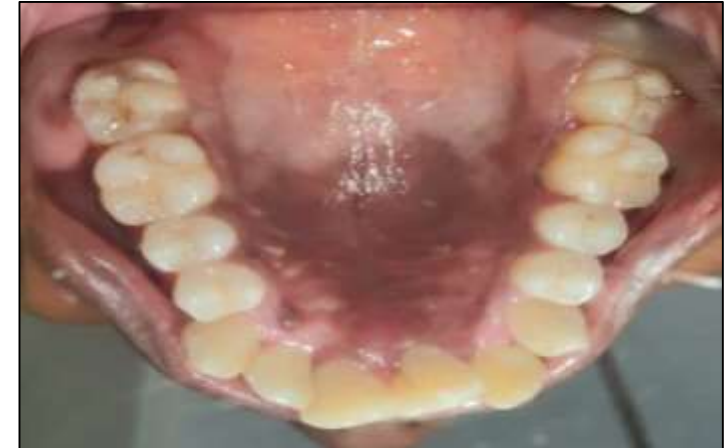

PRE OPERATIVE VIEW



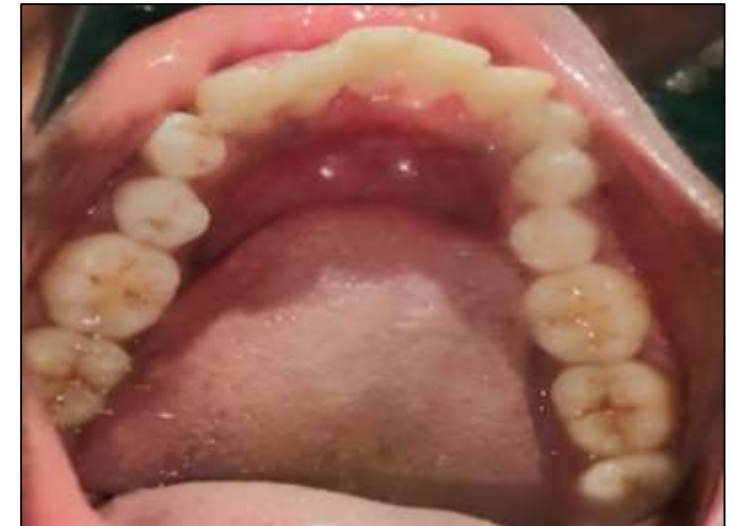

INTERLIG SPLINTING DONE