

**AME's DENTAL COLLEGE AND HOSPITAL,
RAICHUR**

**DEPARTMENT OF PERIODONTOLOGY AND ORAL
IMPLANTOLOGY**

SPECIAL CASES DONE FROM JUNE 2026

LINGUALFRENECTOMY

PATIENTNAME:KEERTHANA

AGE/SEX:18/FEMALE

OPDNUMBER:23560



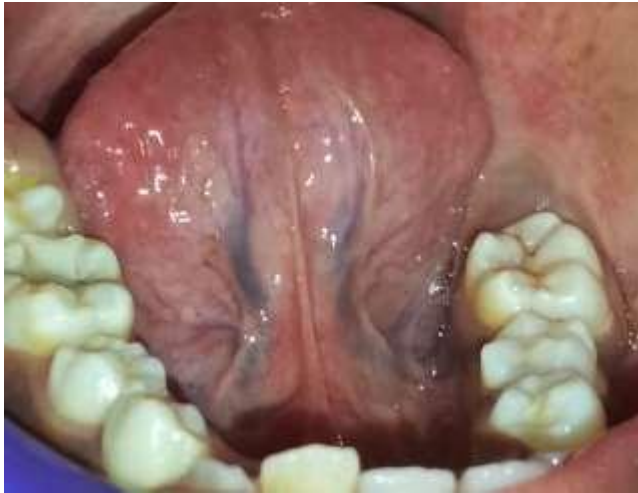

PRE-OPERATIVE



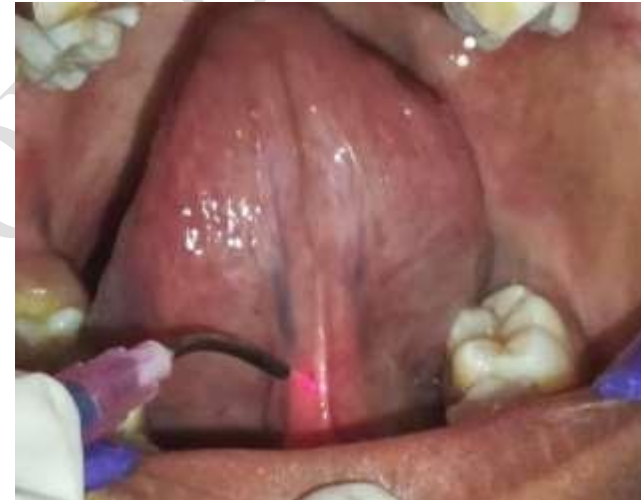

INTRA-OPERATIVE



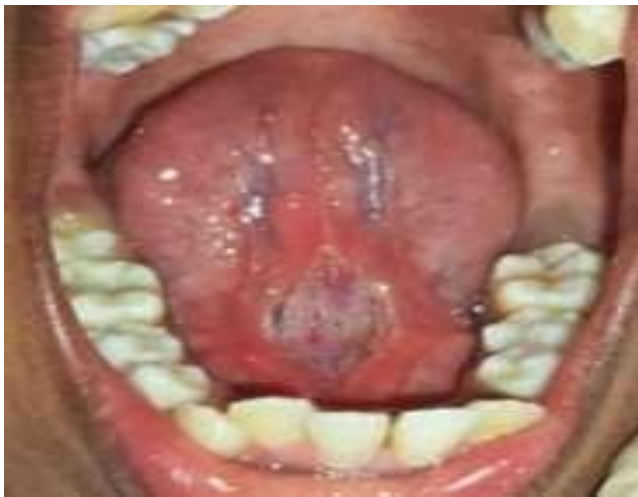

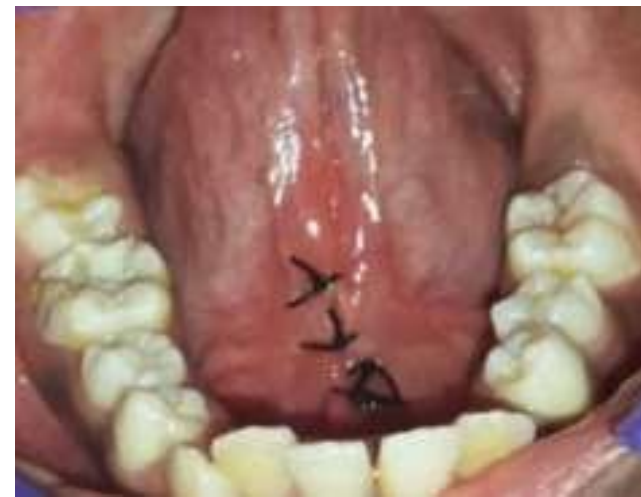

FRENECTOMY DONE

SUTURE PLACED

AME'S DENTAL COLLEGE



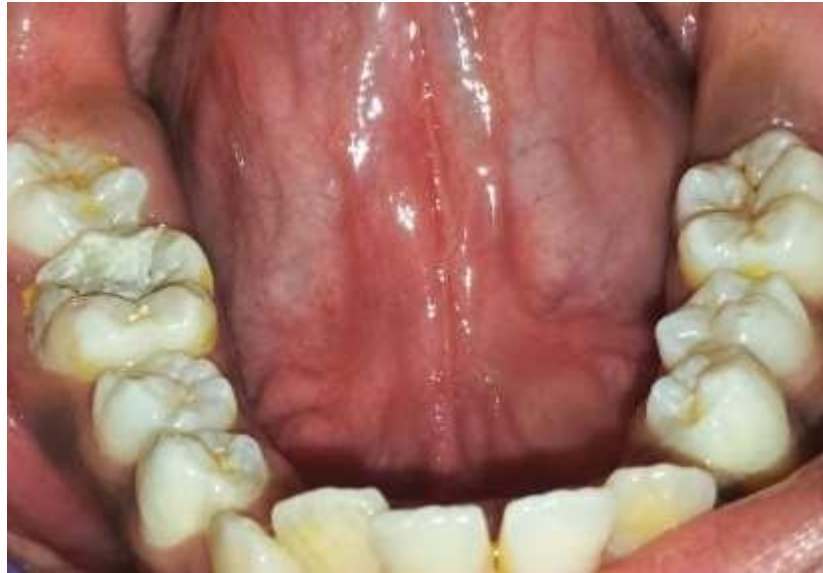

3WEEKSFOLLOWUP

CANINE EXPOSURE

PATIENT NAME: NAGRAJ

AGE/SEX: 26/MALE

OPD NUMBER: 23456



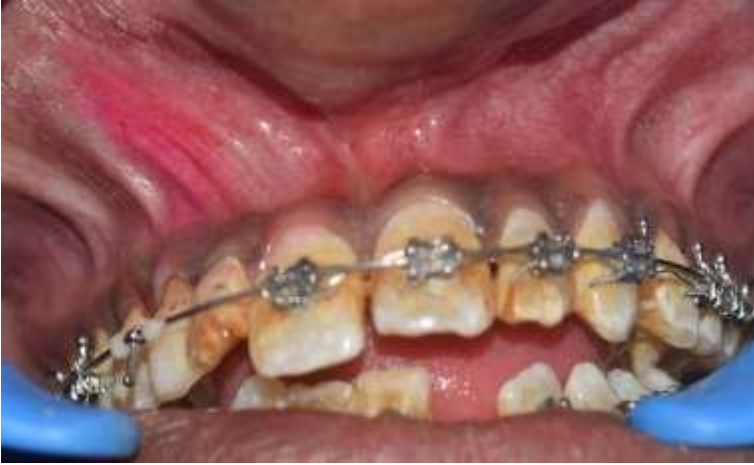

PRE-OPERATIVE



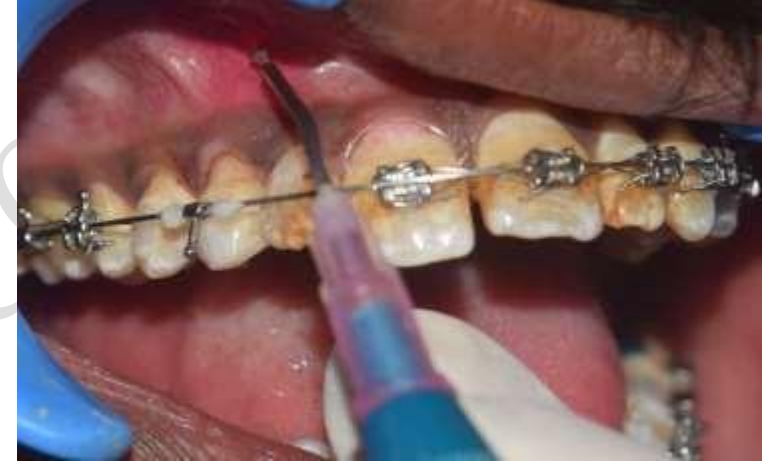

INTRA-OPERATIVE



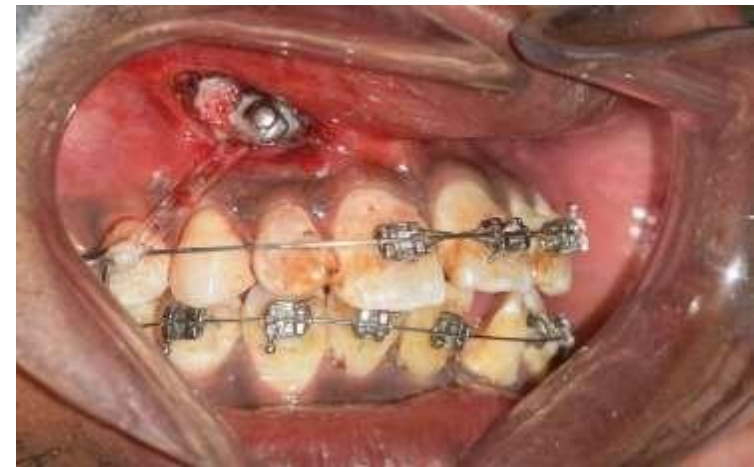

CANINE BRACKETS PLACEMENT DONE



POST-OPERATIVE

AME'S DENTAL COLLEGE

MOCA

PATIENTNAME:PCGOWDA

AGE/SEX:47/MALE

OPDNUMBER:23560



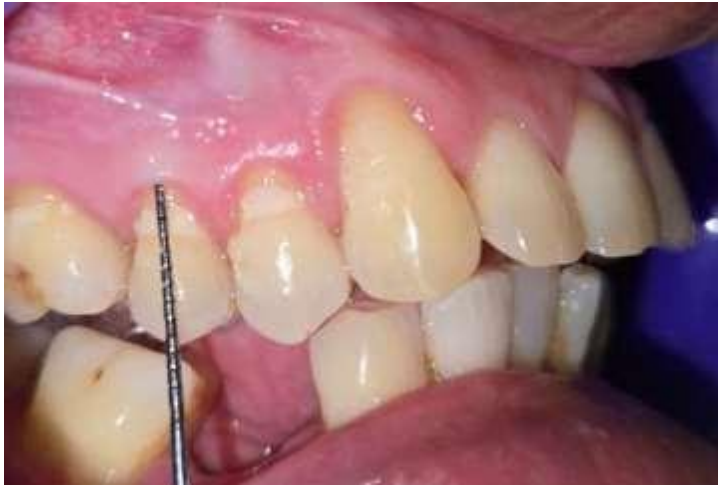

PRE-OPERATIVE



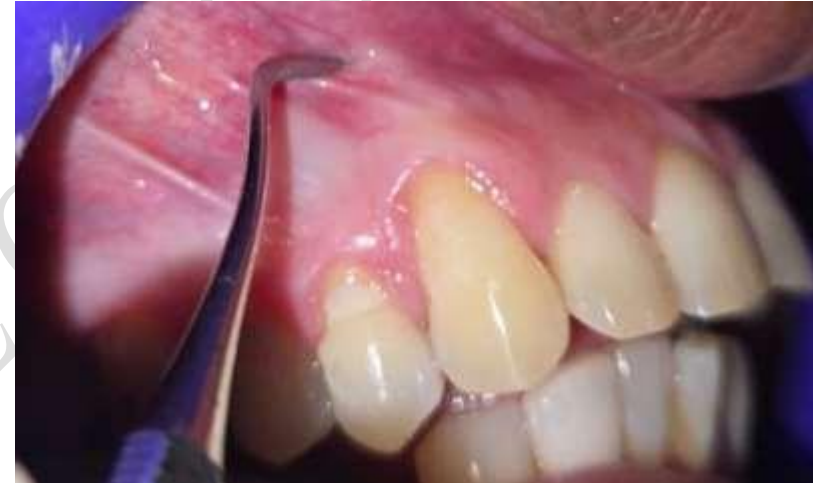

VESTIBULARINCISION



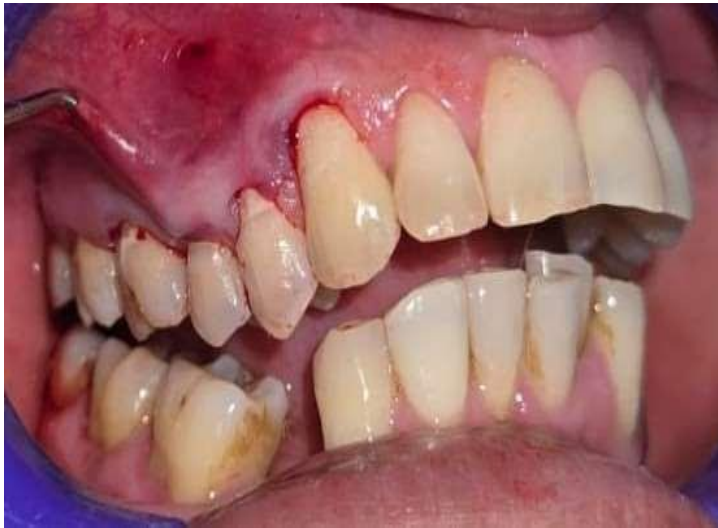

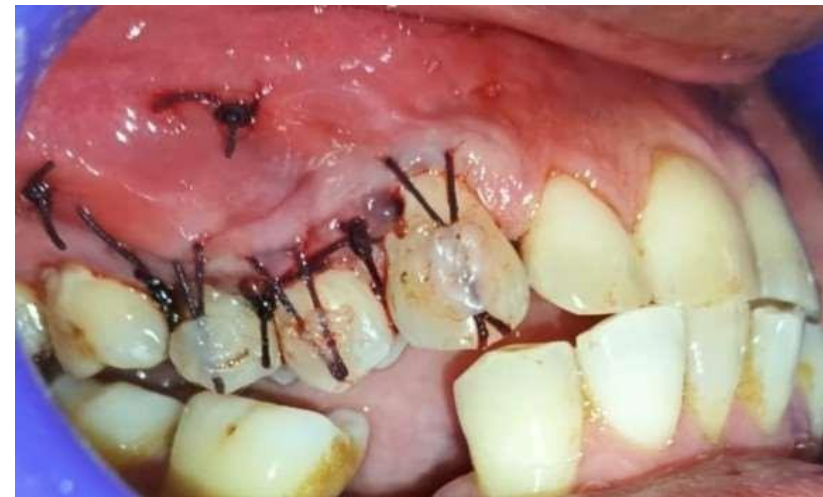

TUNNELINGDONE

SUTUREPLACED

AME'S DENTAL COLLEGE



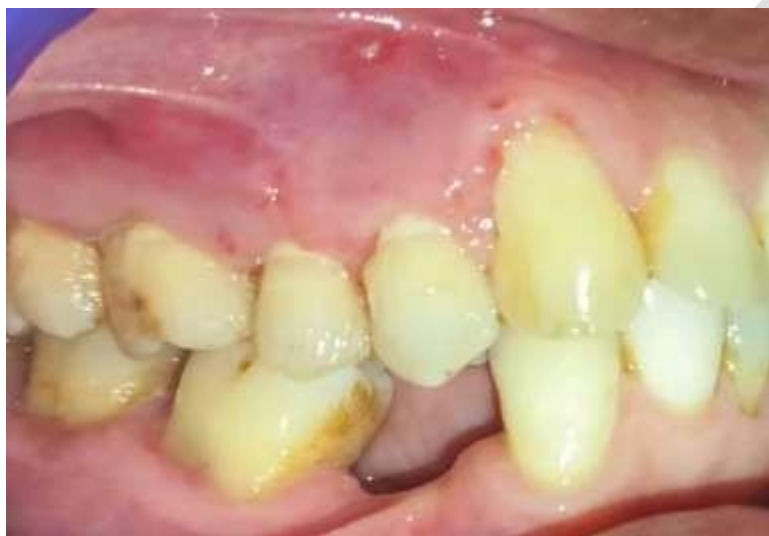

SUTUREREMOVED

LATERALCLOSEDTUNNELTECHNIQUE

PATIENTNAME:GANGANNA

AGE/SEX:27/MALE

OPDNUMBER:37408



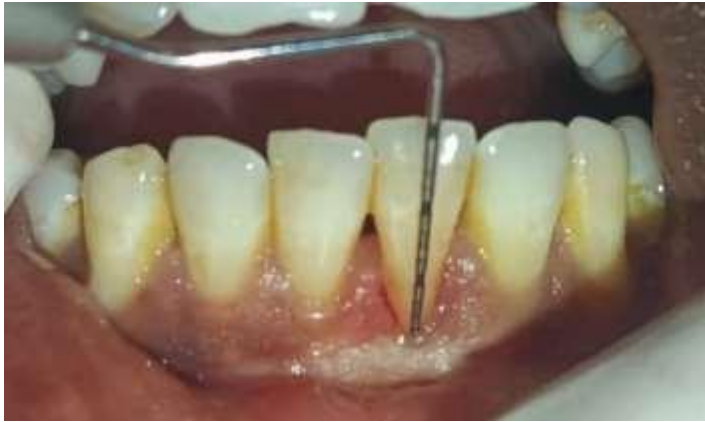

PRE-OPERATIVE



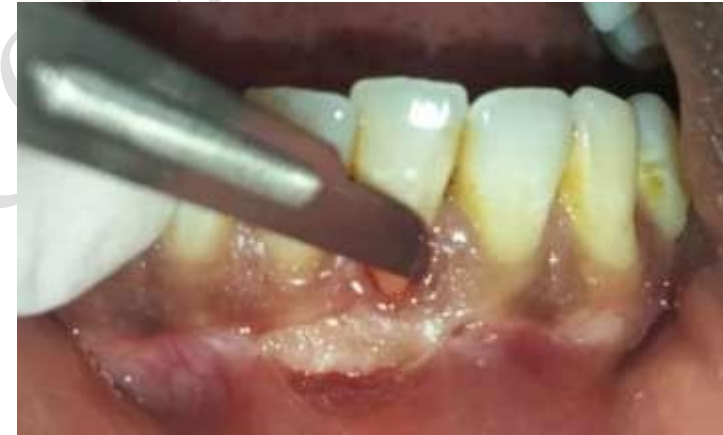

INTRA-SULCULAR INCISION



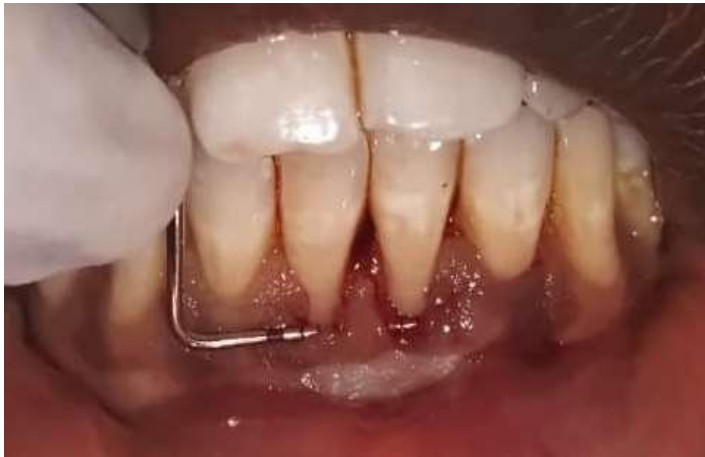

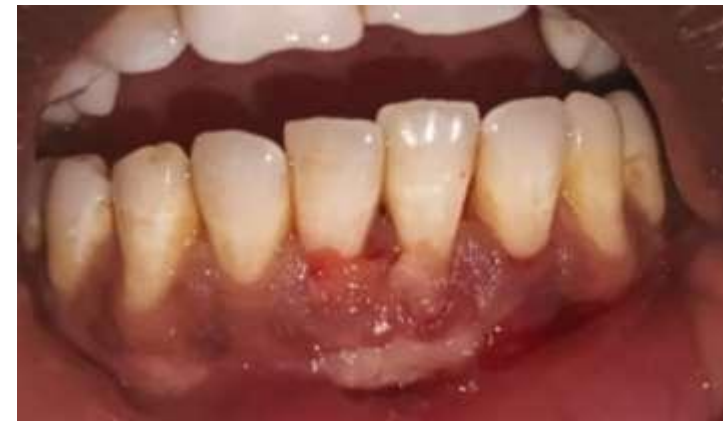

TUNNELINGDONE

T-PRFPLACED

AME'S DENTAL COLLEGE

LATERALCLOSEDTUNNELTECHNIQUE



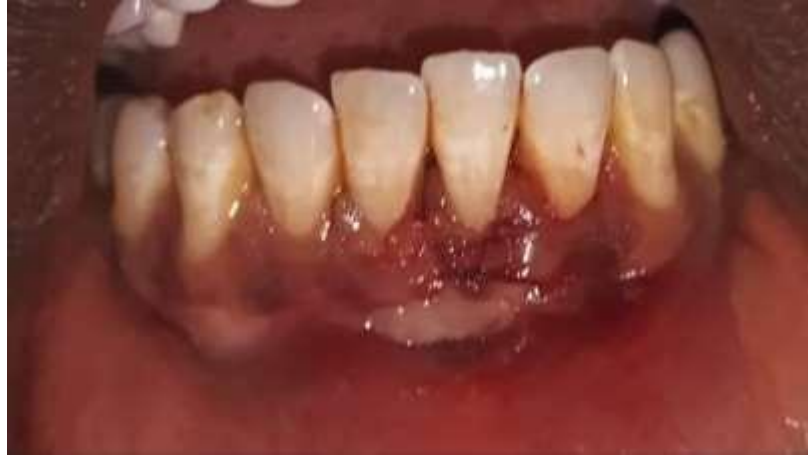

SUTUREPLACED



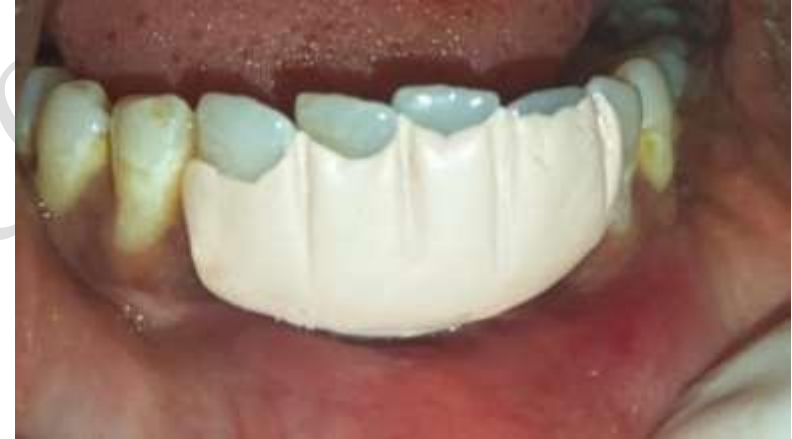

COEPAKPLACED



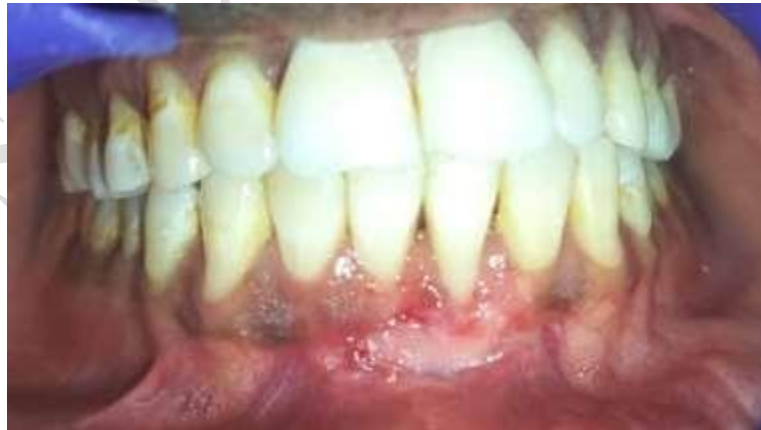

SUTUREREMOVALDONE

AME'S DENTAL COLLEGE

Ridge Augmentation

PATIENTNAME:MALLAYYA

AGE/SEX:40/MALE

OPDNUMBER:11674



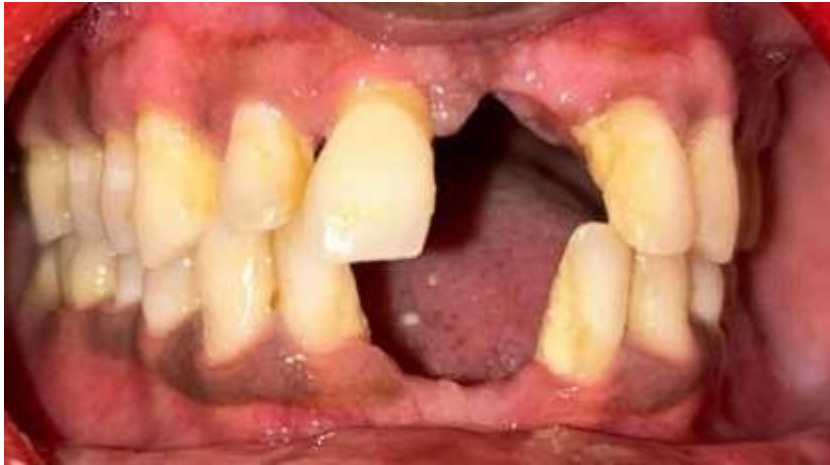

PRE-OPERATIVE



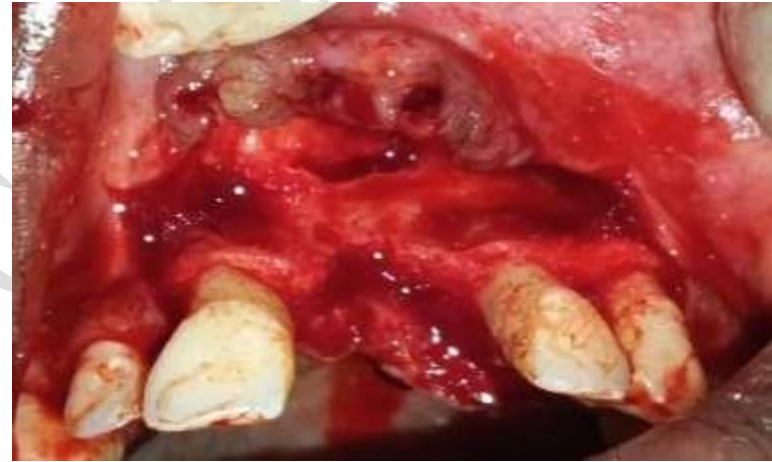

FLAP REFLECTION TILL NASAL FLOOR



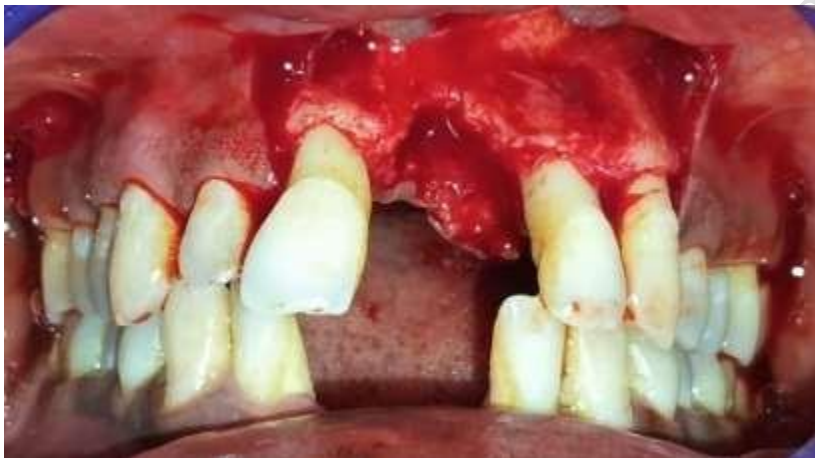

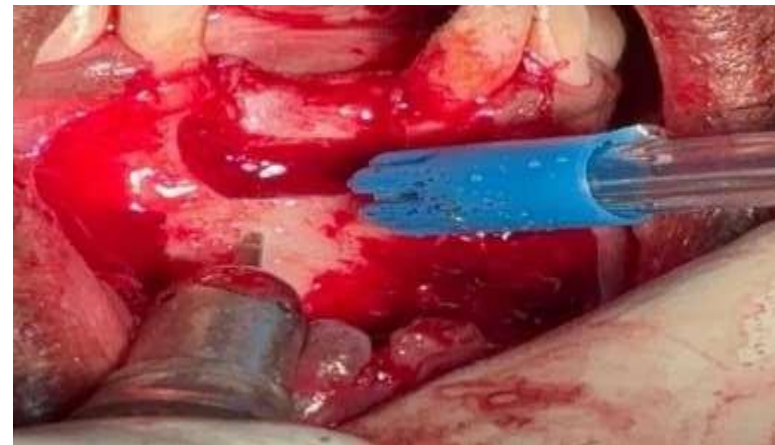

EXPOSED DEFECT SITE

MARKING OF THE DONOR GRAFT SITE

AME'S DENTAL COLLEGE



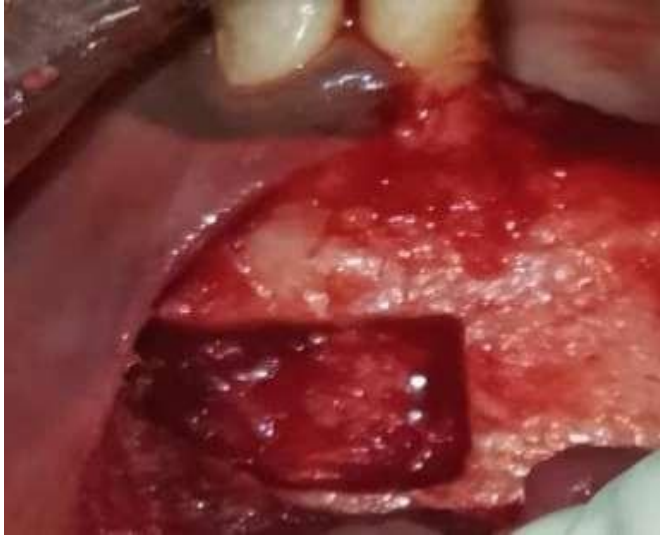

FREEAUTOGENOUSBONEGRAFT
HARVESTEDFROMCHIN



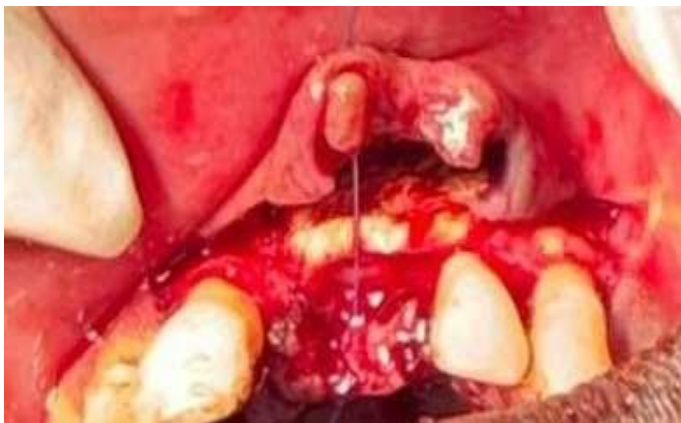

FREEGRAFTPLACEDANDSUTURING DONE



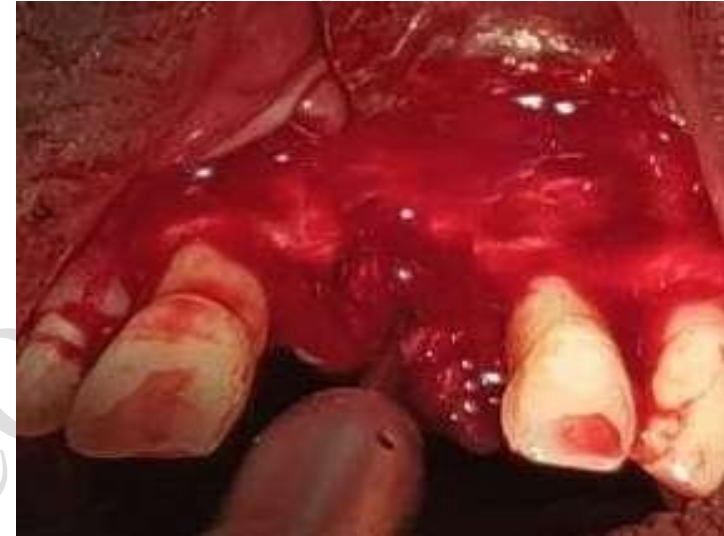

RECIPIENTSITEPREPARATION



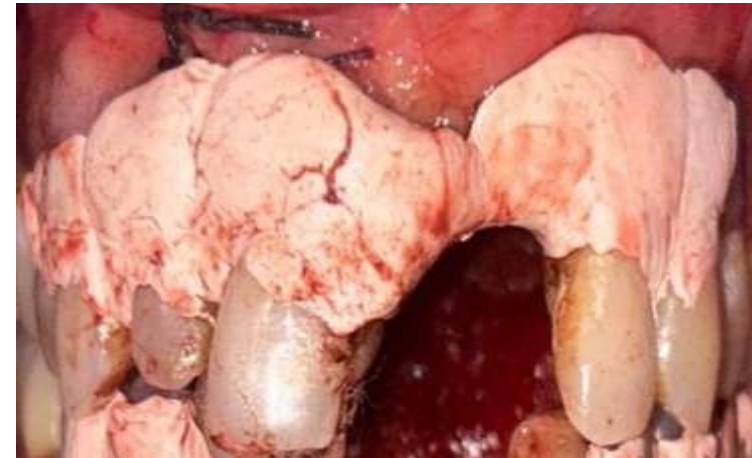

POST-OPERATIVE



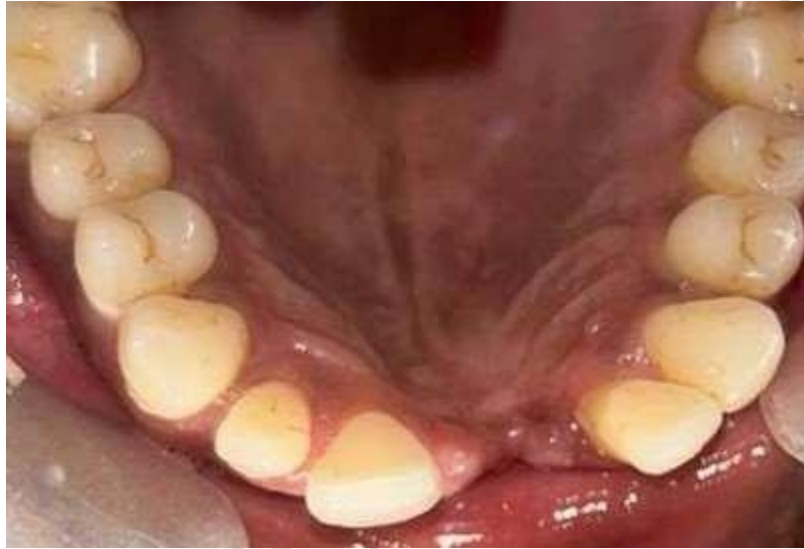

3WEEKSFOLLOWUP