

AESTHETIC MANAGEMENT OF FLUOROSSED TEETH USING McInnes SOLUTION

PATIENT DETAILS

OpNo:10689/901

Date: 23/05/2024

Name:Uday

Age:12years/Male

CHIEF COMPLAINT: Patient complains of staining on teeth.

CLINICAL EXAMINATION:

Teeth present:	165554531211	212263646526
	47468584834241	31327374753637

DIAGNOSTIC SUMMARY: Mild fluorosis

TREATMENT UNDERTAKEN 23/05/2024

- Bleaching using McInnes solution.
- Polishing with pumice.

AESTHETIC MANAGEMENT OF FLUOROSSED TEETH USING MCInnes SOLUTION

PT NAME: UDAY

AGE: 12 YEARS

GENDER: MALE



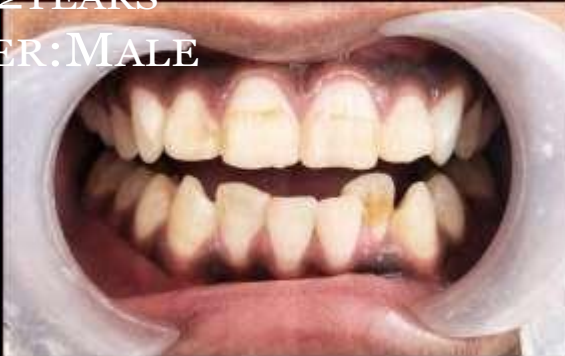

Clinical photograph showing mild fluorosis



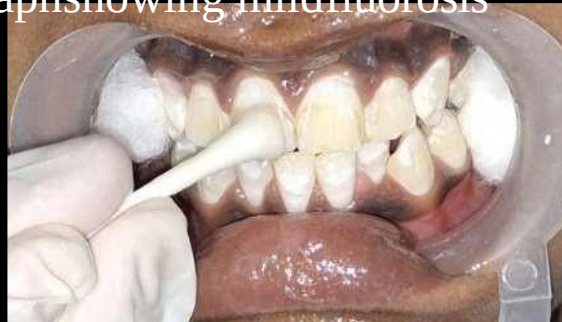

PREOPERATIVE



Preparation of McInnes solution using 30% H₂O₂, 36% HCl and 0.2% Ether

OPERATIVE



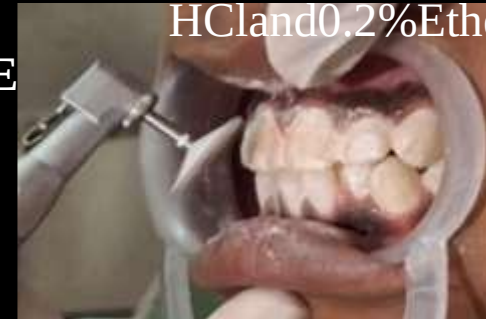

Clinical photographs showing application of McInnes solution followed by



AME'S DENTAL COLLEGE

AESTHETIC MANAGEMENT OF FLUOROSSED TEETH USING GMCI Innes SOLUTION

PT NAME: UDAY AGE: 12
YEARS GENDER: MALE



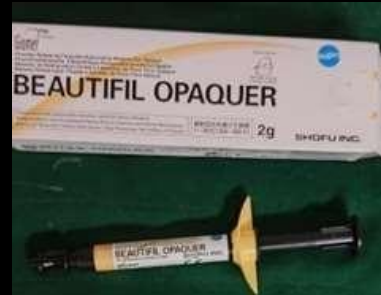

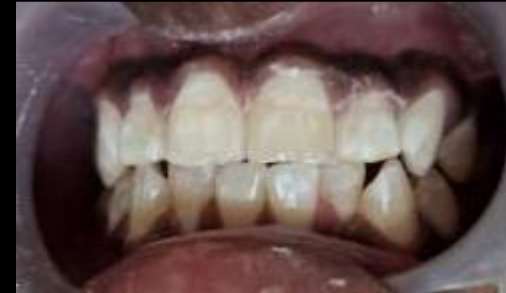

Opaquer of universal shade applied followed by A2 composite restoration



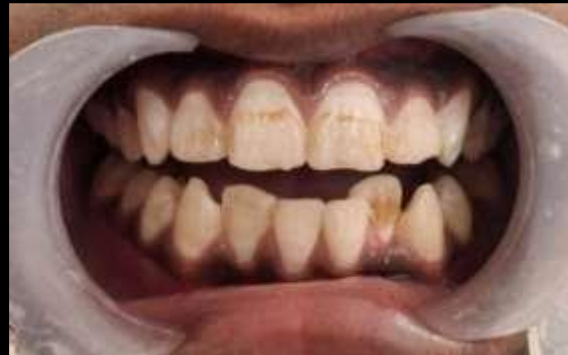

PREOPERATIVE



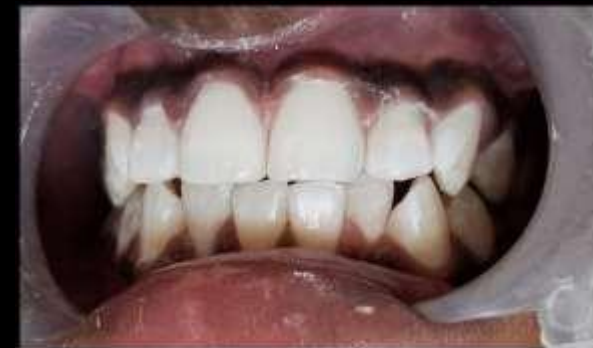

POST-OPERATIVE

Management of Skeletal Class II Malocclusion with Twinblock and Headgear

PATIENT DETAILS

OPD No: 30765/657

Date: 10/12/2025

Name: Fatima

Age: 13 Years/

CHIEF COMPLAINT: Patient complains of forwardly placed upper teeth.

Female

CLINICAL EXAMINATION:

Teeth present: 17161514131211 212223242526
 464544434241 313233343536

DIAGNOSTIC SUMMARY: Angle's Class II malocclusion

TREATMENT UNDERTAKEN

14/12/2025

- The maxillary twinblock component modified as a headgear splint with buccal tube in the molar area for the insertion of inner bow of the headgear was delivered.
- The patient was asked to wear the twinblock appliance full time and the headgear a minimum of 14 hours per day.

MANAGEMENT OF SKELETAL CLASS II MALOCCLUSION WITH TWIN BLOCK AND HEADGEAR

Department of Pedodontics and Preventive Dentistry, AME's Dental College and Hospital, Raichur.

PT NAME: NELSON MANDELA

AGE: 12 YEARS

GENDER: MALE



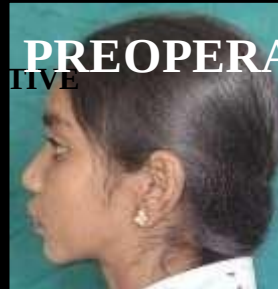

PREOPERATIVE



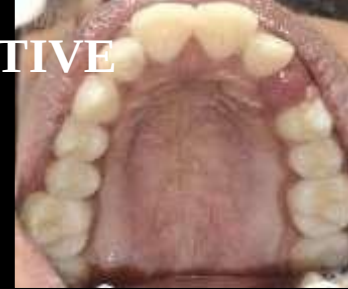

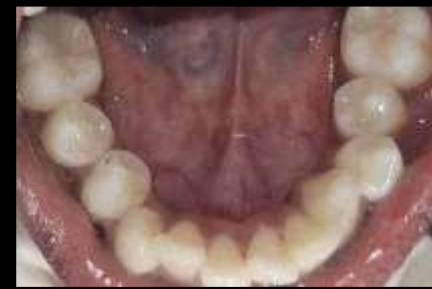

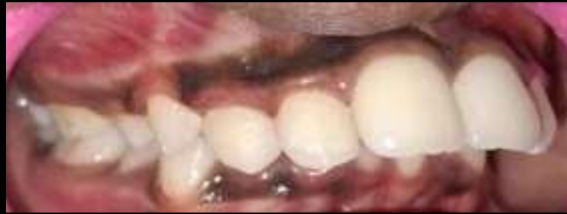

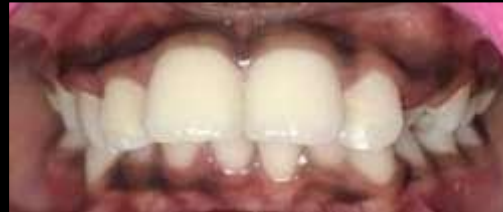

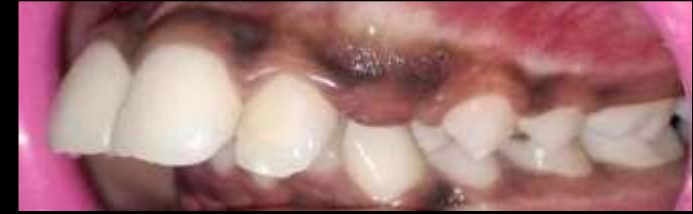

Clinical photographs showing Angle's Class II malocclusion



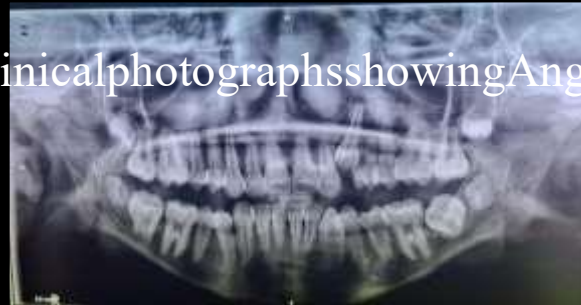

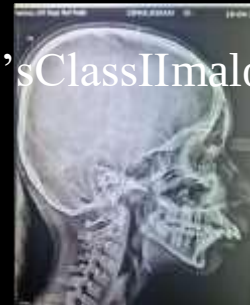

Preoperative panoramic radiograph and lateral cephalogram

AME'S DENTAL COLLEGE

OPERATIVE



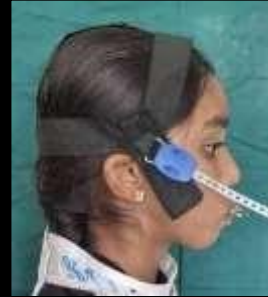

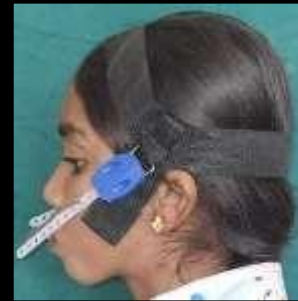

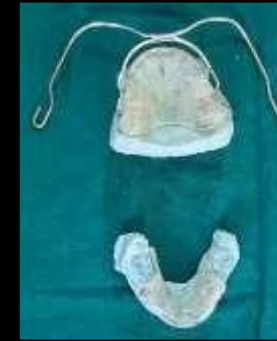

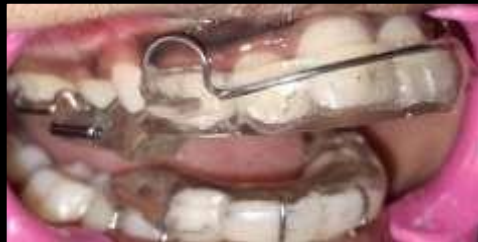

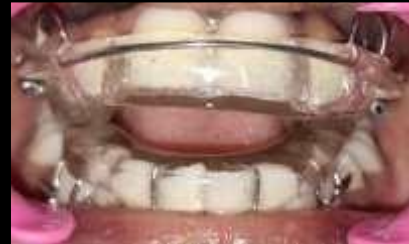

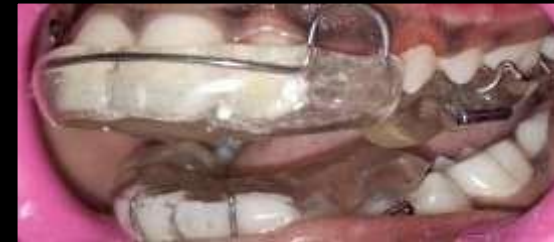

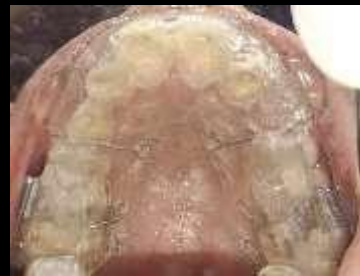

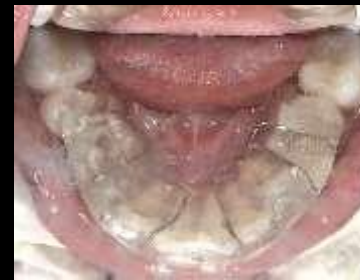

Clinical photograph showing twin block with headgear

Department of Pedodontics and Preventive Dentistry, AME's Dental College and Hospital, Raichur.

AME'S DENTAL COLLEGE

Regaining Apical Integrity: Apexification in Immature Anterior Teeth

PT NAME: ROHITH
AGE: 11 YEARS
GENDER: MALE

CLINICAL PHOTOGRAPHS



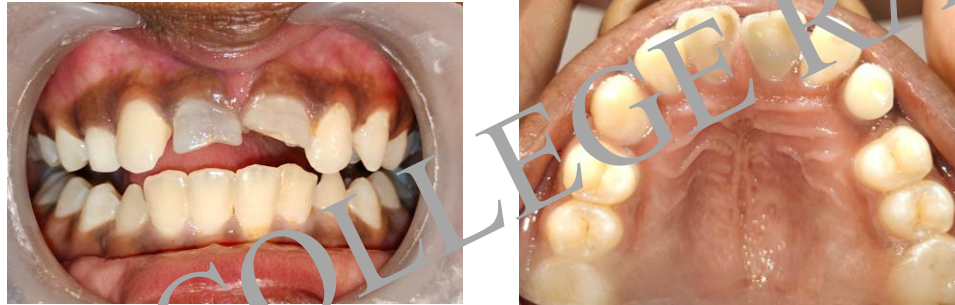

Pre-operative clinical photograph of Ellis Class III fracture in 11 and 21



Pre-operative radiograph



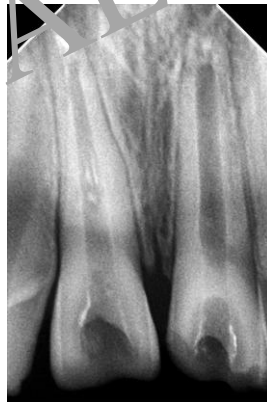

Radiograph of Biomechanical preparation



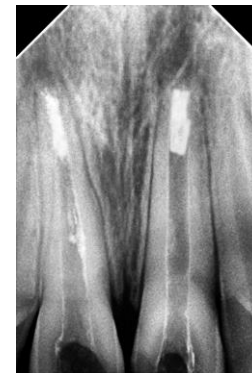

Radiograph of MTA placement



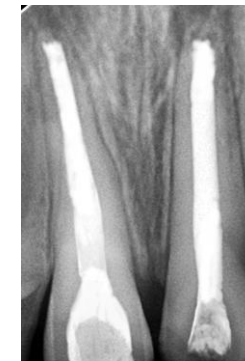

Radiograph of obturation

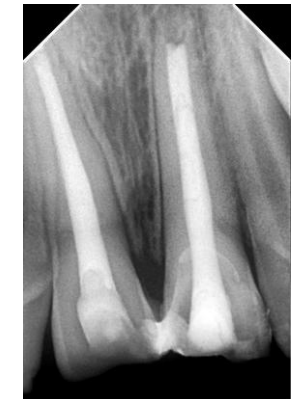

Radiograph after 1 year follow up

Early Orthodontic Intervention: Correcting Palatally Placed Upper Lateral Incisor

PT NAME: SHARATH
AGE: 12.5 YEARS
GENDER: MALE

PRE-OPERATIVE



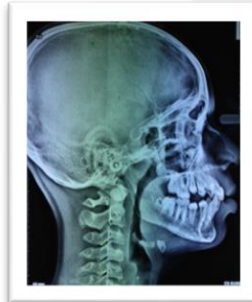

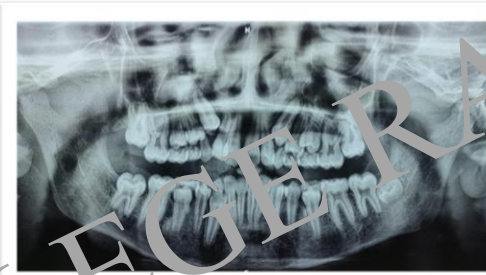

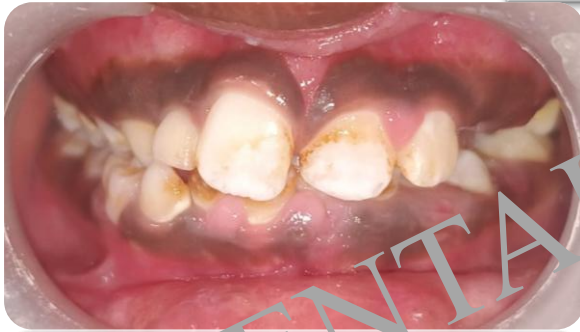

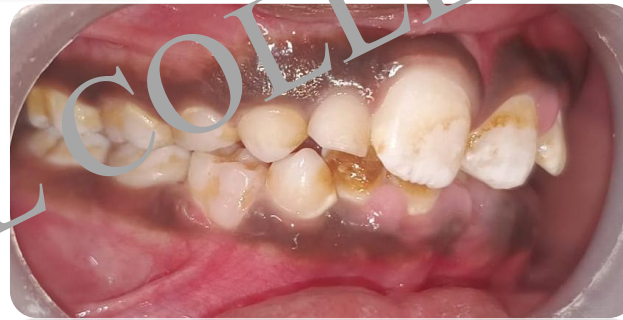

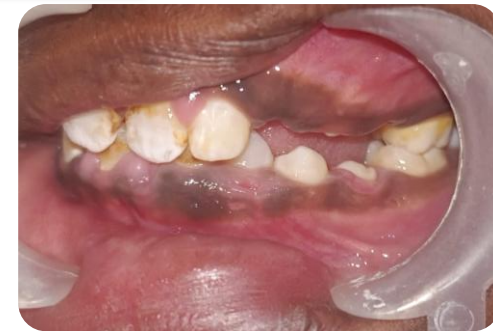

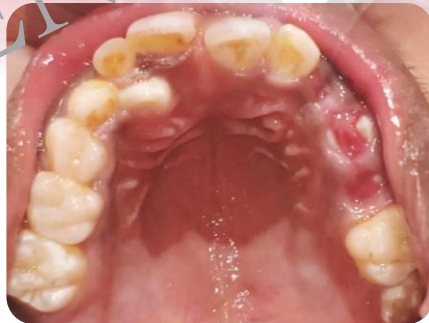

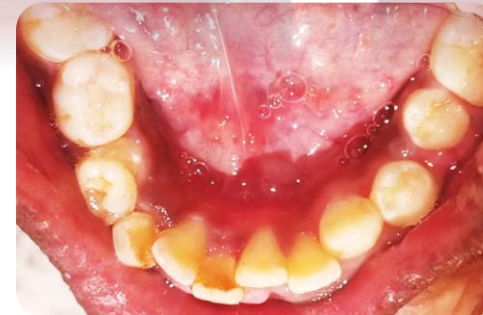

Pre-operative Clinical Photograph And Lateral Cephalograph

OPERATIVE



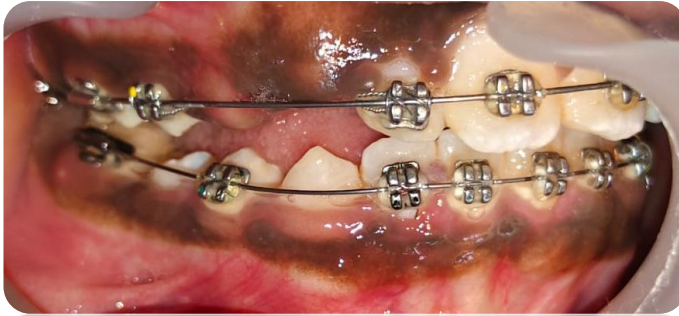

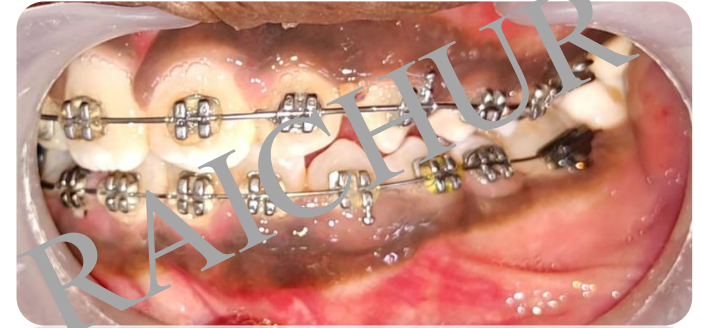

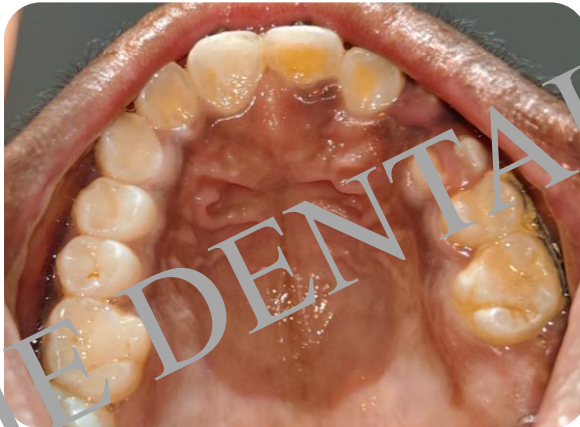

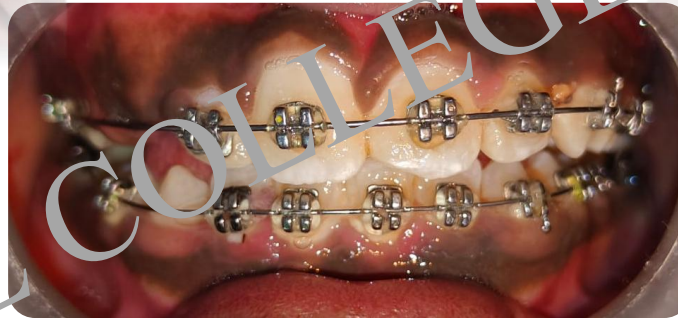

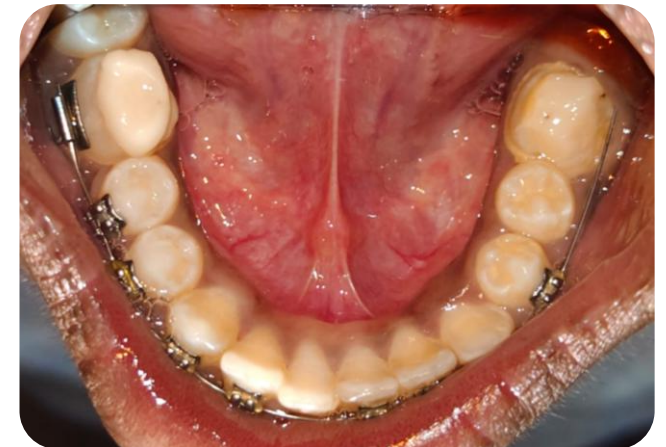

Clinical Photograph Showing Fixed Orthodontic Treatment

POST-OPERATIVE



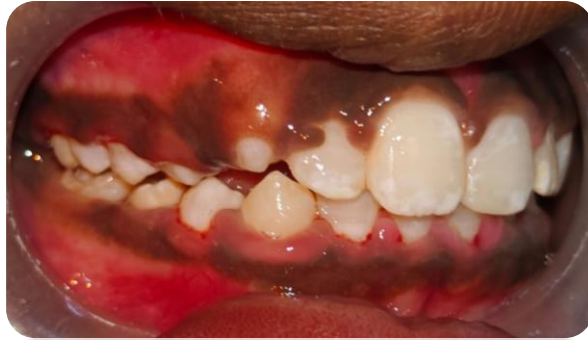

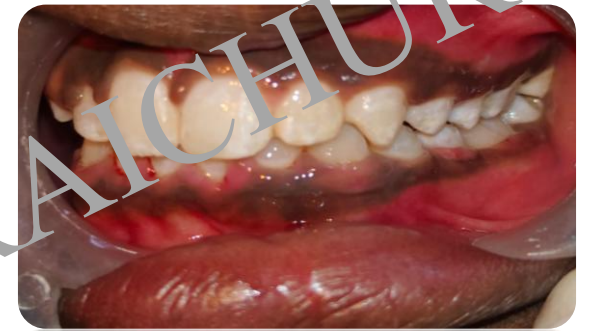

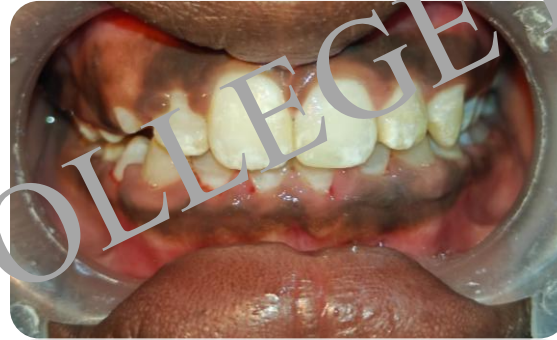

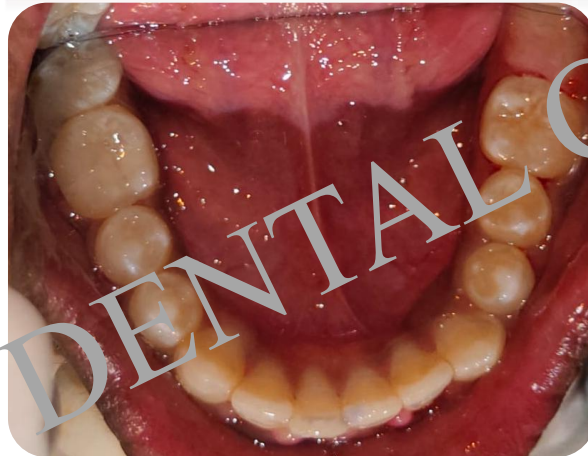

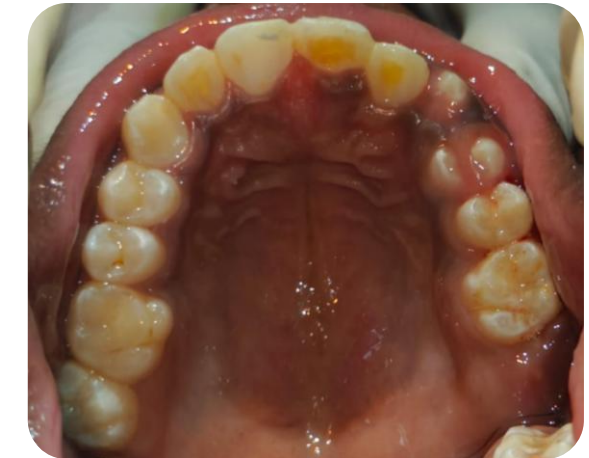

Post operative Intra-oral and Extra-oral Photograph



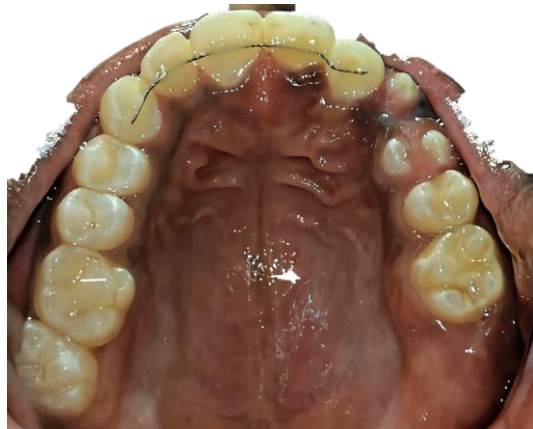

Fixed retainer delivered irt
13,13,11,21,22



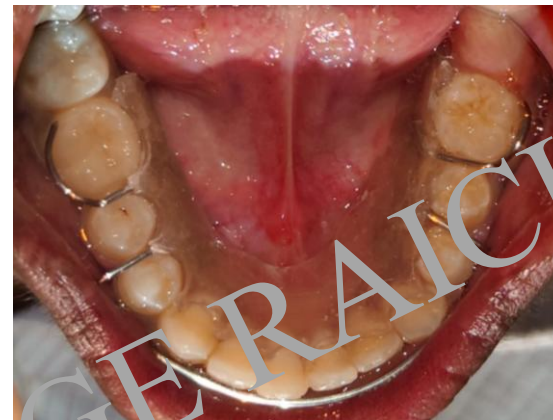

Hawley's retainer delivered irt
mandibular arch



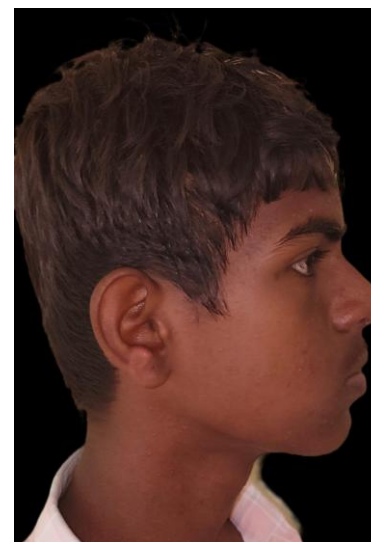

Post-operative extra-oral
photographs

MANAGEMENT OF GROSSLY DECAYED PERMANENT TEETH USING POST AND CORE



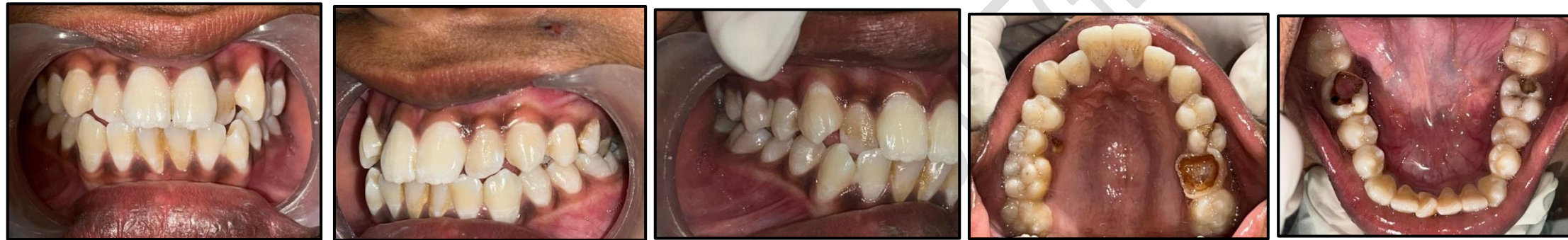

Pre operative photographs



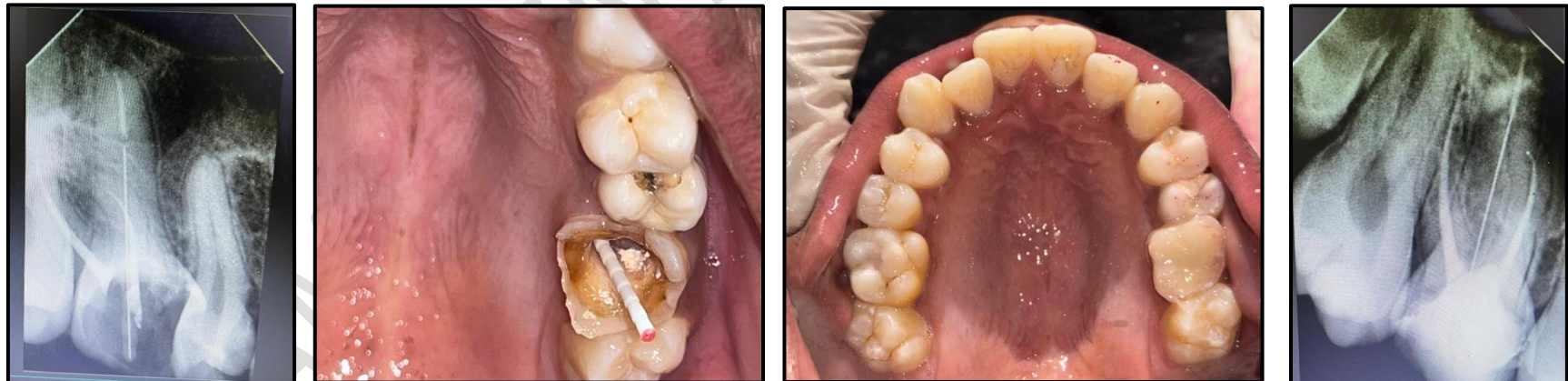

Post try in radiograph and clinical picture wrt 16

Post Endo Restoration wrt 16

MANAGEMENT OF GROSSLY DECAYED PERMANENT TEETH USING POST AND CORE



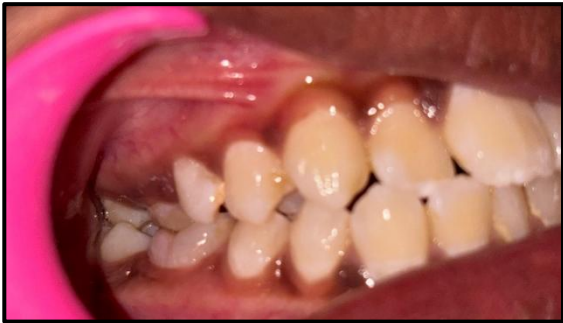

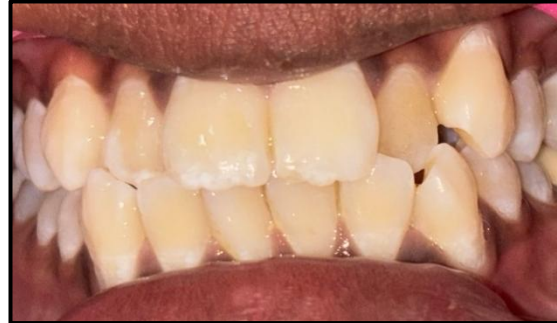

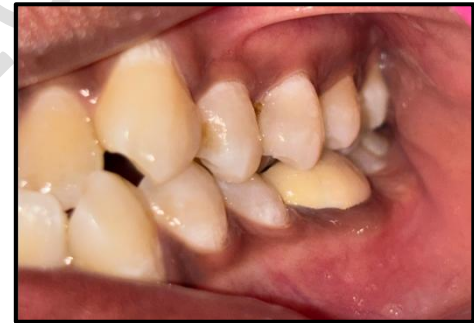

Post Operative



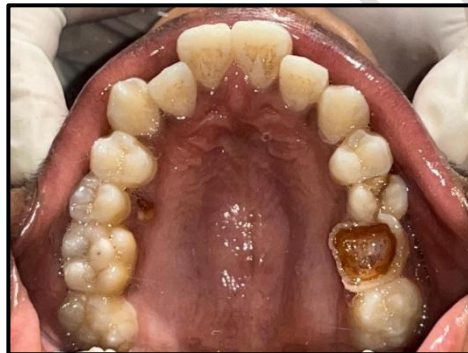

Pre Operative



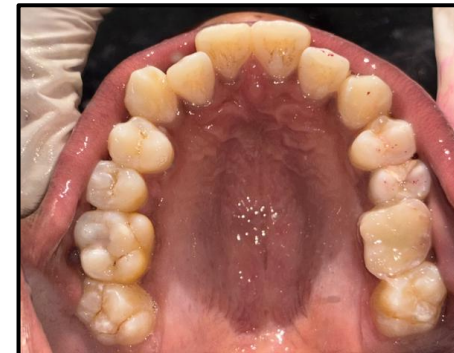

Post Operative