

AESTHETIC MANAGEMENT OF FLUOROSSED TEETH USING McInnes SOLUTION

PT NAME: UDAY

AGE: 12 YEARS

GENDER: MALE



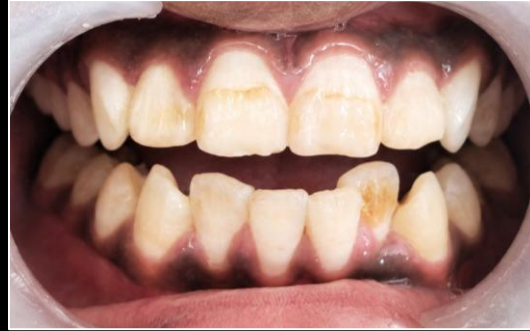

Clinical photograph showing mild fluorosis

PREOPERATIVE



Preparation of McInnes solution using 30% H_2O_2 , 36% HCl and 0.2% Ether



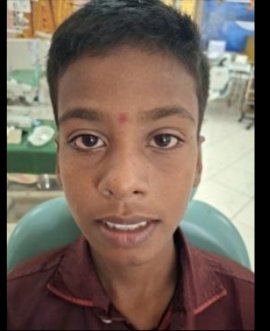

OPERATIVE



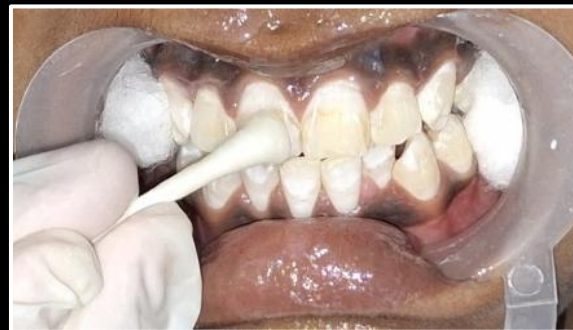

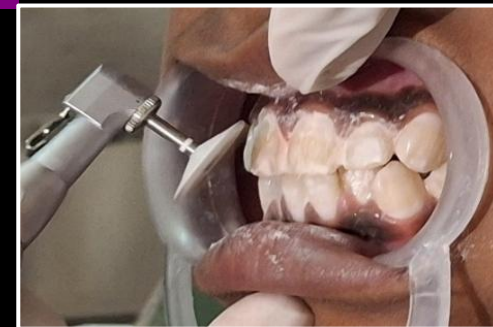

Clinical photographs showing application of McInnes solution followed by polishing with pumice

AESTHETIC MANAGEMENT OF FLUOROSED TEETH USING MCIInes SOLUTION

PT NAME: UDAY

AGE: 12 YEARS

GENDER: MALE



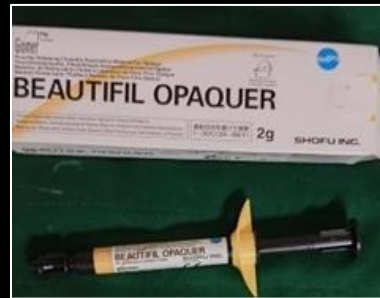

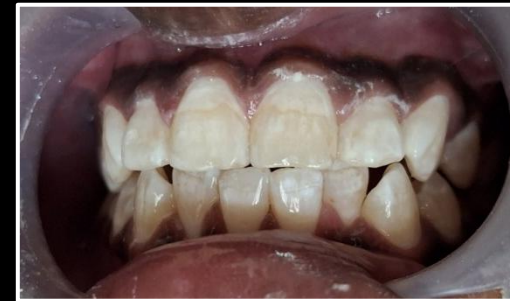

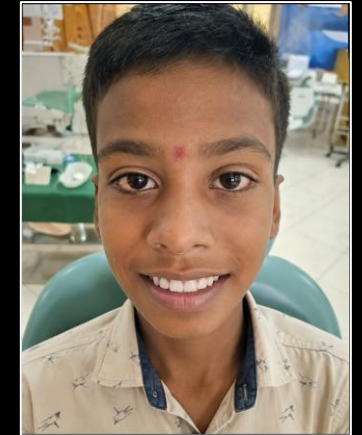

Opaquer of universal shade applied followed by A2 composite restoration



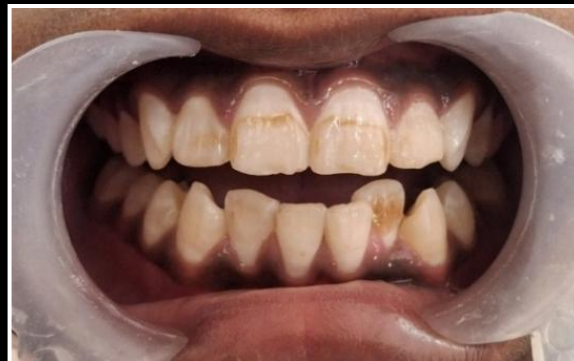

PREOPERATIVE



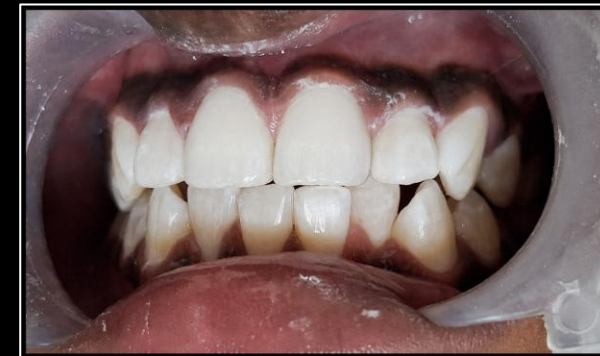

POST-OPERATIVE

MANAGEMENT OF SKELETAL CLASS II MALOCCLUSION WITH TWIN BLOCK AND HEADGEAR

PT NAME: FATHIMA

AGE: 13 YEARS

GENDER: FEMALE

PREOPERATIVE

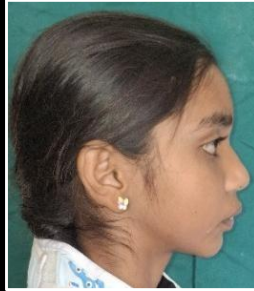

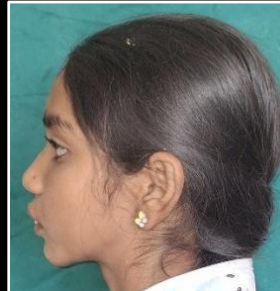

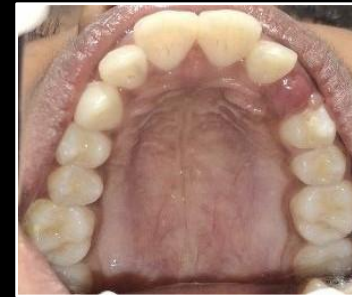

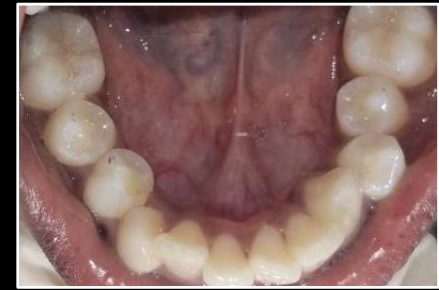

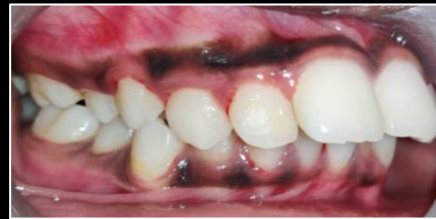

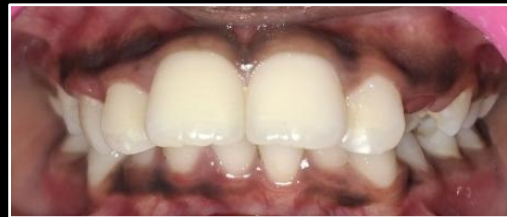

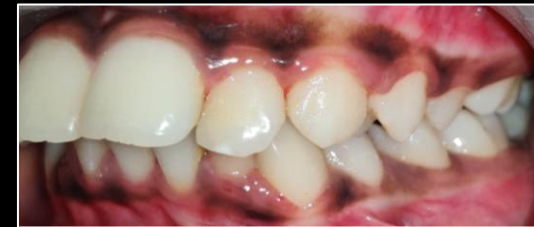

Clinical photographs showing Angle's Class II malocclusion



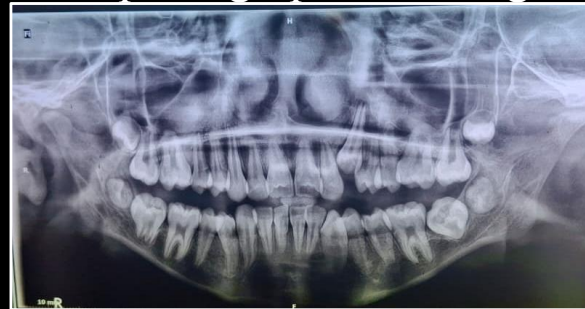

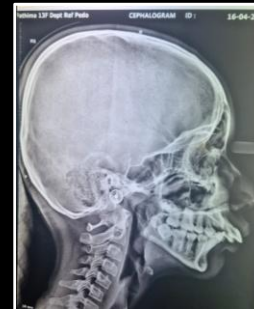

Preoperative panoramic radiograph and lateral cephalogram

OPERATIVE

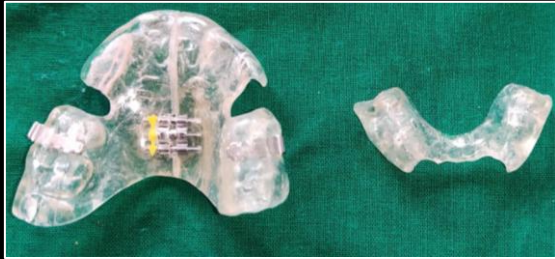

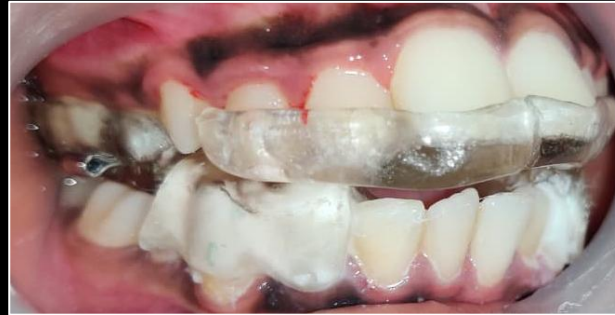

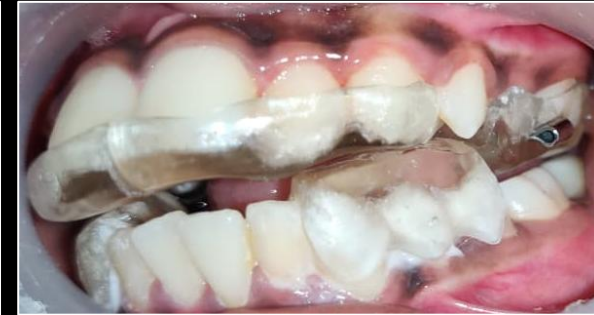

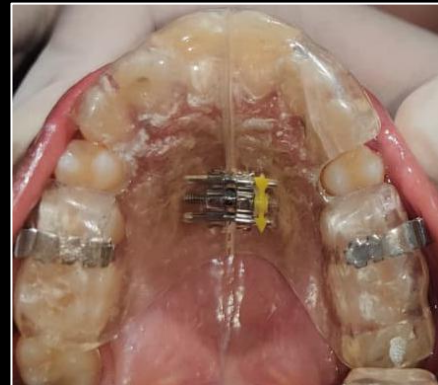

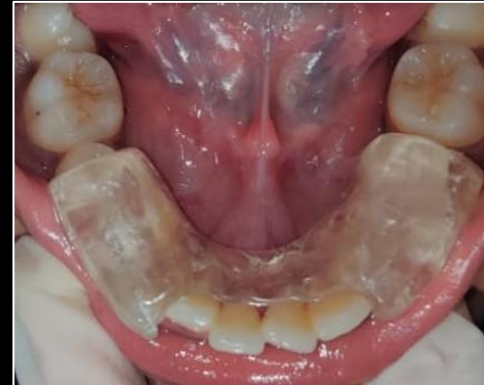

Clinical photograph showing twin block along with head gear tubules

Regaining Apical Integrity: Apexification in Immature Anterior Teeth

Pt Name: MARUTHI
Age: 10 years
Gender: Male

PRE - OPERATIVE



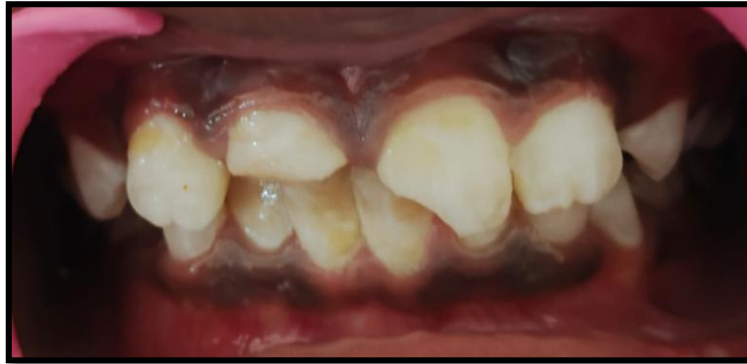

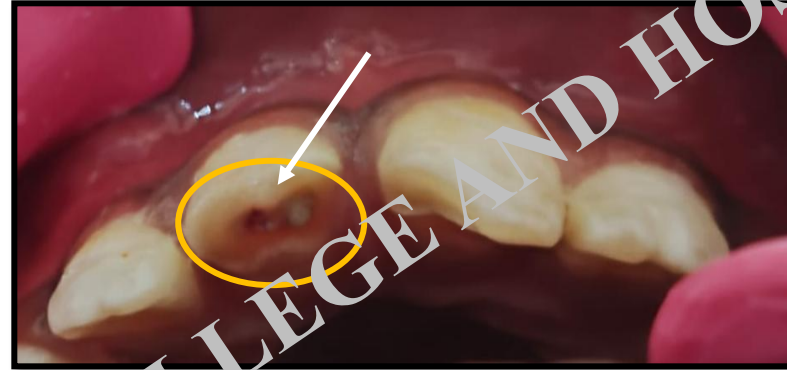

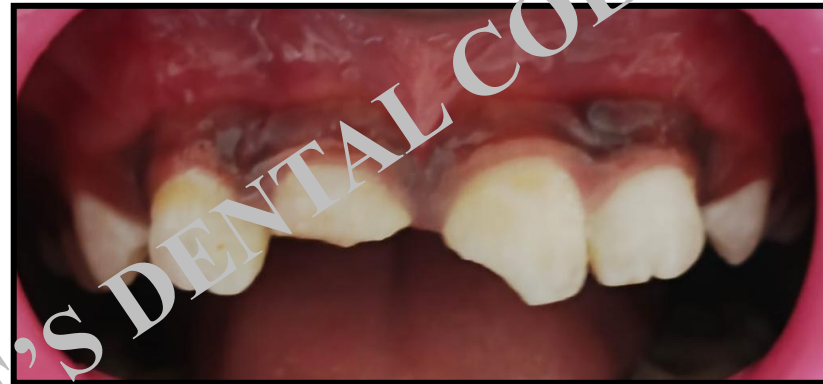

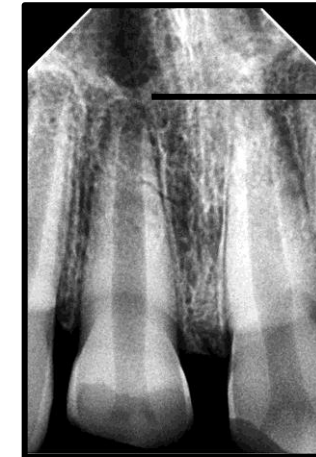

Pre-operative
RVG showing
Open apex irt
11

Clinical photograph with ellis class III irt 11

RADIOVISIOGRAPHS



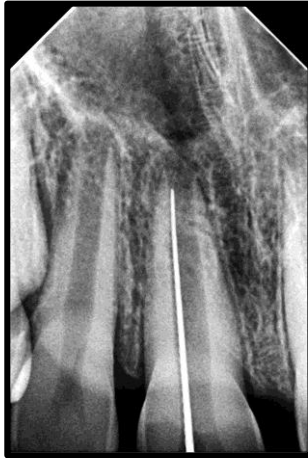

**RVG
showing
working
length**



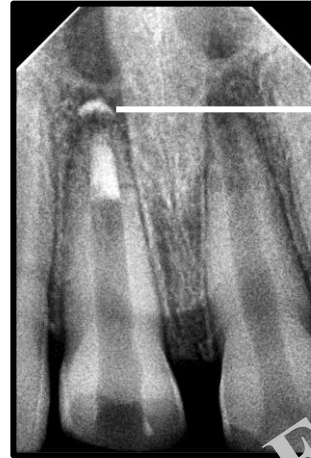

**RVG
showing
MTA Putty**



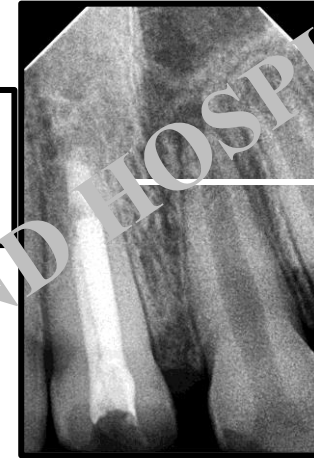

**RVG showing
Obturation**



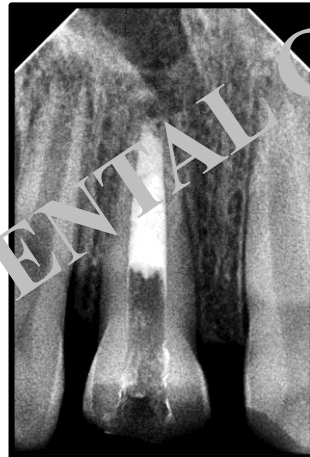

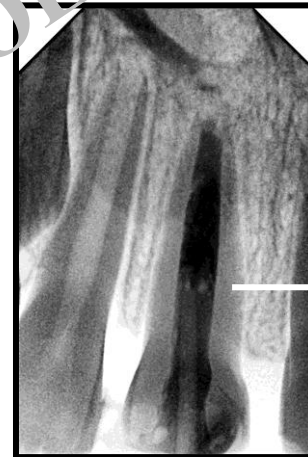

**Post-operative
RVG showing
Obturation with
post placement**

OPERATIVE



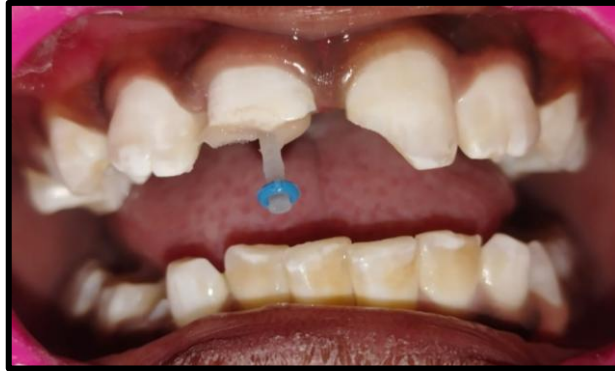

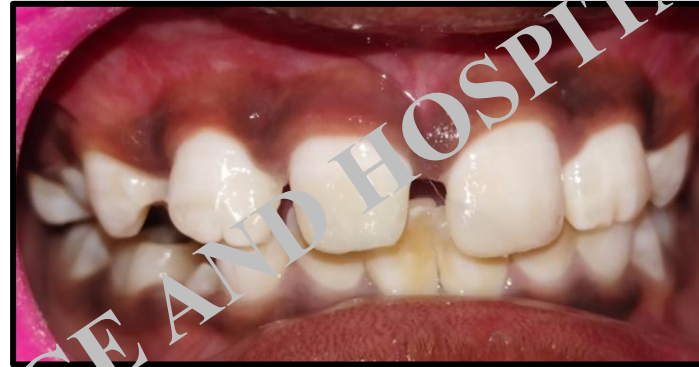

Clinical photograph with Fibre-Post and crown build-up with composite irt 11



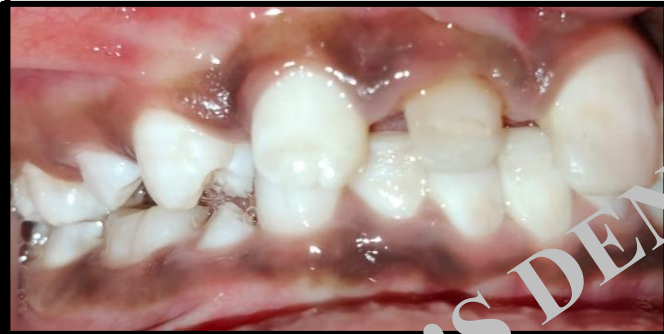

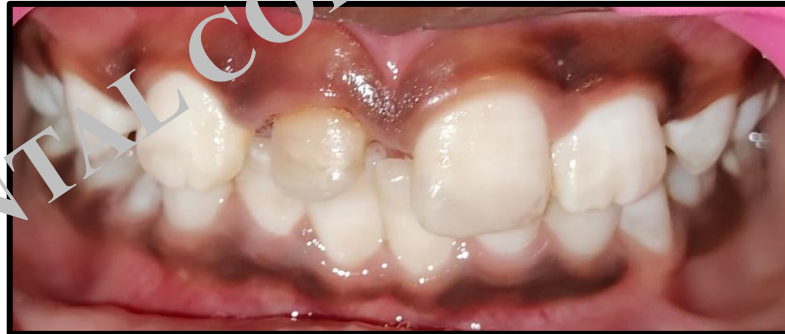

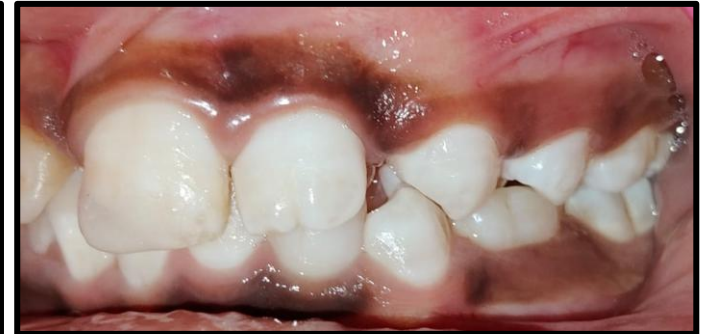

Clinical photograph with crown preparation irt 11

POST- OPERATIVE



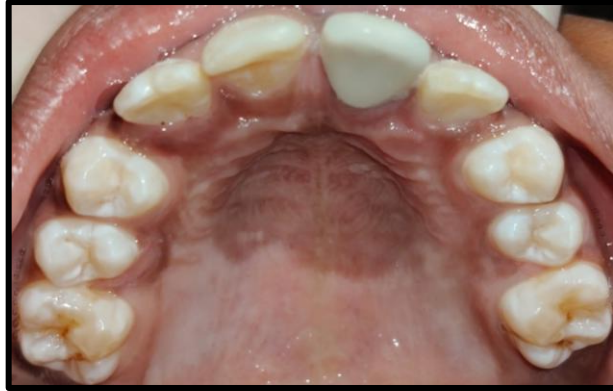

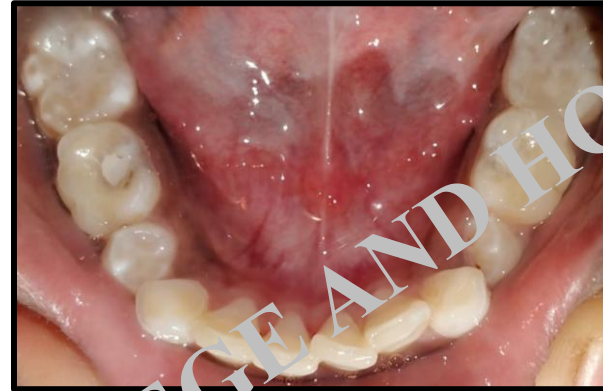

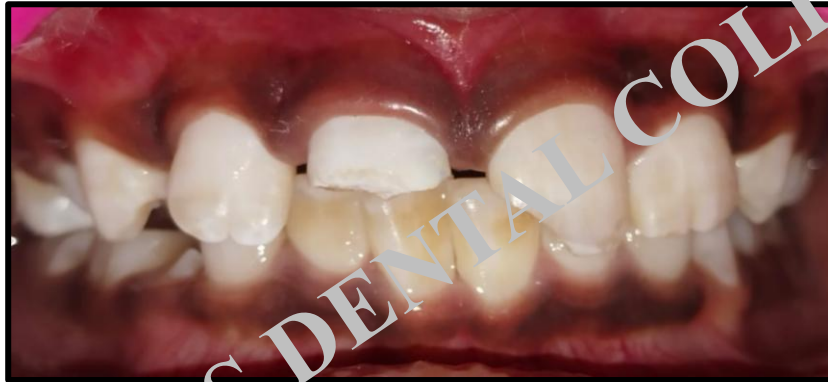

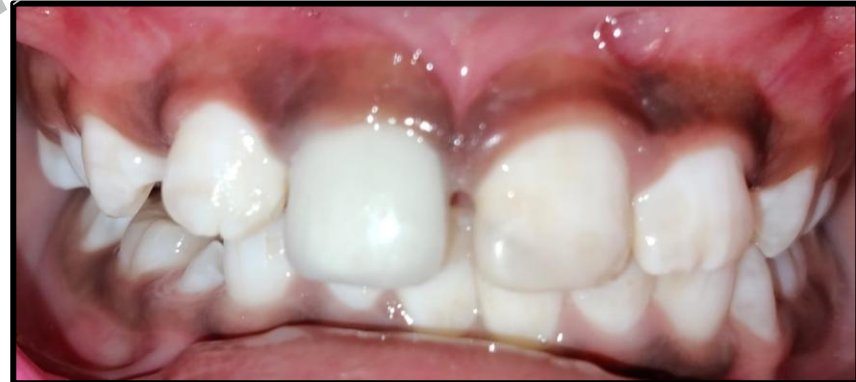

Clinical Pre- operative and Post- operative photograph with Porcelain fused metal crown irt 11

A Multidisciplinary Approach to Management of Periapical lesion in Permanent molar

Pt Name: SUBRAMANYAM
Age: 10 years
Gender: male

PRE - OPERATIVE



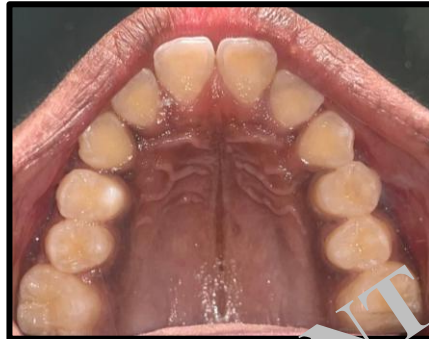

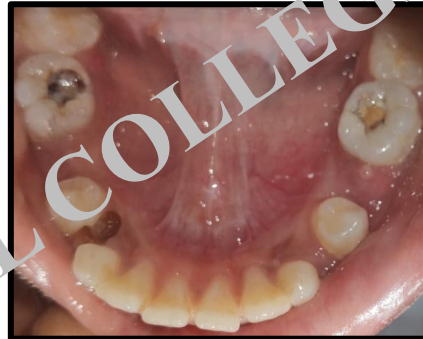

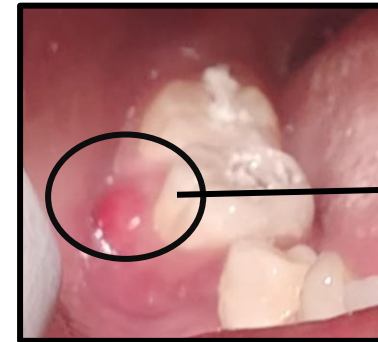

Sinus opening at
interdental area irt
46 & 47

OPERATIVE



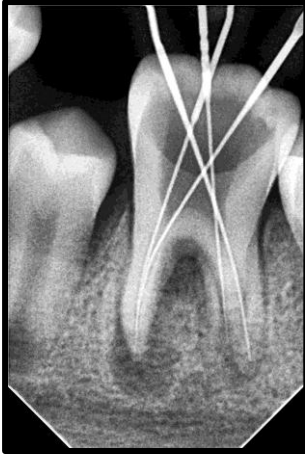

**RVG
showing
working
length**



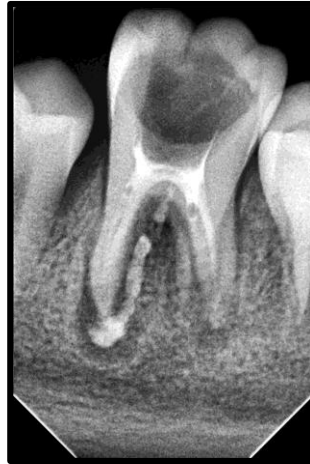

**RVG showing
intracanal
medicament
(Calcium
hydroxide) irt 46**



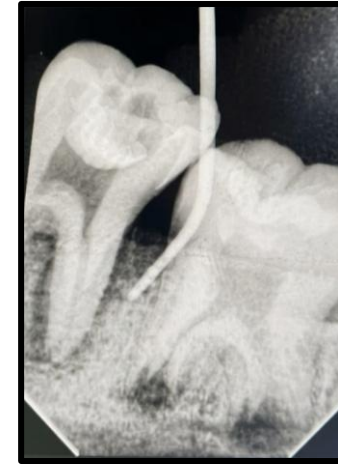

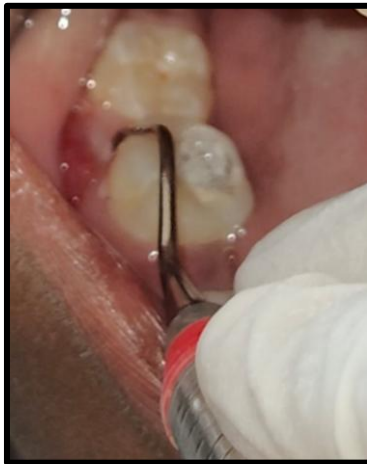

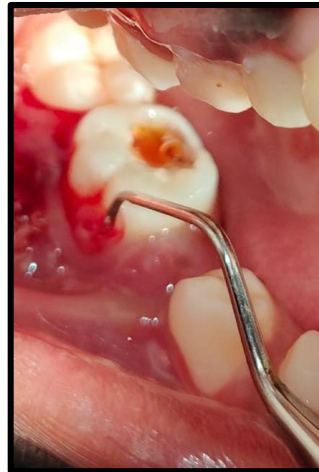

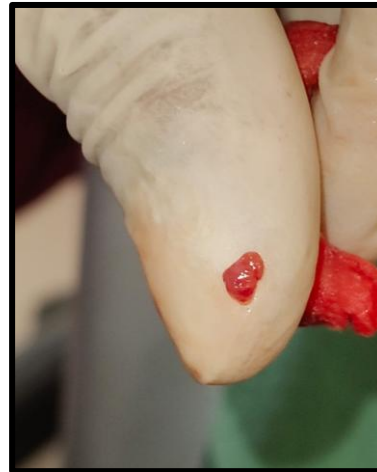

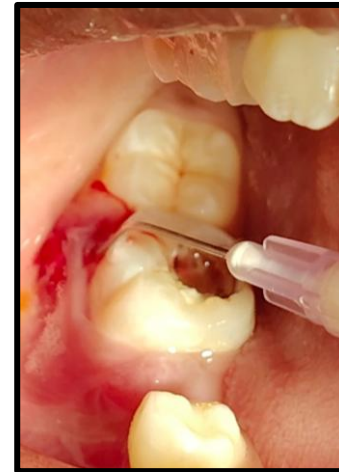

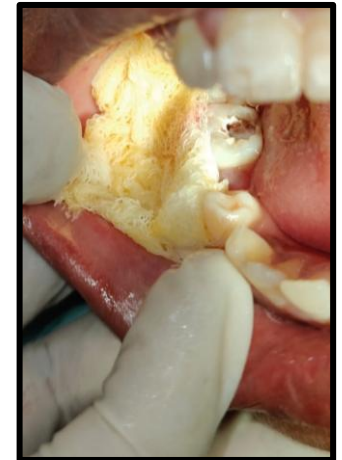

Sub-gingival curettage ,removal of granulation tissue, local drug delivery of metrogyl gel with syringe and betadine pack placed irt 46.

POST - OPERATIVE



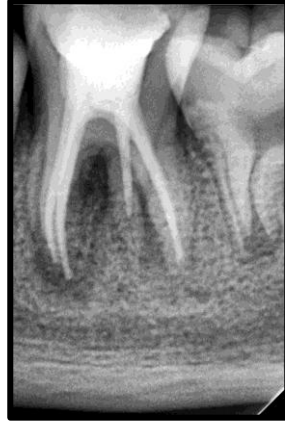

Post-operative
RVG showing
Obturation irt
46



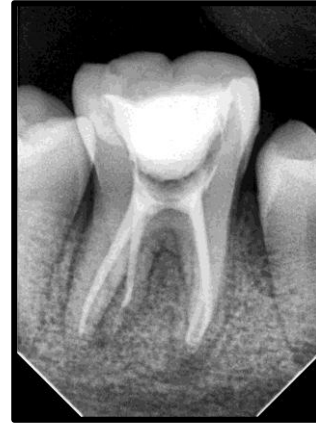

Post-operative
RVG showing
Obturation irt
36



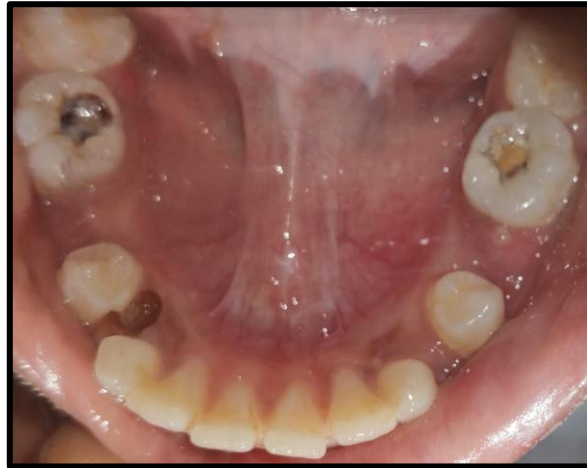

Pre-operative



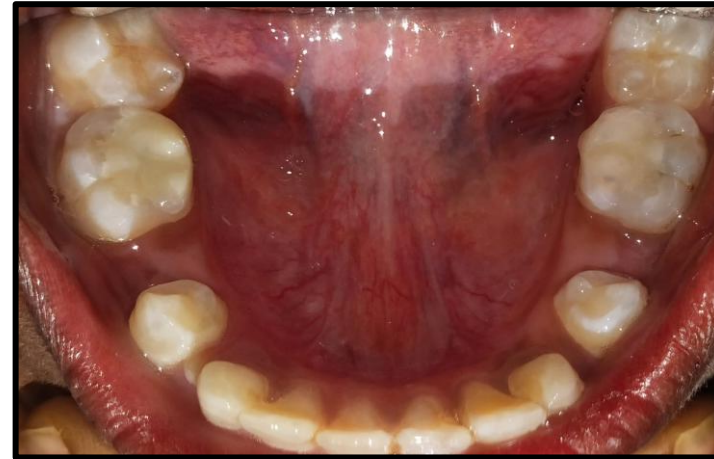

Post-operative

Oral Rehabilitation of a Child with Down Syndrome under Nitrous Oxide Sedation

OPD NO: 21231 / 162
PT NAME: POOJA
AGE: 9 YEARS
GENDER: FEMALE
DATE: 10/10/2025



Clinical Photograph Showing
Flattened Forehead



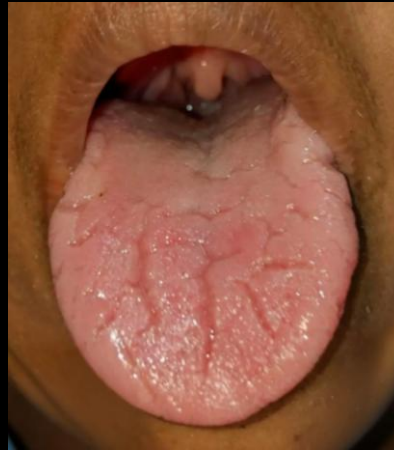

Clinical Photograph Showing
Macroglossia
And Fissured Tongue



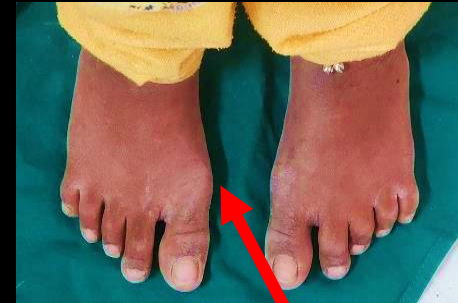

Clinical Photograph Showing Bunion



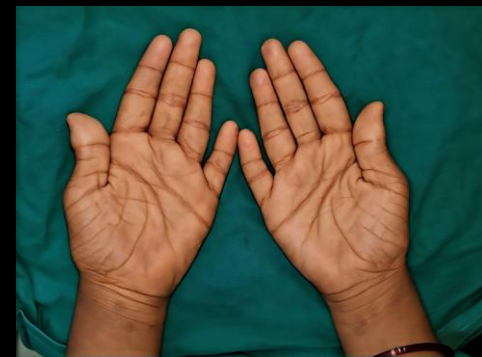

Clinical Photograph Showing Simian crease



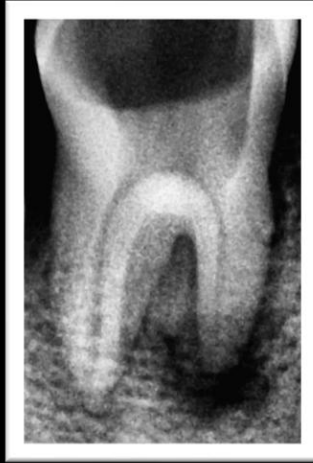

Pre-Operative Radiograph irt 36



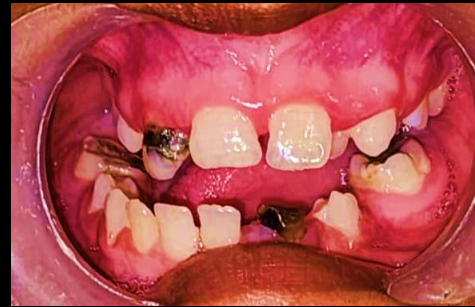

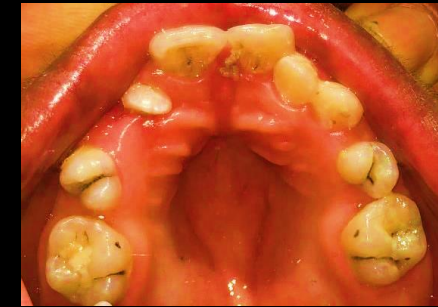

Clinical Photograph Showing High Arched Palate and Oligodontia



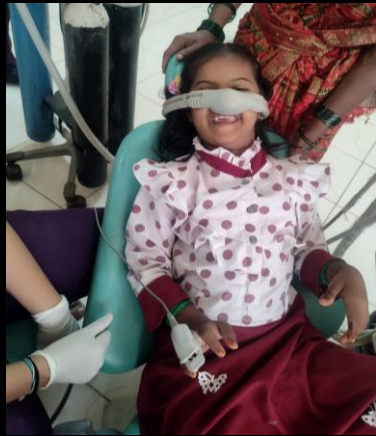

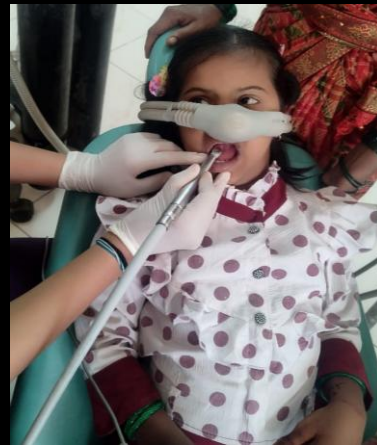

Clinical photograph showing patient on Nitrous oxide oxygen sedation



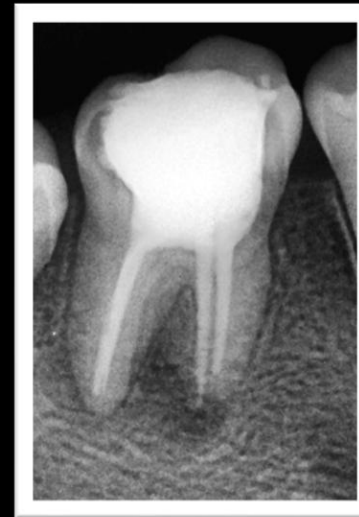

Post-Operative Radiograph irt 36



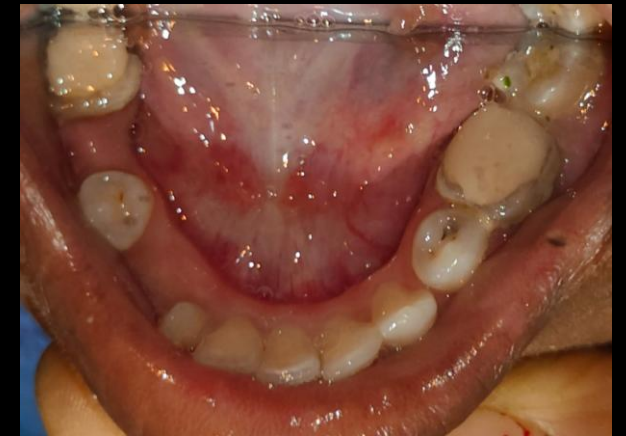

Post-Operative clinical photograph irt 36

Correction of Skeletal Class II Malocclusion with a Quad-Block Functional Appliance: An Early Orthodontic Intervention

OPD NO: 6234/ 142
NAME: MANOJ
AGE: 9 YEARS
GENDER: MALE
DATE: 3/04/2025



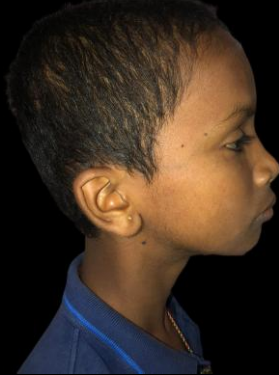

Positive VTO



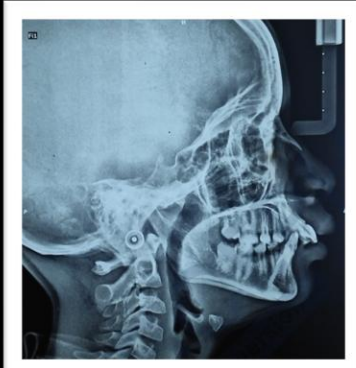

Lateral cephalograph

PRE - OPERATIVE



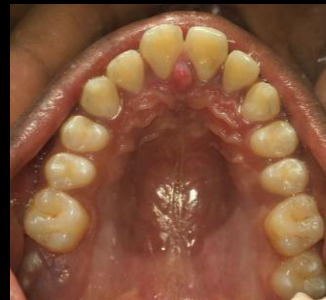

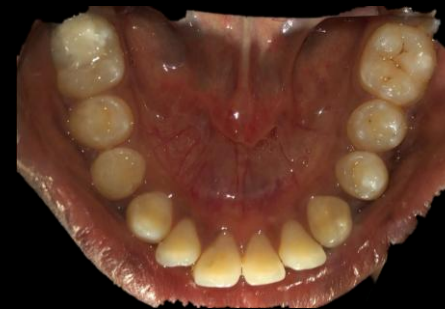

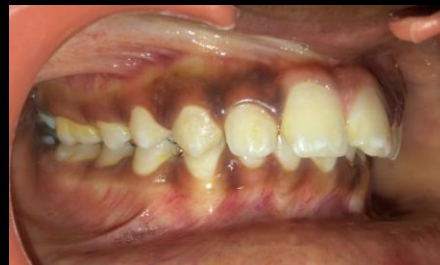

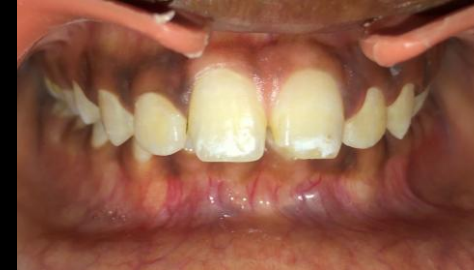

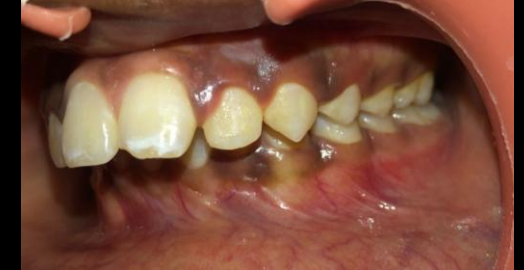

Pre-operative Clinical Photographs



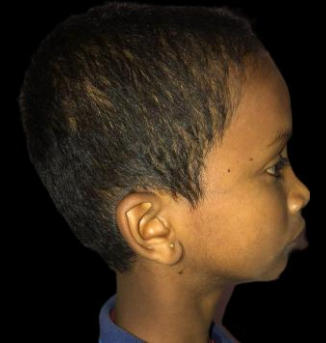

OPERATIVE



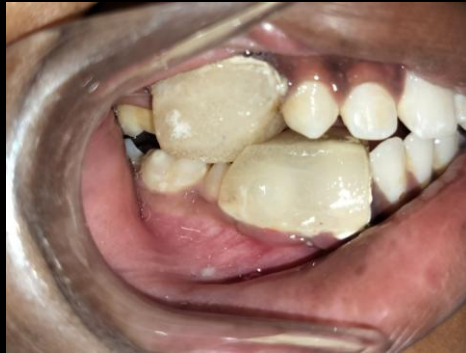

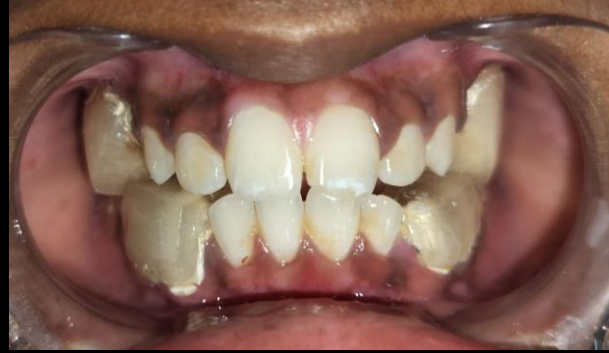

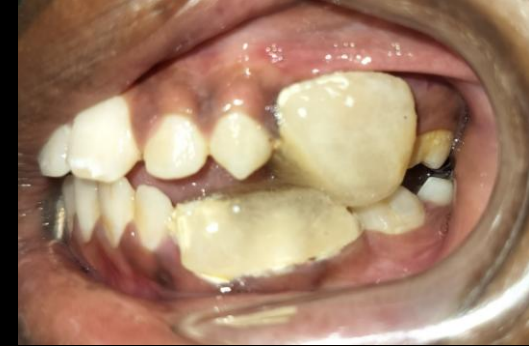

Clinical Photographs Showing Fixed quad-block Appliance



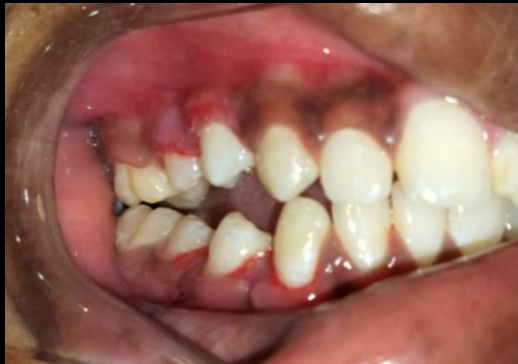

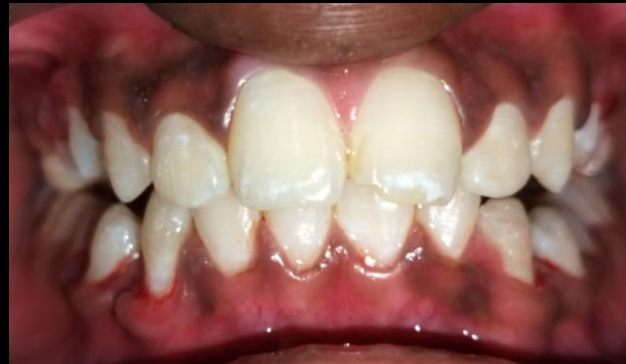

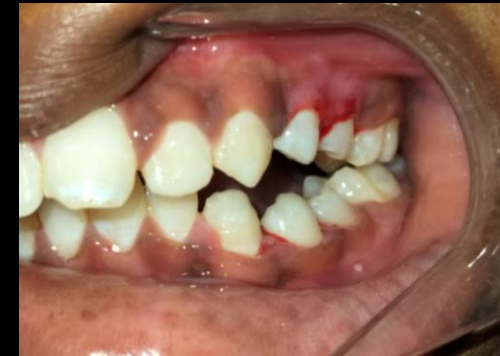

Clinical Photographs showing bilateral Class I molar relationship After 5 Months



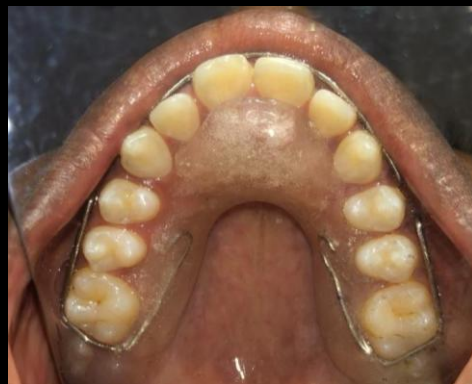

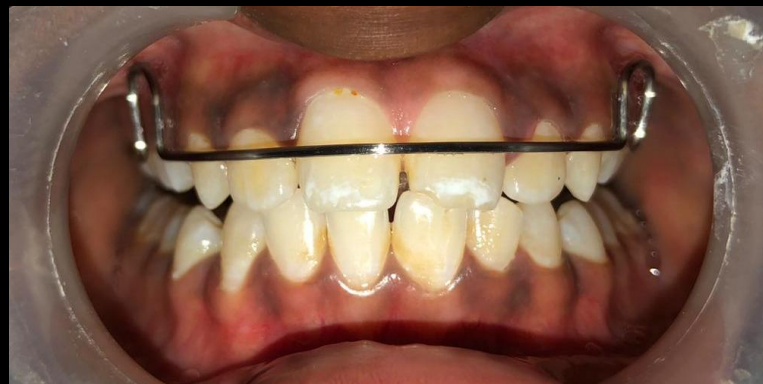

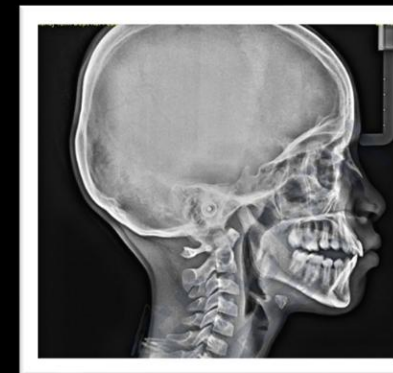

Clinical Photographs showing supportive phase for 3 months

Post treatment
Lateral cephalograph



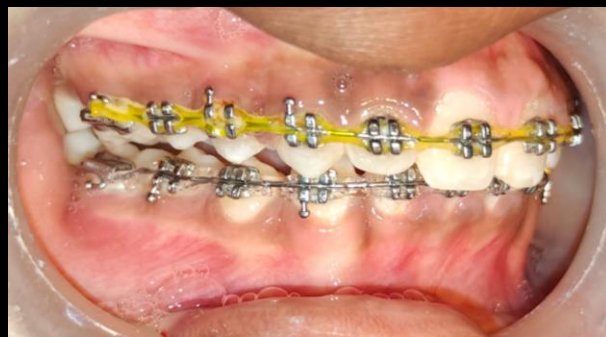

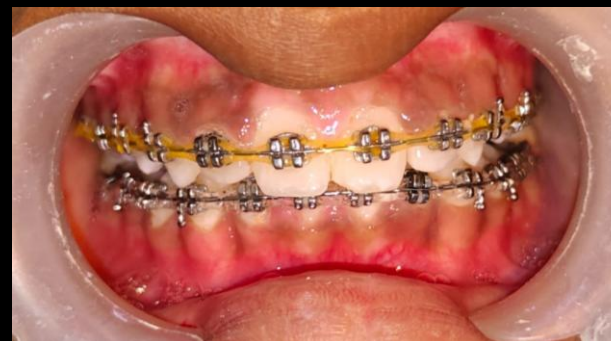

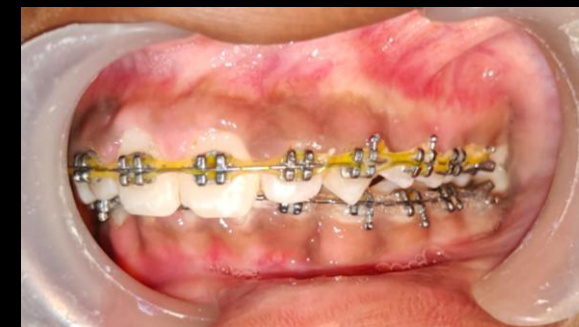

Clinical Photographs showing fixed orthodontic treatment