

**DEPARTMENT OF  
ORTHODONTICS AND  
DENTOFACIAL ORTHOPÆDICS**

**SPECIAL CASES**

## **PATIENT 1**

**PATIENT NAME : VASUDHA**

**AGE / SEX : 19 / Female**

**OP NUMBER: 19859**

**MALOCCLUSION : Skeletal class III malocclusion**

**MECHANICS : Retraction with Active Tie Backs**



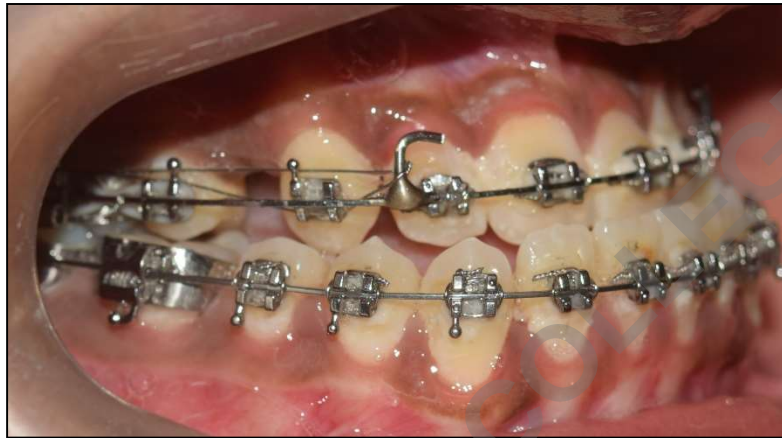

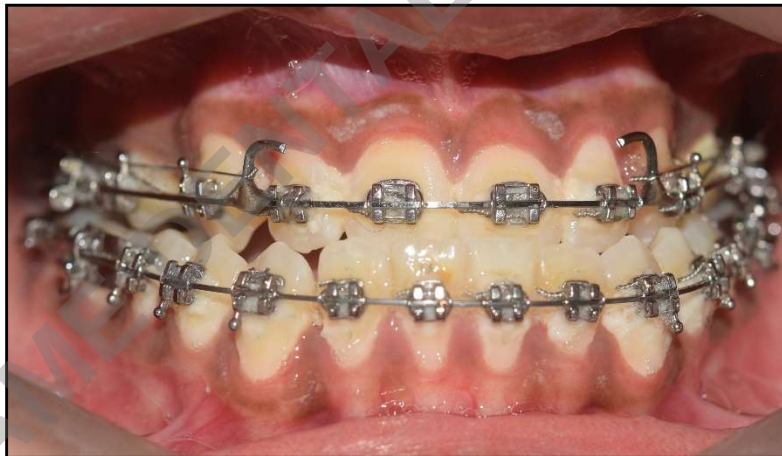

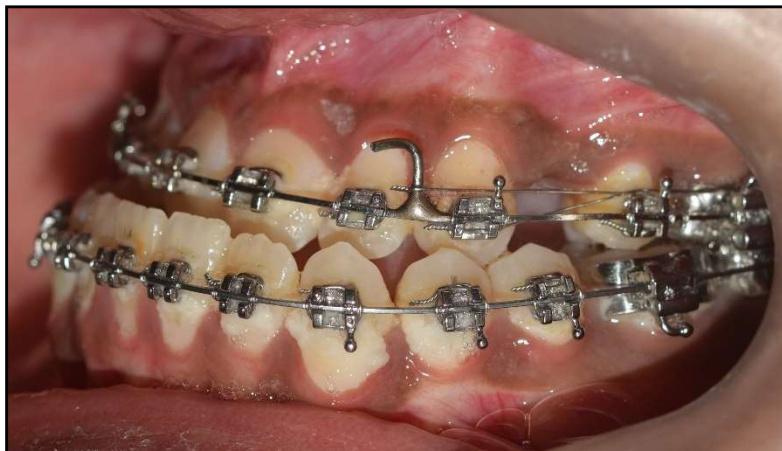

**DEPARTMENT OF  
ORTHODONTICS AND  
DENTOFACIAL ORTHOPÆDICS**

**SPECIAL CASES**

## **PATIENT 2**

**PATIENT NAME : Anas Khan**

**AGE / SEX : 20 / Male**

**OP NUMBER: 19859**

**MALOCCLUSION : Skeletal class I malocclusion with transposition of canine and lateral incisor**

**MECHANICS : Modified Hyrax Appliance**

