



Department of oral and maxillofacial surgery

Special cases August 2026

Patient details

OPD No : 25820/726

Name : Shamshad

date : 04/08/2026

age/sex : 35/F

MANAGEMENT OF CYST

Pre-operative patient :





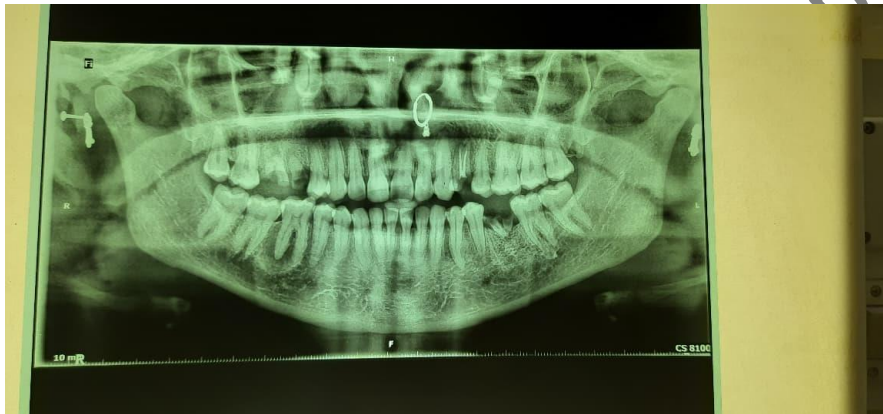

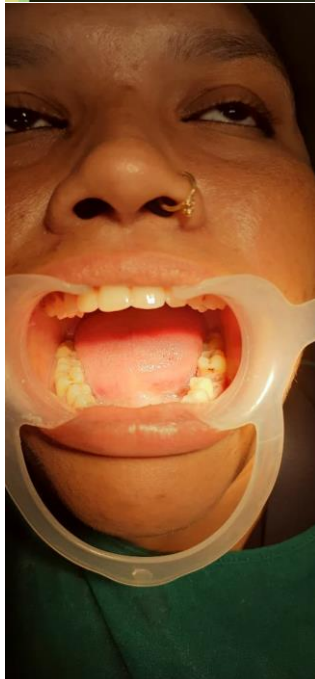

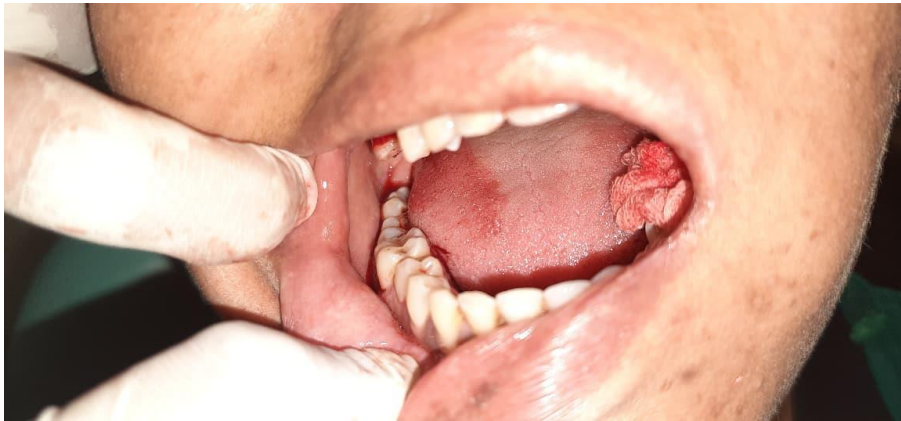

Treatment :

Removal of cyst and enucleation done

Post- operative patient :

