



Department of oral and maxillofacial surgery

Special cases September 2026

Patient details

OPD No : 28410

Name : Renuka

date : 14/08/2026

age/sex : 28/F

Management of OKC

Pre-operative patient :



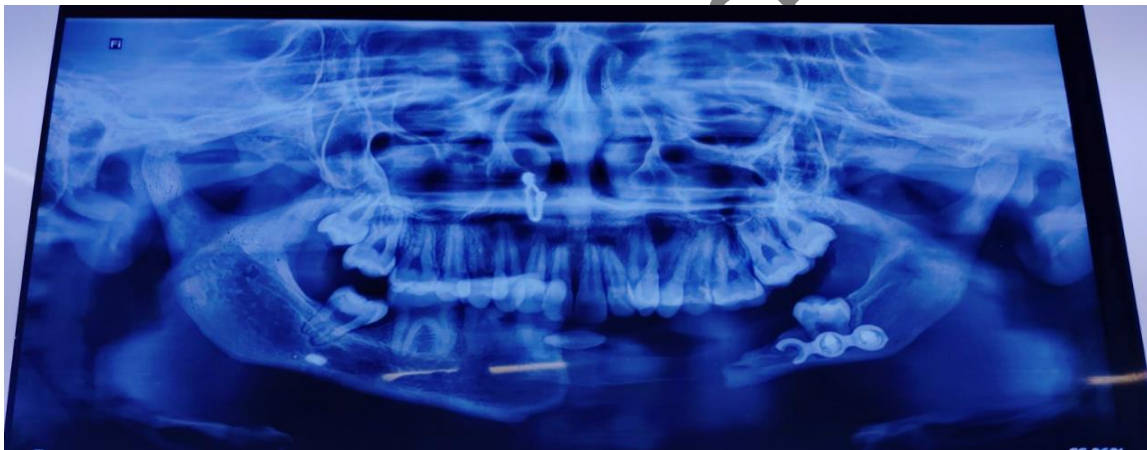

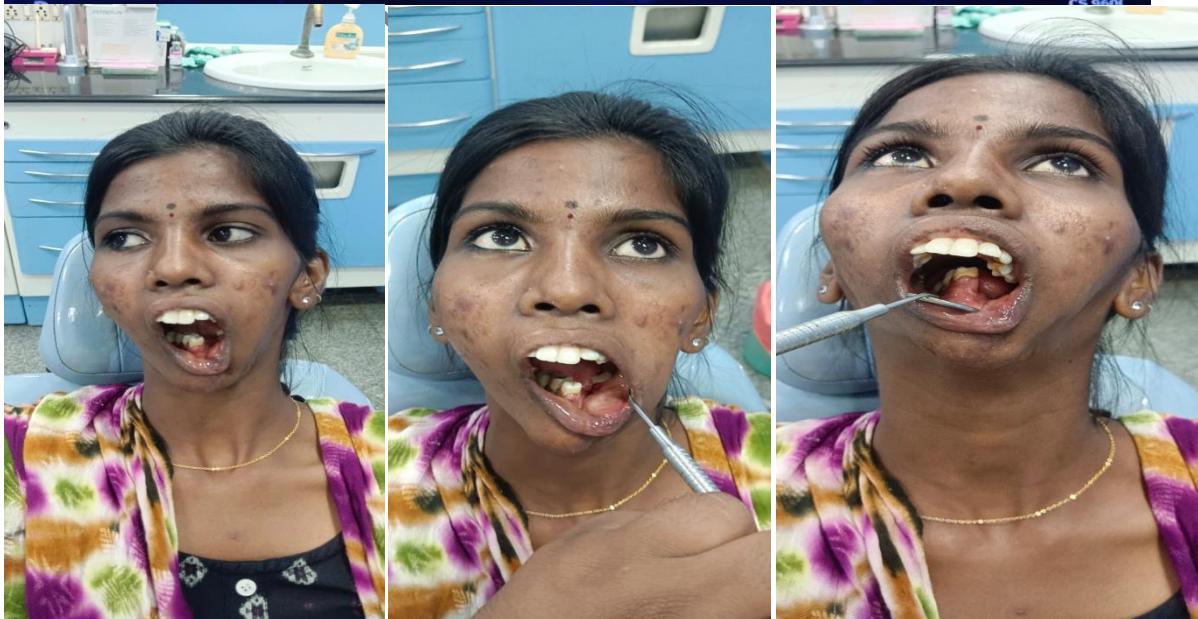

Treatment :

Mandibulectomy and reconstruction done

Post- operative patient :

