

DEPARTMENT OF ORAL PATHOLOGY AND MICROBIOLOGY

CASE OF MONTH JUNE 2026

NASOPALATINE CYST



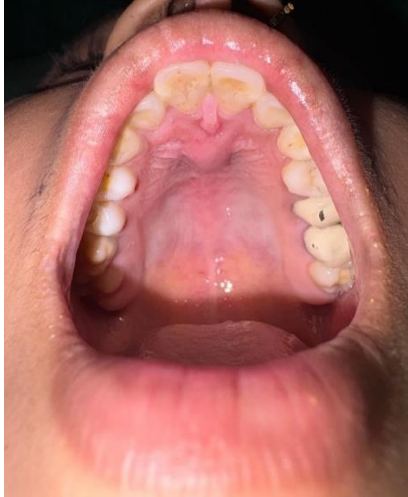

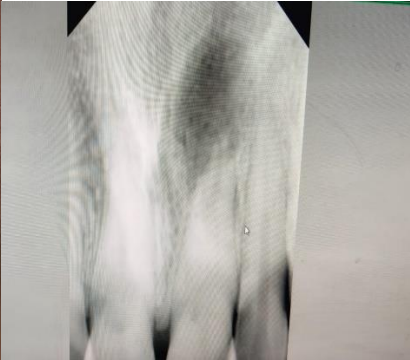

CLINICAL PHOTO

INVESTIGATION IOPA





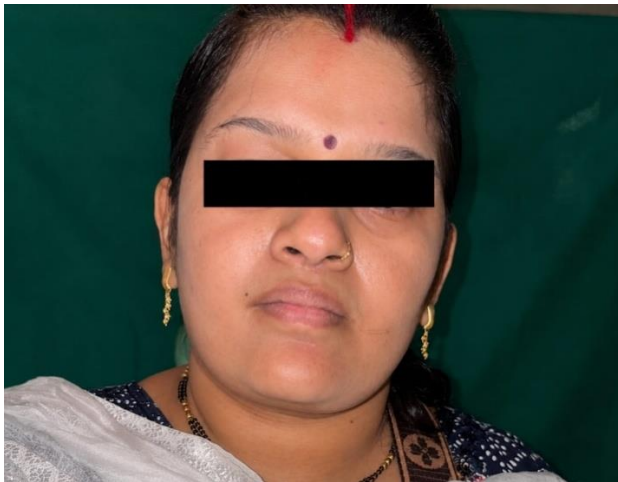

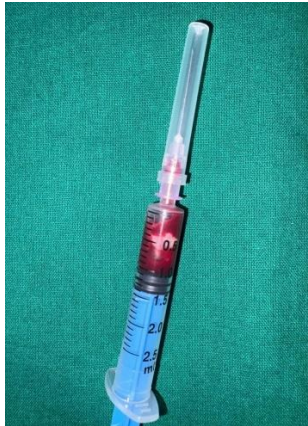

AME'S DENTAL COLLEGE & HOSPITAL, RAICHUR.
(Recognized by Dental Council of India, New Delhi)
(Affiliated to Rajiv Gandhi University of Health Sciences, Bangalore)
RAICHUR - 584 101. Ph: 08532-240718, Fax: 08532-240719
Website: www.amedc.org.in

DEPARTMENT OF ORAL AND MAXILLOFACIAL PATHOLOGY
BIOPSY REPORT

NAME: Rupali Dixit DATE: 6/6/26 (Revised)
AGE / SEX: 33 / F O.P.D. No: 33688

Biopsy No.: 195/26

Referred by: Dr. Siddanagouda

MACROSCOPIC FINDINGS: 1ml of
Received blood mixed fluid
Sent for staining

MICROSCOPIC FINDINGS: The stained smear shows
numerous neutrophils, macrophages & scattered
lymphocytes with necrotic background
It also shows few squamous epithelial cells
and debris are present. No
evidence of cytological atypia are

IMPRESSION:
Identified
No relating to clinical features
The above cytological features are
Suggestive of "Infected cyst."

Signature of Staff Incharge 9/6/26

DR. PRAHATAD HUNSGI
Diplomate in Oral Pathology
Department of Oral Pathology
AME's Dental College
Raichur-584103

ASPIRATE

CYTOLOGY REPORT