DEPARTMENT OF ORAL PATHOLOGY AND MICROBIOLOGY

CASE OF MONTH AUGUST 2026

ORAL SUBMUCOUS FIBROSIS



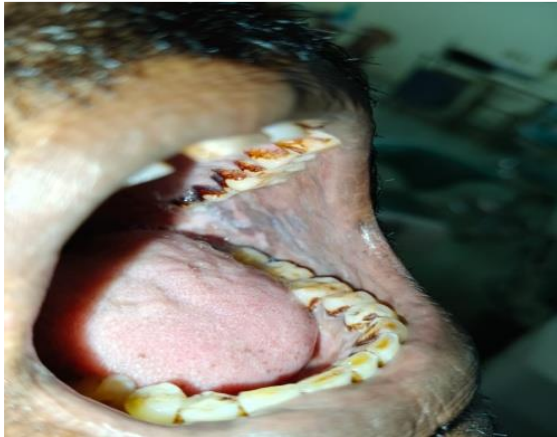

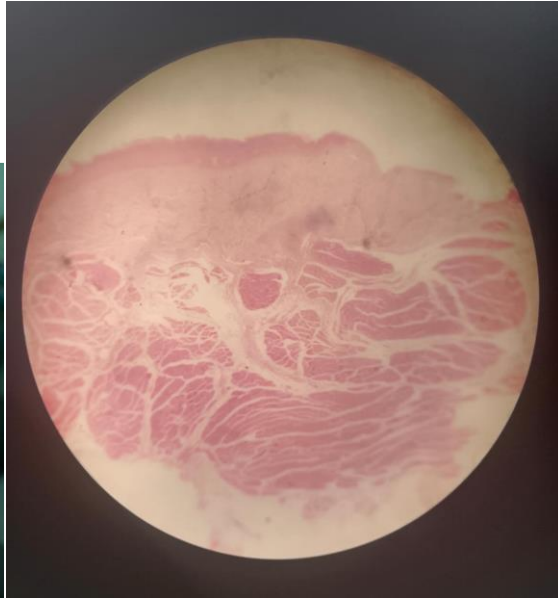

CLINICAL PHOTO

HISTO[PATHOLOGY

AMES DENTAL COLLEGE



AME'S DENTAL COLLEGE & HOSPITAL, RAICHUR.

(Recognized by Dental Council of India, New Delhi)

(Affiliated to Rajiv Gandhi University of Health Sciences, Bangalore)

RAICHUR - 584 101. Ph: 08532-240718, Fax: 08532-240718

Website: www.amedc.org.in

DEPARTMENT OF ORAL AND MAXILLOFACIAL PATHOLOGY

BIOPSY REPORT

NAME : mallikarjun **DATE :** 5/8/2026

AGE / SEX : 70/M **O.P.D. No :** 7439

Biopsy No : 176/26

Referred by : DR Swetha

MACROSCOPIC FINDINGS : Received formalin fixed tissue measuring 1 × 1 cm, greyish white in color, firm in consistency sent for processing.

MICROSCOPIC FINDINGS : The given tissue is stained with H and E stain shows thin stretched stratified squamous epithelium of variable thickness, the underlying connective tissue is dense with collagen fibres arranged as bundles, also shows few muscles, fat cells etc.

IMPRESSION : Correlating with clinical features, the above mentioned histological features are suggestive of ' ORAL SUBMUCOSA FIBROSIS '

Signature of Staff Incharge Signature of H.O.D

Department of Oral Pathology

AMES DENTAL COLLEGE RAICHUR