

Department of Oral Medicine and Radiology

SL.NO	NAME	AGE	DIAGNOSIS	IMAGE
1	Renuka	28F	Odontogenic keratocyst	
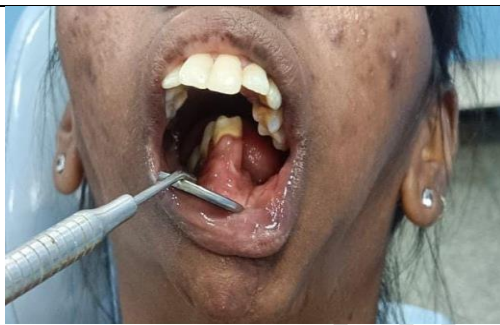

2	Muddaya Swamy	71M	Grade II smokers palate	
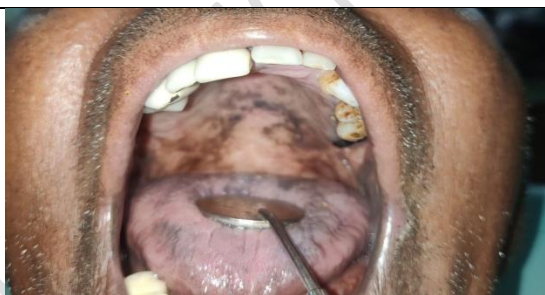

3	Nisar	60M	Homogenous leukoplakia with grade II smokers palate	
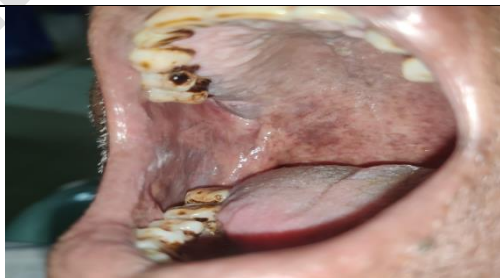

4	K.Bhavani	60F	Drug induced gingival enlargement	

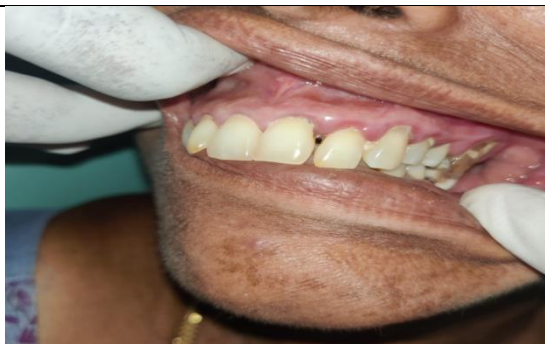

Department of Oral Medicine and Radiology

5	Mohammed Fhar khan	26M	Flourosis	
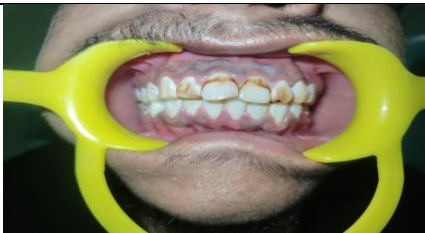

6	Nirmala	47F	Drug induced gingival enlargement	