

Department of Oral Medicine and Radiology

SL.NO	NAME	AGE	DIAGNOSIS	IMAGE
1	Ramalingamma	50 F	Homogeneous leukoplakia	
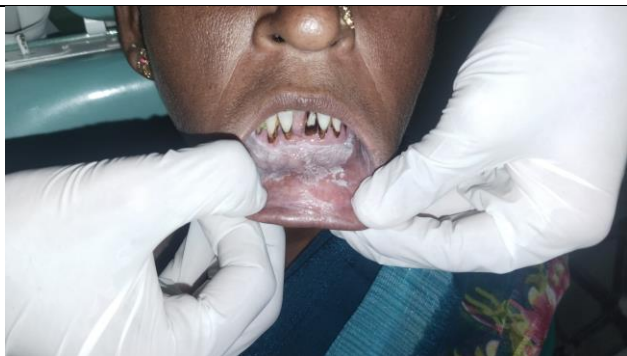

2	Syed Saiffudin	21 M	Homogenous leukoplakia	
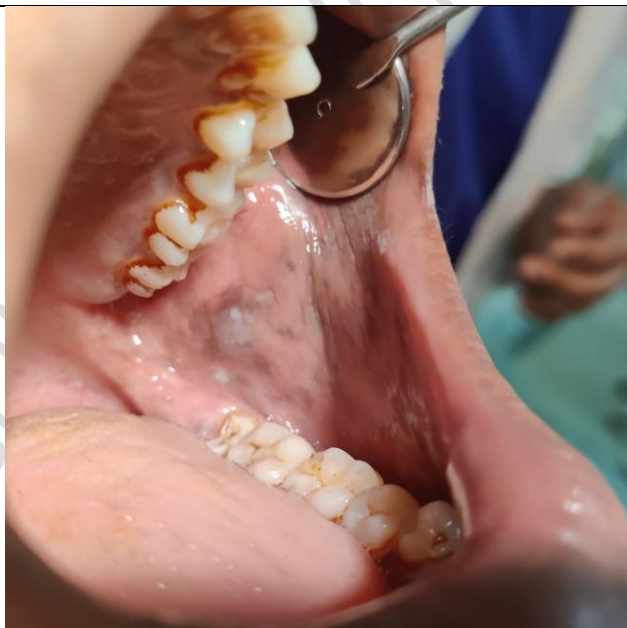

3	Muddaya Swami	71 M	Smokers Melanosis And smokers Palate	

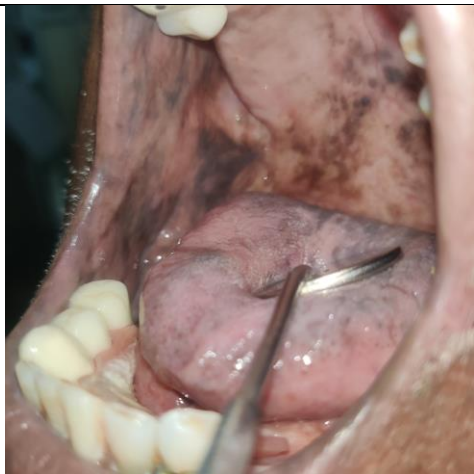

Department of Oral Medicine and Radiology

4	Meharumisa Begum	19 M	Tobbaco Pouch Keratosis	
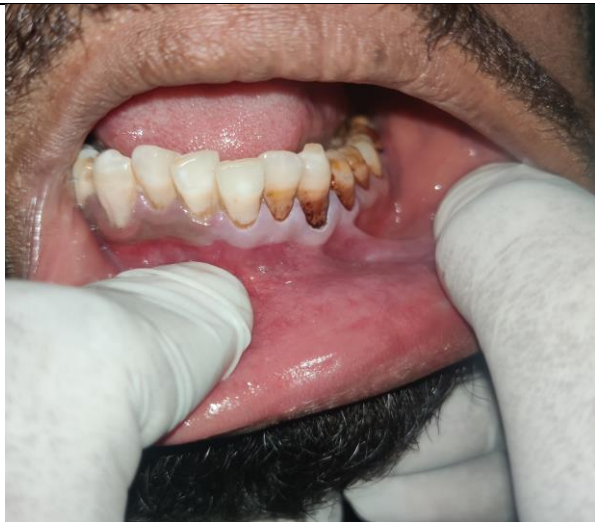

5	Parshuram	42M	Irritational Fibroma	

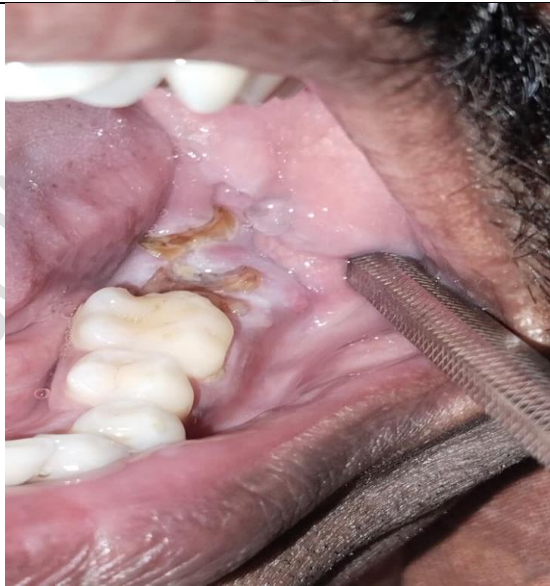

Department of Oral Medicine and Radiology

6	Naggamma	40 F	Inflammattory gingival enlargement	
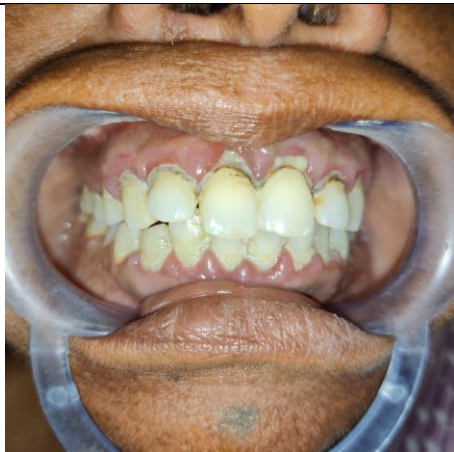

7	Syed Saifuddin	21M	Homogenous leukoplakia	