

SPECIAL CASES

DEPARTMENT OF CONSERVATIVE DENTISTRY AND ENDODONTICS

AMES DENTAL COLLEGE AND HOSPITAL, RAICHUR

CASE NO.1

2 CANALS FOUND IN LOWER LEFT FRONT TOOTH REGION (WITH RESPECT TO 32)

OPD NO: 7249

DATE: 21/07/2026

PATIENT NAME: MR PANDURANGA

AGE: 36 YEARS/MALE

ADDRESS: RAICHUR



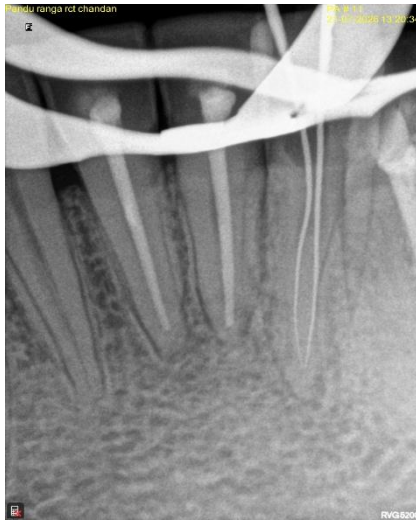

WORKING LENGTH DETERMINATION



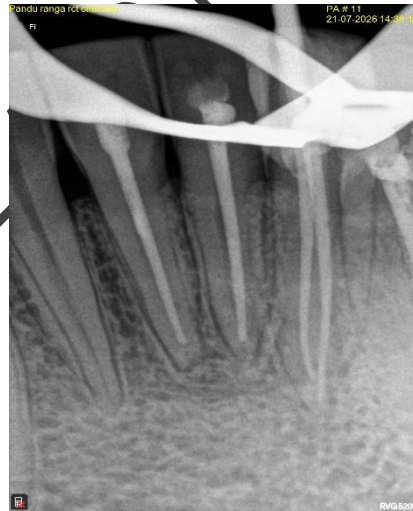

MASTER CONE SELECTION



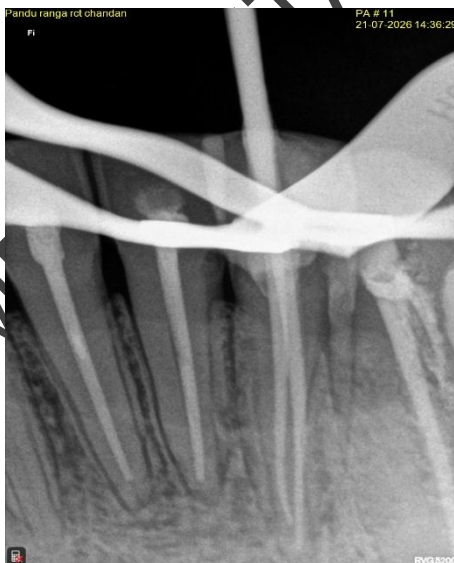

BIOCERAMIC SEALER OBTURATION



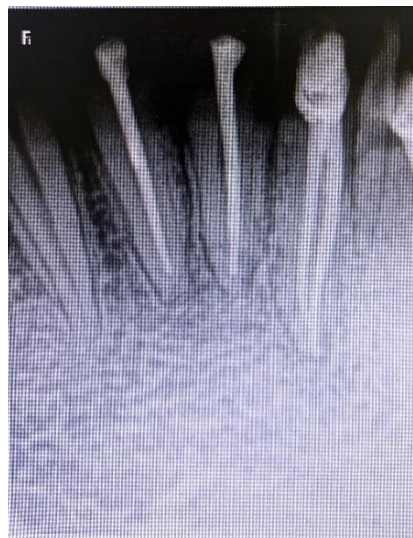

**OBTURATION FOLLOWED BY
POST ENDO DO RESTORATION**

SPECIAL CASES

DEPARTMENT OF CONSERVATIVE DENTISTRY AND ENDODONTICS

AMES DENTAL COLLEGE AND HOSPITAL, RAICHUR

CASE NO.2

**SEPERATED FILE RETRIVED FROM MESIO-BUCCAL CANAL AT THE LEVEL OF
MIDDLE TO APICAL THIRD WITH RESPECT TO 36**

OPD NO: 7568

DATE: 16/07/2026

PATIENT NAME: MS HEMA

AGE: 33 YEARS/FEMALE

ADDRESS: RAICHUR



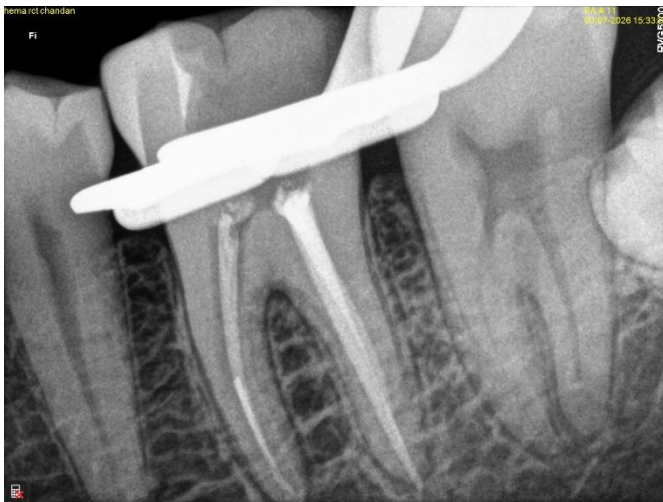

**INSTRUMENT SEPERATED AT
MESIOBUCCAL CANAL AT THE LEVEL OF
MIDDLE TO APICAL THIRD**



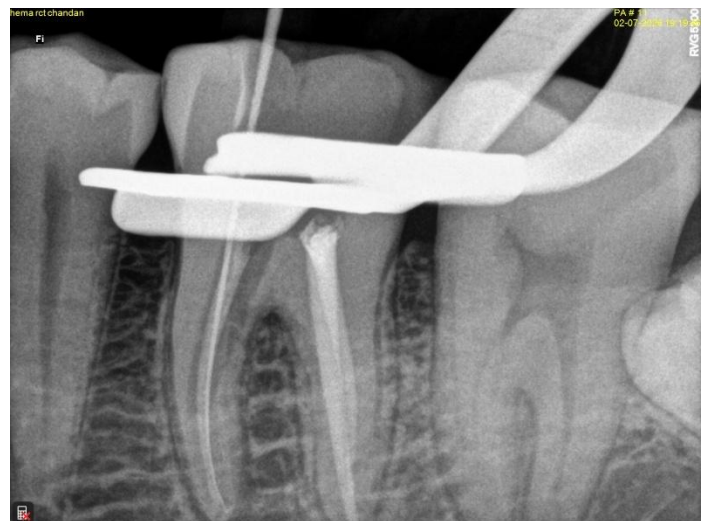

**SEPERATED INSTRUMENT RETRIVED AND
WORKING LENGTH RE-ESTABLISHED**



25/04 – 4 MM IN LENGTH MEASURED
POST RETRIVAL



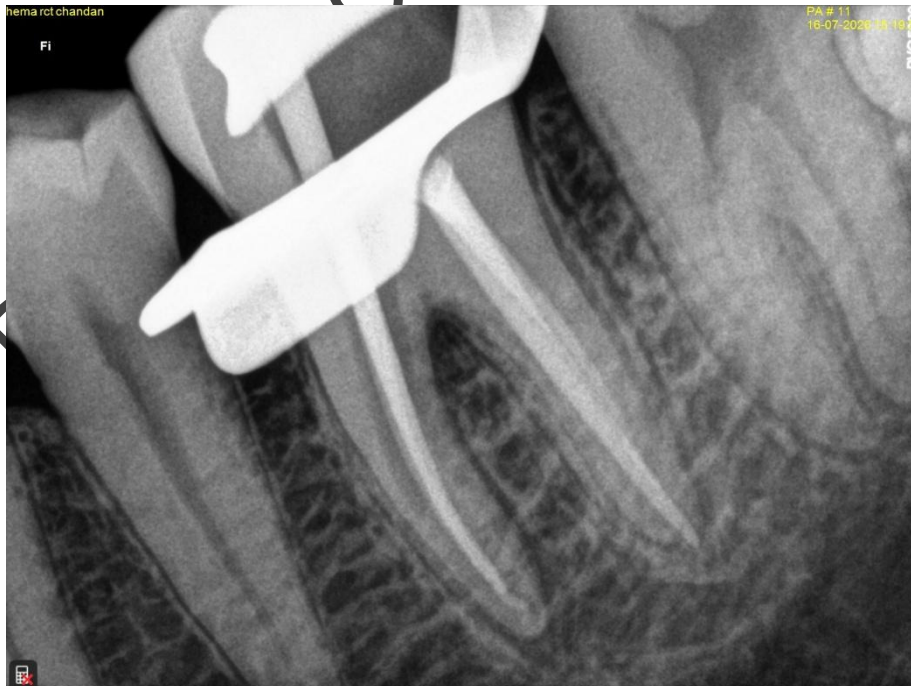

MASTER CONE SELECTION



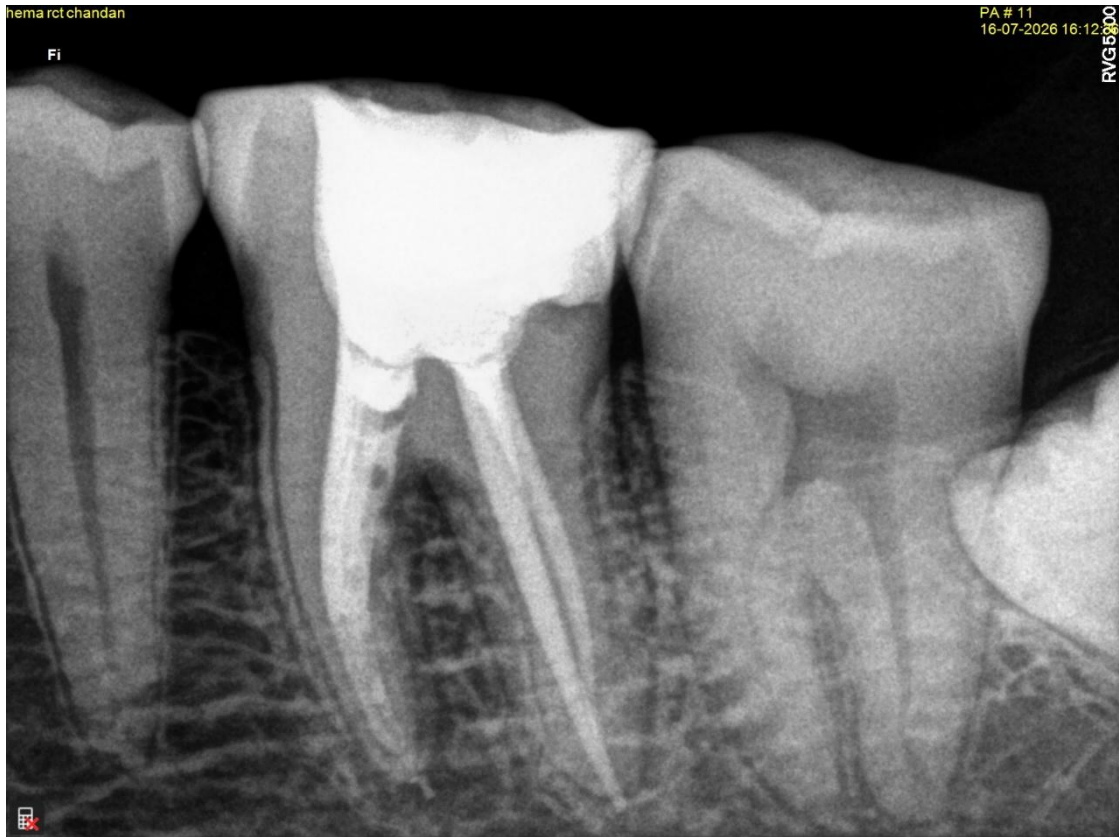

**BIOCERAMIC SEALER OBTURATION WITH POST
ENDO RESTORATION**

AMES DENTAL

SPECIAL CASES

DEPARTMENT OF CONSERVATIVE DENTISTRY AND ENDODONTICS

AMES DENTAL COLLEGE AND HOSPITAL, RAICHUR

CASE NO.3

**SEPERATED FILE RETRIVED FROM MESIO-BUCCAL CANAL AT THE LEVEL OF
MIDDLE TO APICAL THIRD WITH RESPECT TO 37**

OPD NO: 23596

DATE: 24/07/2026

PATIENT NAME: MS SHOBHA

AGE: 40 YEARS/FEMALE

ADDRESS: RAICHUR



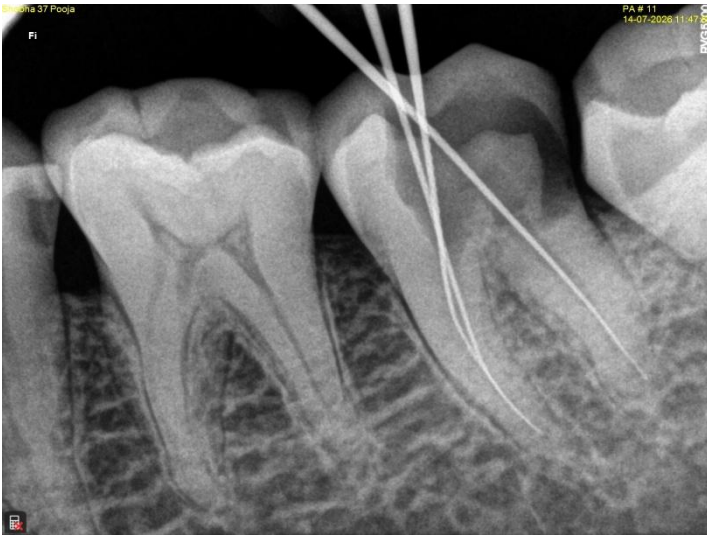

WORKING LENGTH DETERMINATION



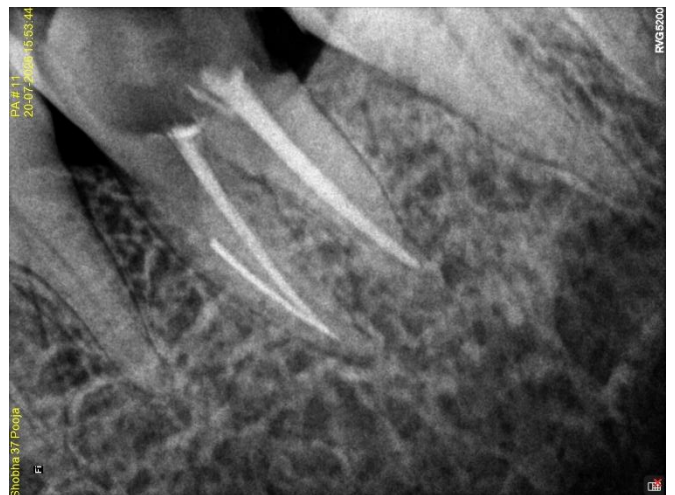

**INSTRUMENT SEPERATED AT
MESIOBUCCAL CANAL AT THE LEVEL OF
MIDDLE TO APICAL THIRD**



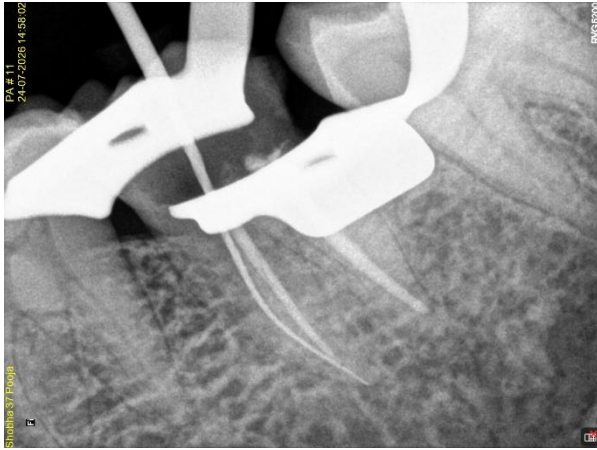

**SEPERATED INSTRUMENT RETRIVED AND
WORKING LENGTH RE-ESTABLISHED**



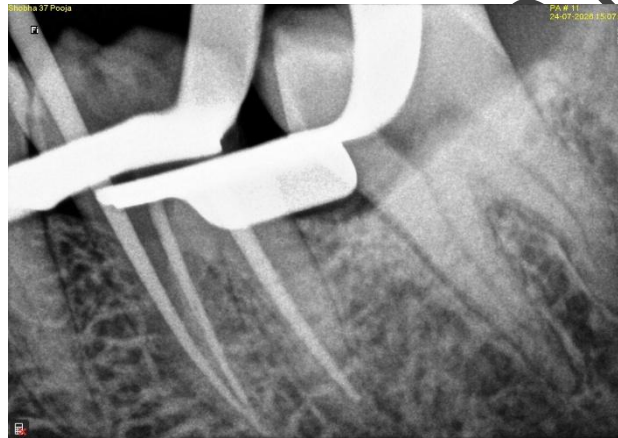

MASTER CONE SELECTION



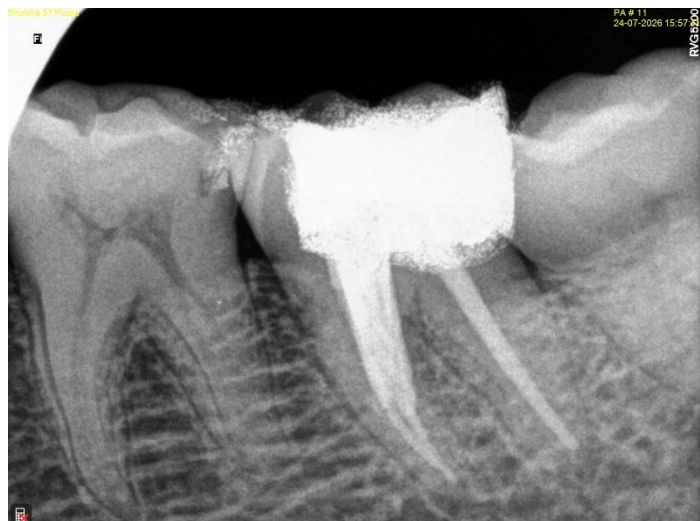

**BIOCERAMIC SEALER OBTURATION WITH POST
ENDO RESTORATION**

SPECIAL CASES

DEPARTMENT OF CONSERVATIVE DENTISTRY AND ENDODONTICS

AMES DENTAL COLLEGE AND HOSPITAL, RAICHUR

CASE NO.4

MB2 CANAL FOUND WITH RESPECT TO 28

OPD NO: 24692

DATE: 24 /07/2026

PATIENT NAME: MS HEMAVATHI

AGE: 40 YEARS/FEMALE

ADDRESS: RAICHUR



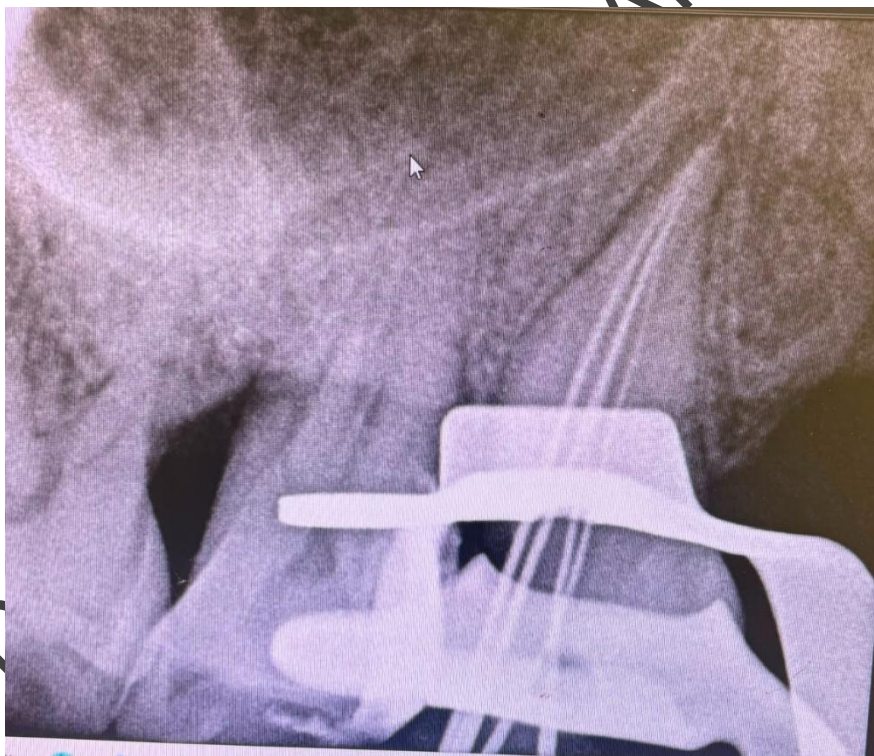

WORKING LENGTH DETERMINATION



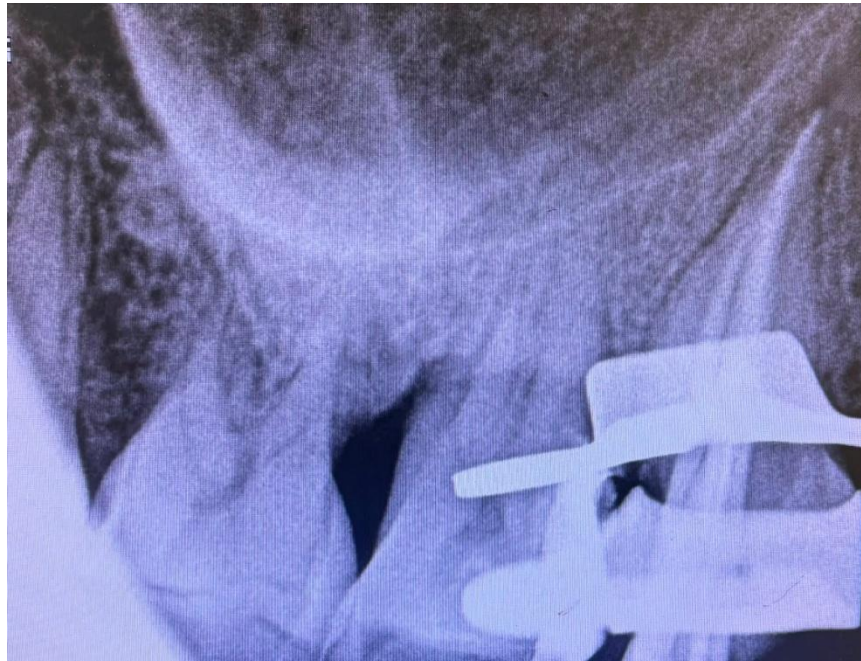

MASTER CONE SELECTION



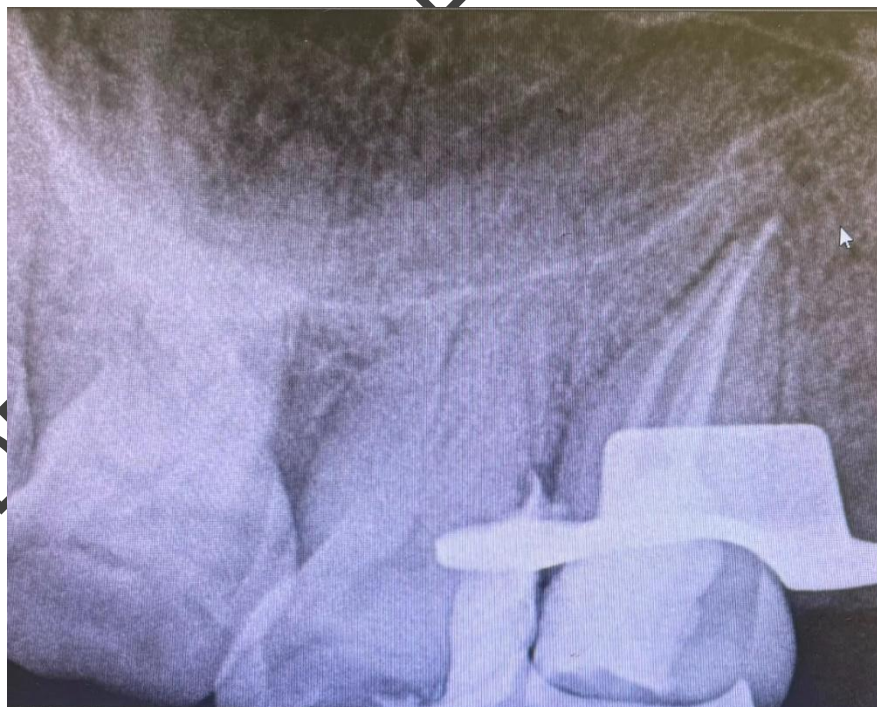

**BIOCERAMIC SEALER OBTURATION WITH POST
ENDO RESTORATION**

DEPARTMENT OF CONSERVATIVE DENTISTRY AND ENDODONTICS

AMES DENTAL COLLEGE AND HOSPITAL RAICHUR

CASE NO.5

MANAGEMENT OF AVULSED TOOTH IN UPPER FRONT REGION (21)

PATIENT DETAILS

Op no:18924

Name: LAVANYA

Date: 6/7/26

Age/Sex: 18/Female



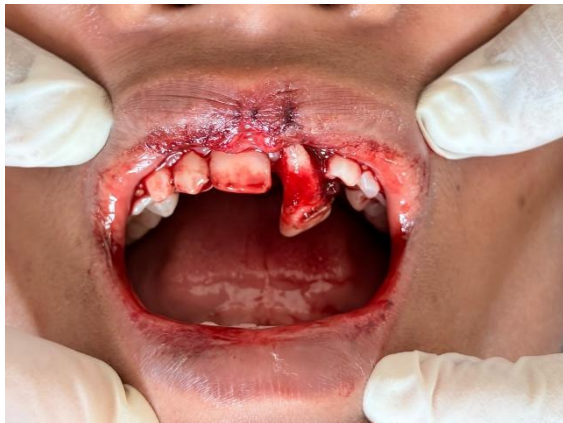

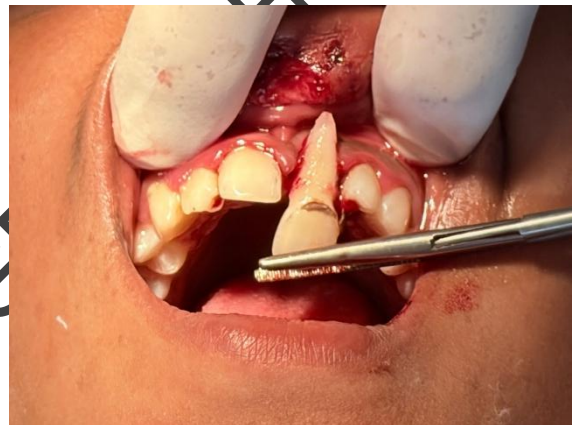

**PHOTOGRAPH SHOWING
AVULSED TOOTH**



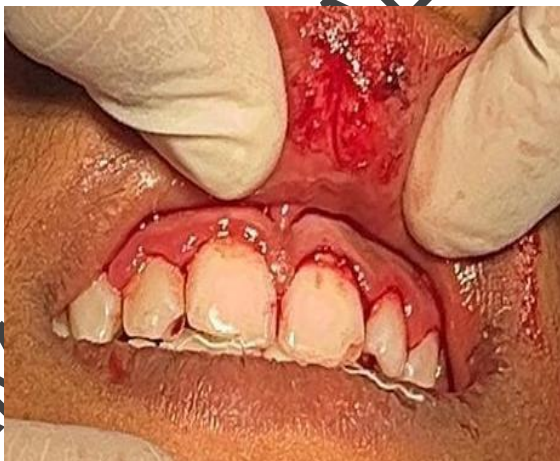

**REPOSITIONING OF AVULSED
TOOTH BACK TO SOCKET**



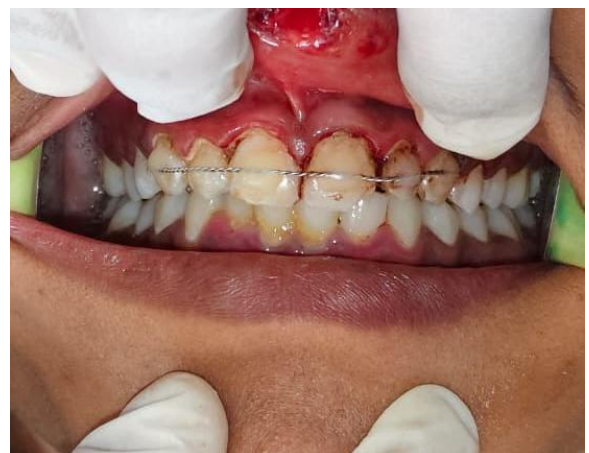

**SPLINITING FROM CANINE TO
CANINE**



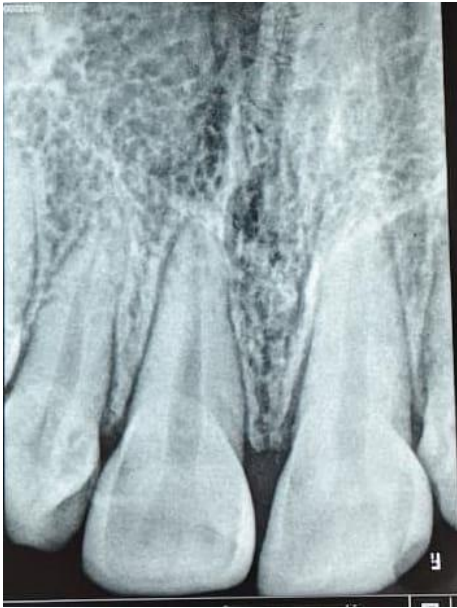

**RADIOGRAPH SHOWING
AFTER REPOSITIONING**



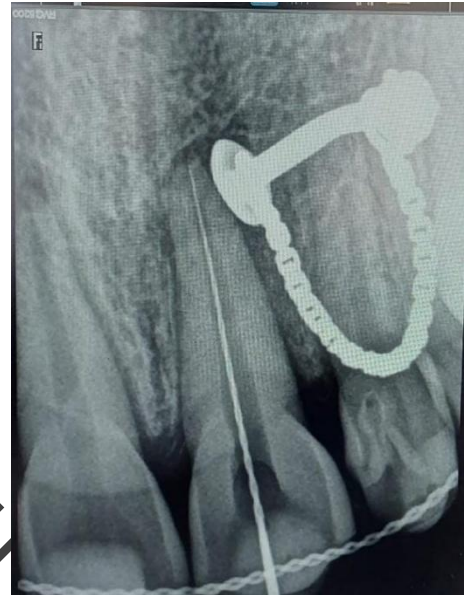

**WORKING LENGTH
DETERMINATION AFTER
SPLINTING**



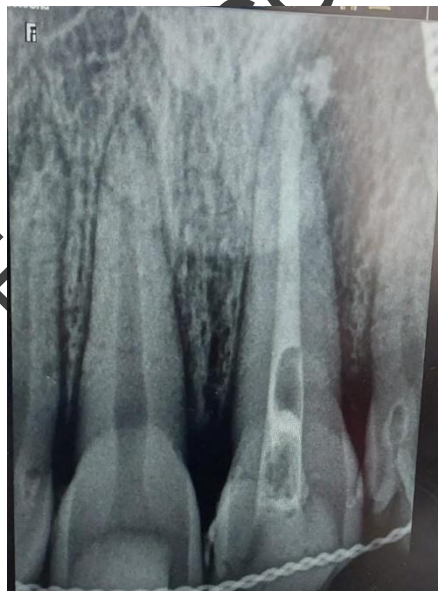

**RADIOGRAPH SHOWING
PLACEMENT OF
INTRACANAL**

AMES DENTAL COLLEGE AND HOSPITAL