

SPECIAL CASES

DEPARTMENT OF CONSERVATIVE DENTISTRY AND ENDODONTICS

AMES DENTAL COLLEGE AND HOSPITAL, RAICHUR

CASE NO.1

CORONAL PULPOTOMY IN SYMPTOMATIC REVERSIBLE PULPITIS WITH RESPECT TO 11 AND 21

OPD NO:20345

DATE:25/06/2026

PATIENT NAME: ANJINAYYA

AGE: 34 YEARS/MALE

ADDRESS: RAICHUR



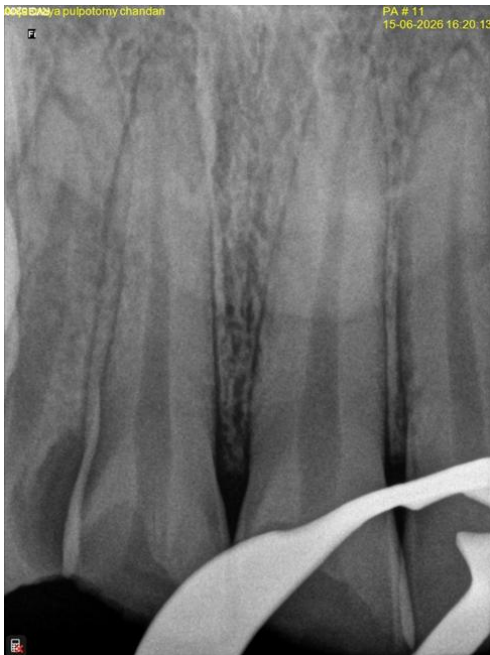

PRE-OPERATIVE RADIOGRAPH



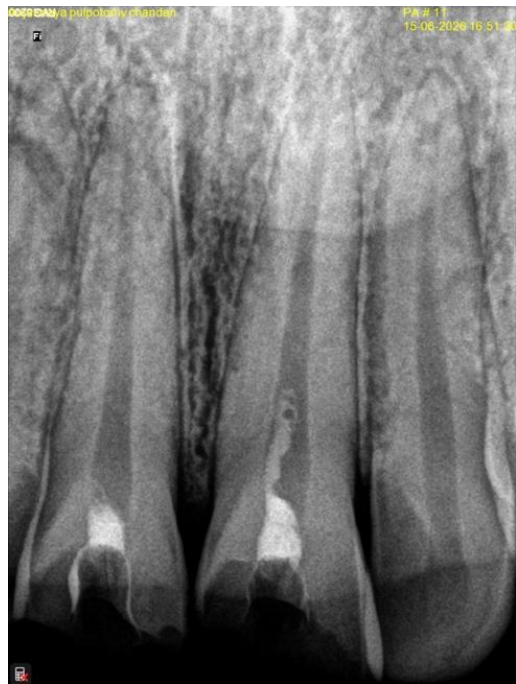

**POST-OPERATIVE
RADIOGRAPH AFTER MTA
PLACEMENT**



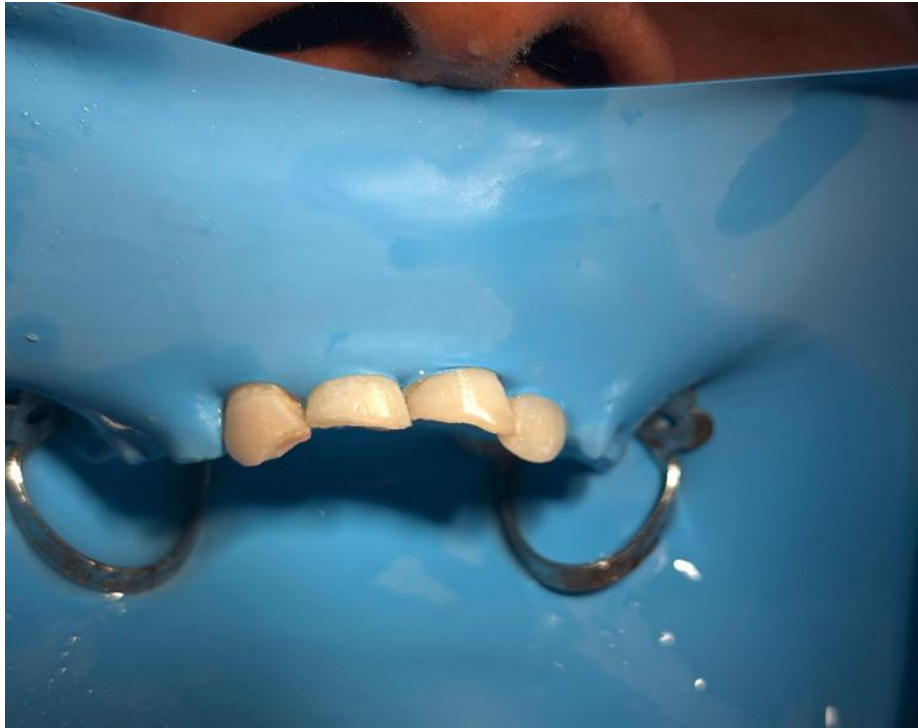

**ISOLATION PRIOR TO
COMPOSITE BUILDUP**



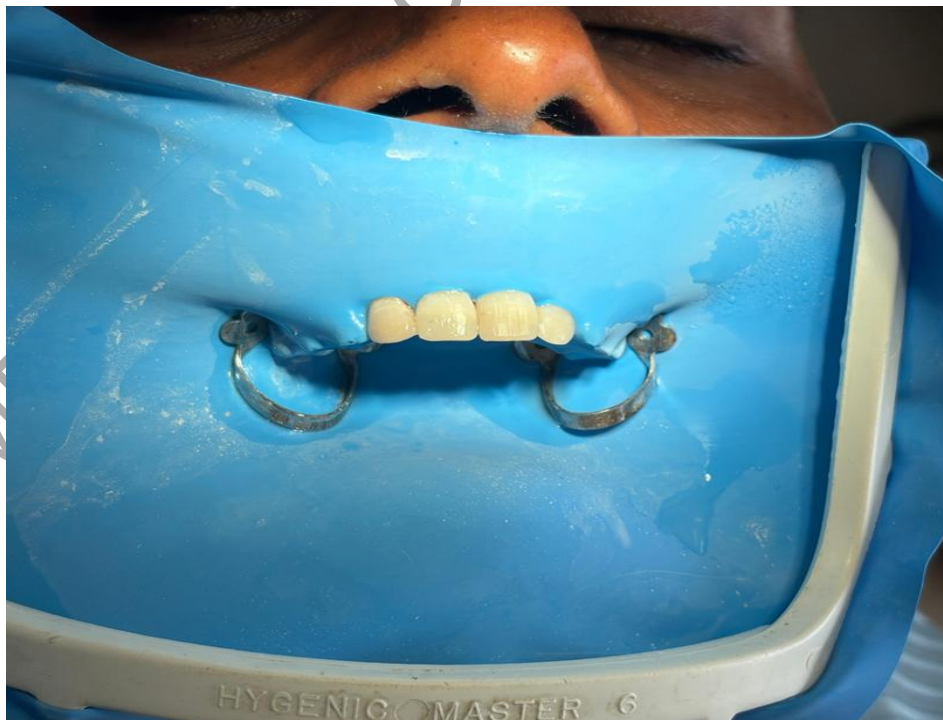

AFTER COMPOSITE BUILDUP



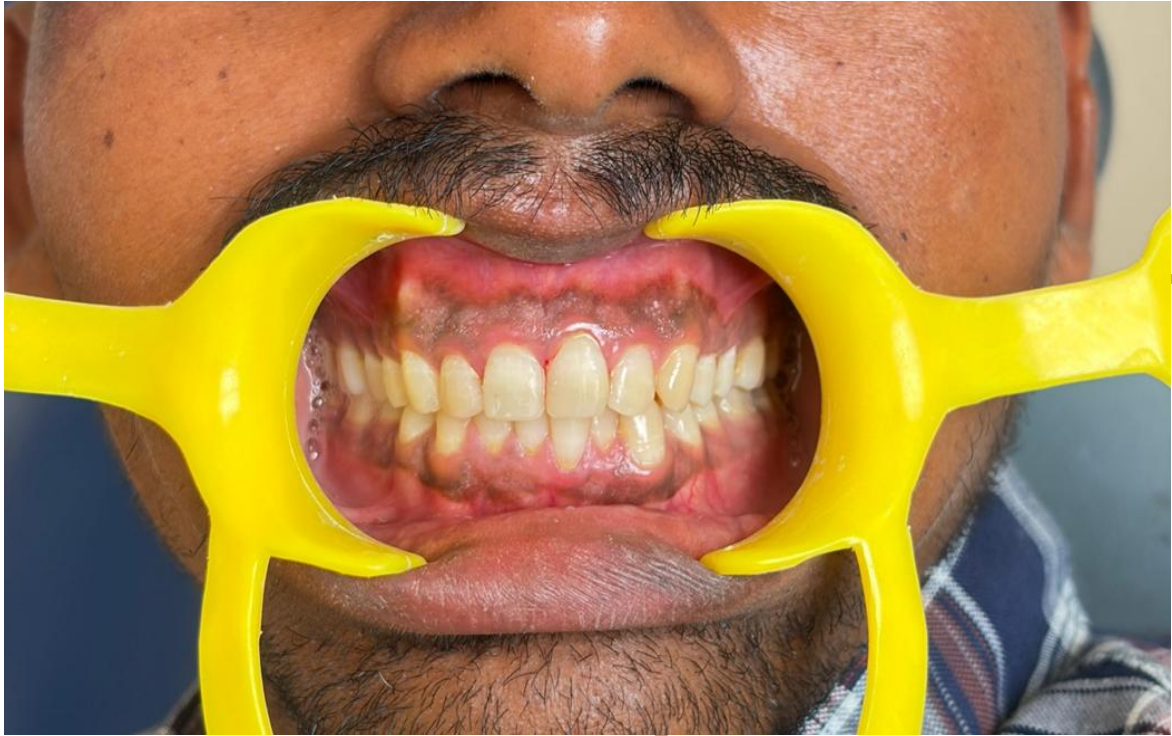

**FINAL PHOTOGRAPH AFTER FINISHING
AND POLISHING OF COMPOSITE
BUILDUP**

AMES DENTAL

SPECIAL CASES

DEPARTMENT OF CONSERVATIVE DENTISTRY AND ENDODONTICS

AMES DENTAL COLLEGE AND HOSPITAL, RAICHUR

CASE NO:2

TWO CANALS (LABIAL AND LINGUAL) IN MANDIBULAR CENTRAL INCISOR [31]

OPD NO:18617

DATE:16/06/2026

PATIENT NAME: JAMULAMMA

AGE: 37 YEARS/FEMALE

ADDRESS: RAICHUR



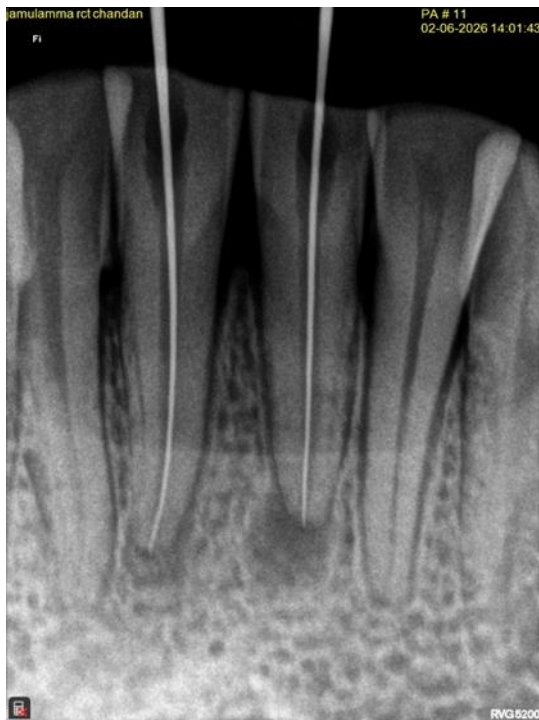

PRE-OPERATIVE RADIOGRAPH



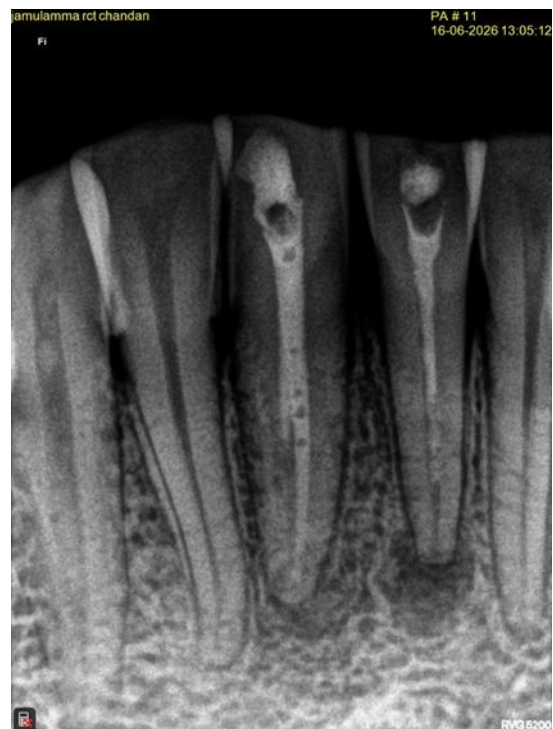

RADIOGRAPH AFTER INTRACANAL
MEDICAMENT PLACEMENT



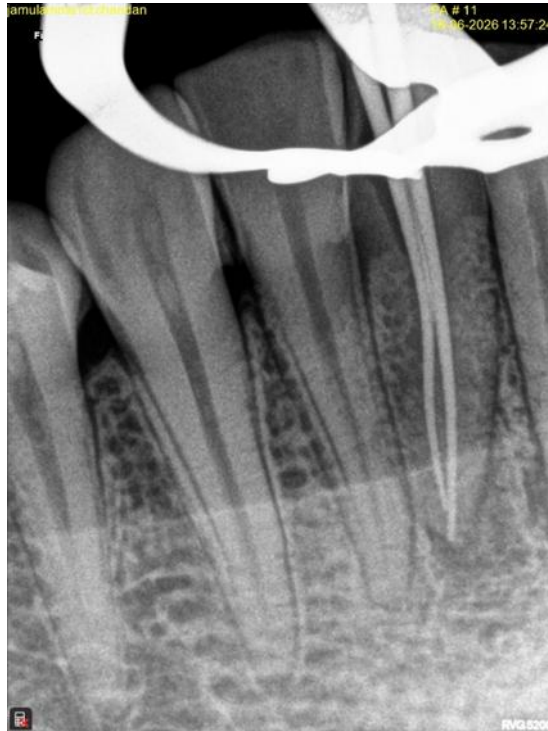

RADIOGRAPHIC CONFIRMATION OF
GUTTA PERCHA



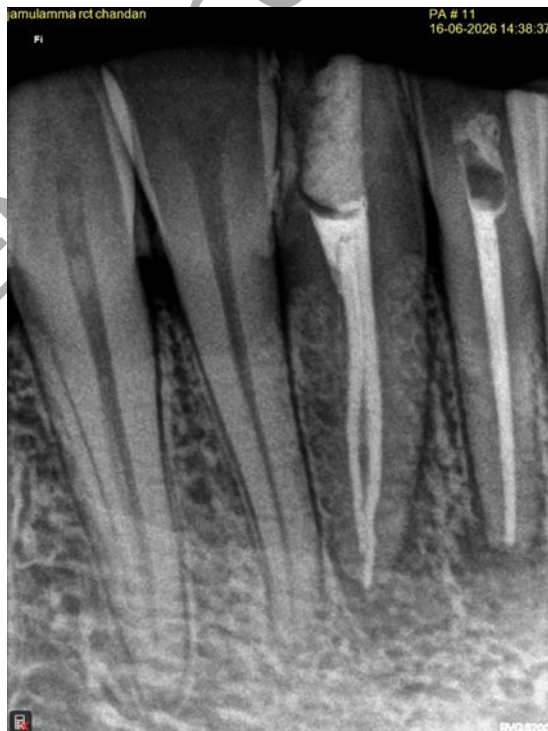

RADIOGRAPH AFTER OBTURATION

SPECIAL CASES

DEPARTMENT OF CONSERVATIVE DENTISTRY AND ENDODONTICS

AMES DENTAL COLLEGE AND HOSPITAL, RAICHUR

CASE NO:3

FIVE CANALS(MB1,MB2,DB,P1,P2) IN MAXILLARY 1ST MOLAR I.R.T 16

OPD NO:8022

Name : Sanghanabasava

AGE:27 YEARS/MALE

ADDRESS: RAICHUR



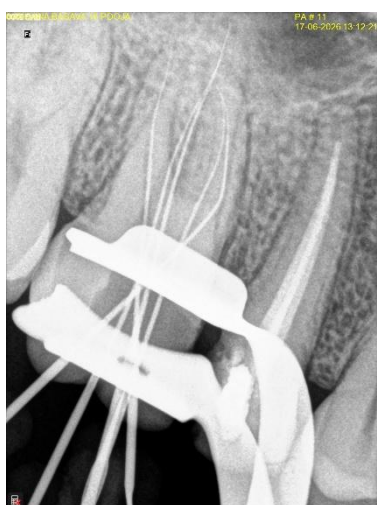

RADIOGRAPH SHOWING WORKING
LENGTH DETERMINATION



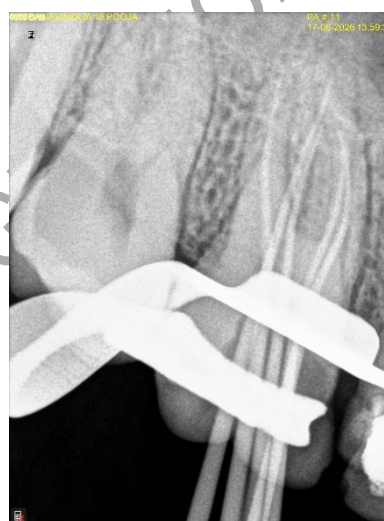

RADIOGRAPH SHOWING
MASTER CONE



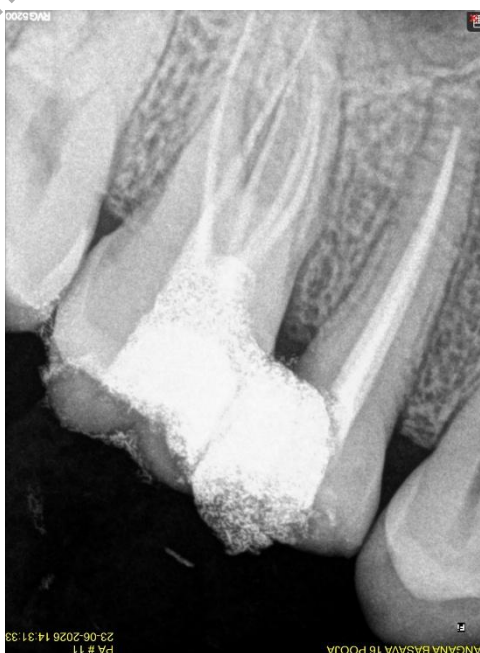

RADIOGRAPH SHOWING OBTURATON
WITH POST ENDO RESTORATION

CASE NO. 04

**SEMIDIRECT COMPOSITE ONLAY IN SYMPTOMATIC REVERSIBLE PULPITIS WITH
RESPECT TO 47**

OPD NO :28160

DATE : 02/06/2026

PATIENT NAME : AHMED HUSSAIN

AGE: 20 YEARS/ MALE

ADDRESS : RAICHUR



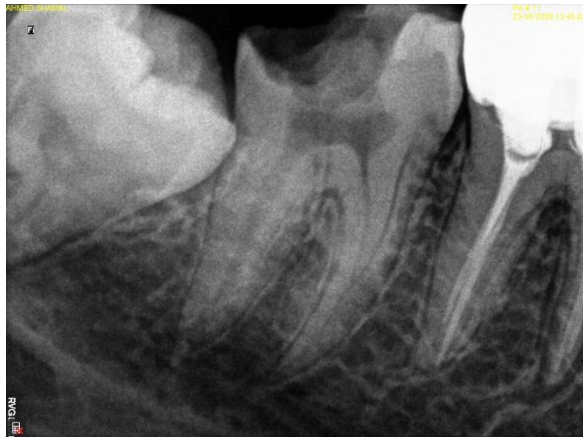

Preoperative radiograph w.r.t. 47



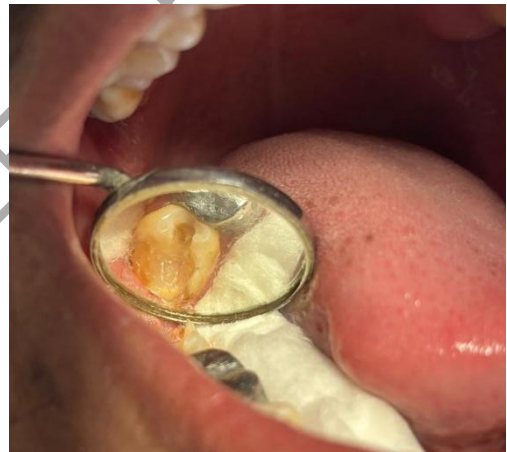

Preoperative Clinical Photograph w.r.t. 47



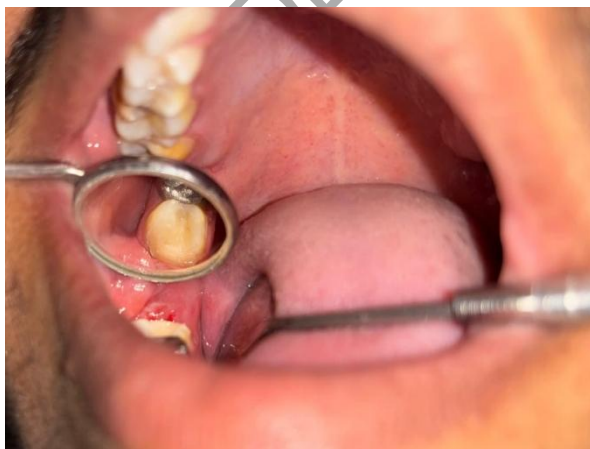

Light cure MTA placement & tooth preparation for composite Onlay



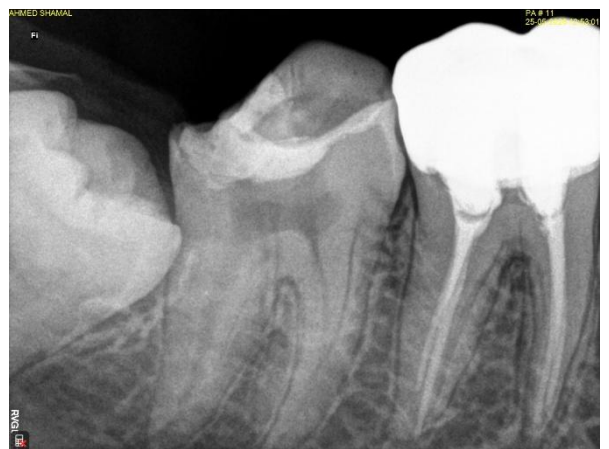

Radiograph after tooth preparation w.r.t. 47



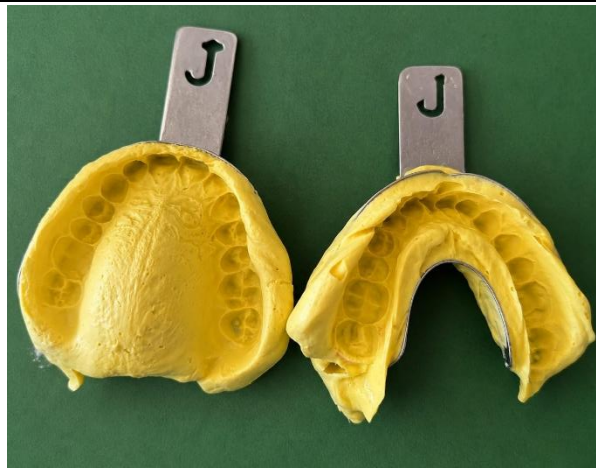

Alginate Impression of Upper & Lower Arch



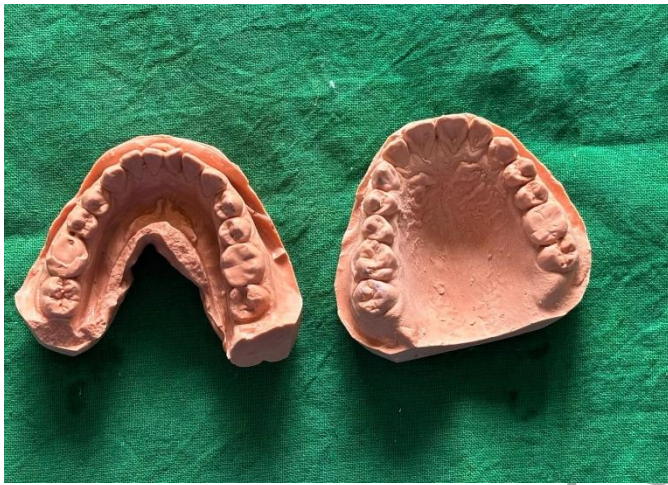

Maxillaary & Mandibular cast poured with
Die stone



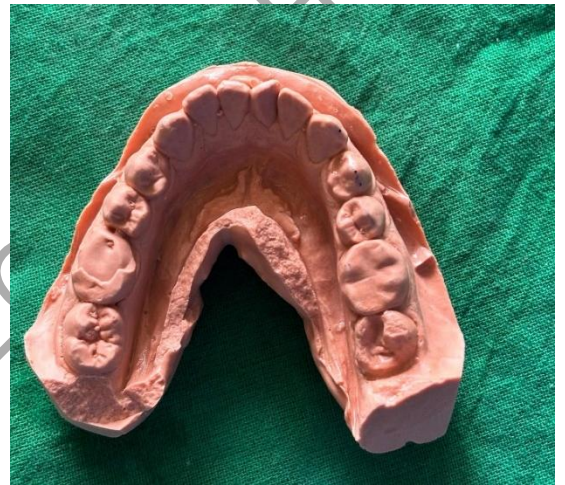

Mandibular cast



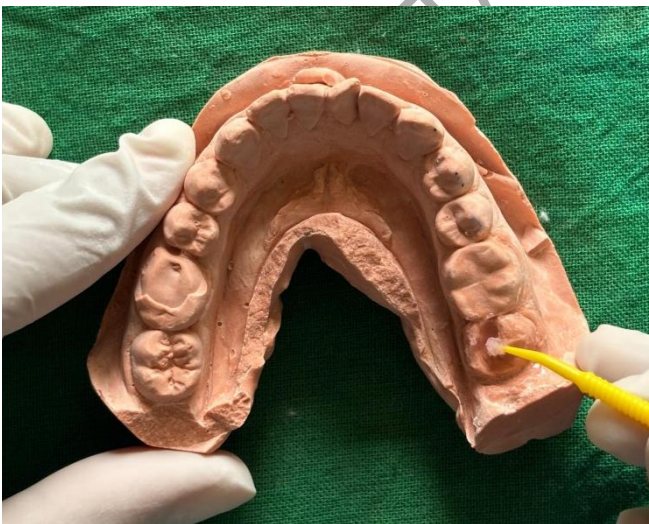

Separating media application



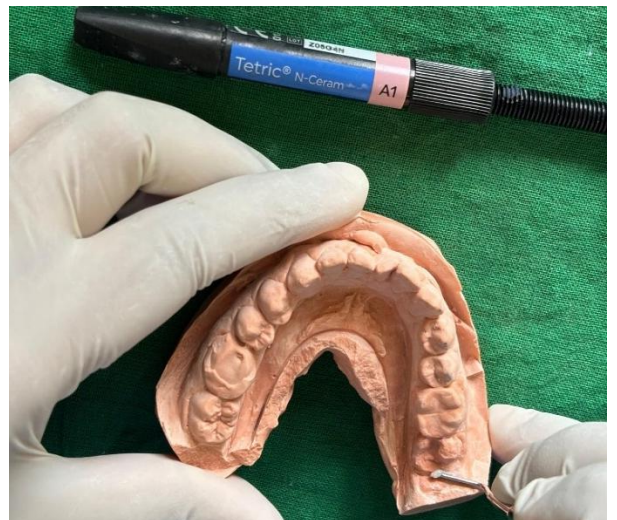

Composite Onlay Fabrication



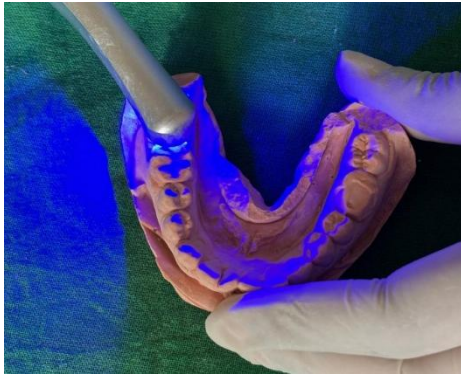

Curing of Composite Onlay



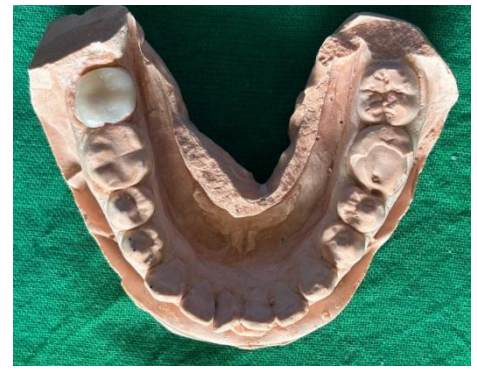

Composite Onlay after Fabrication



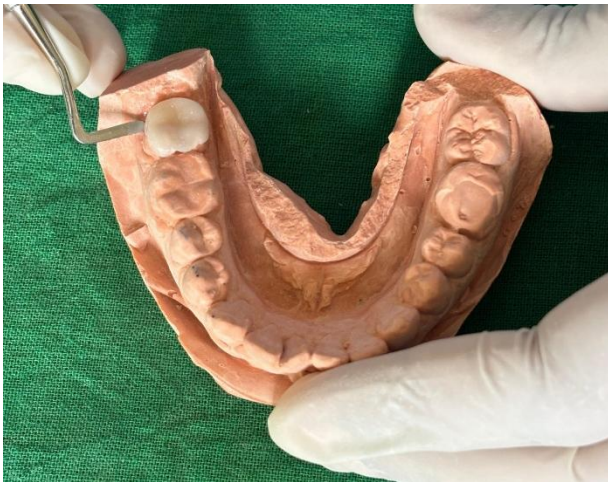

Onlay removal using sharp instrument



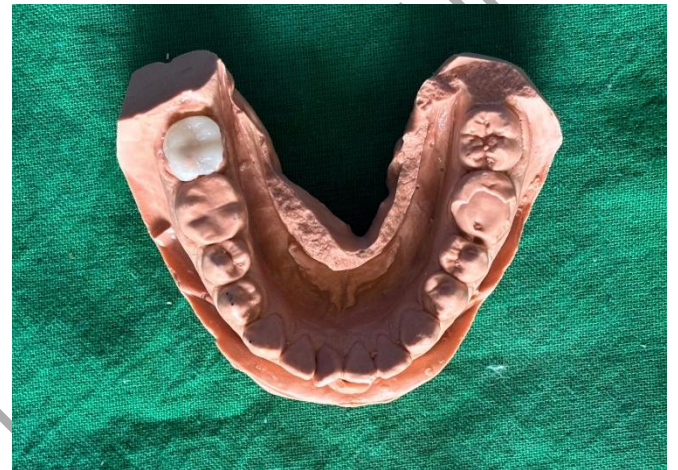

Onlay after polishing on cast



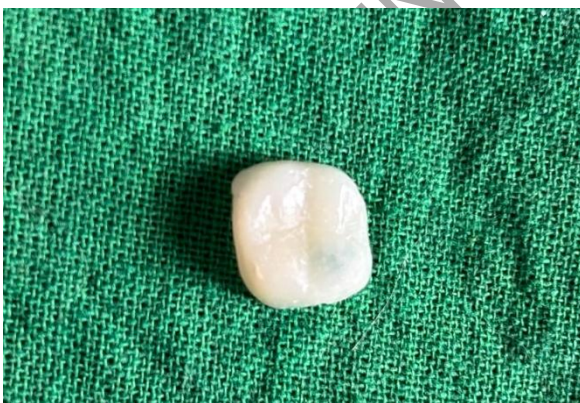

Composite Onlay w.r.t. 47



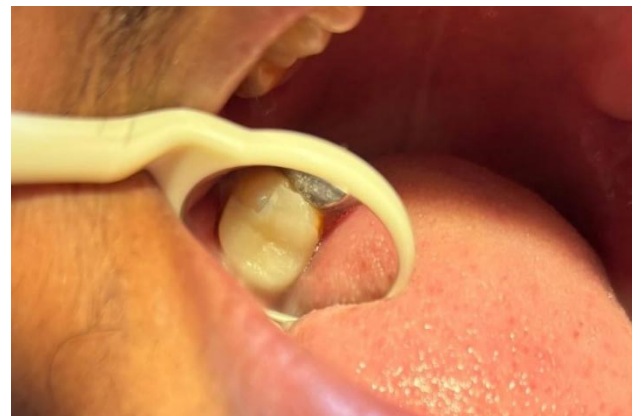

Checking Onlay adaptation on 47



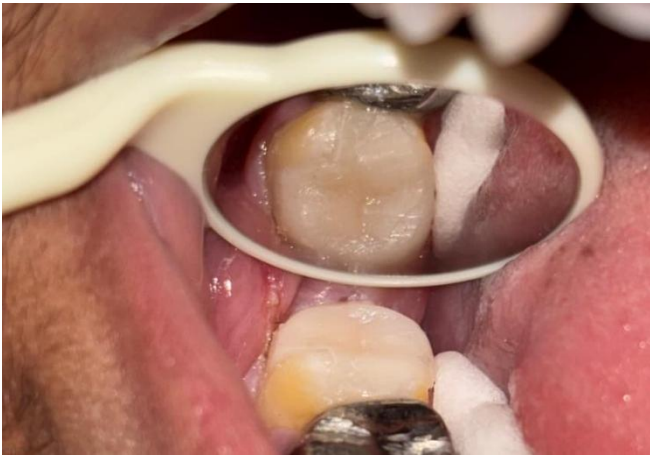

Composite Onlay cementation w.r.t. 47



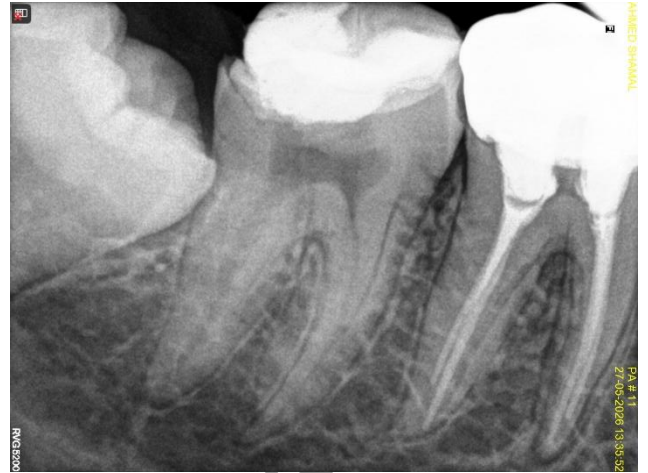

Postoperative Radiograph w.r.t. 47

AMES DENTAL COLLEGE

DEPARTMENT OF CONSERVATIVE DENTISTRY AND ENDODONTICS

AMES DENTAL COLLEGE AND HOSPITAL RAICHUR

CASE NO:5

MANAGEMENT OF VERTUCCI CLASS IV IN LOWER LEFT SECOND PREMOLAR

Op no: 42962

Name: Mahesh

Date: 6/6/26

Age/Sex: 42/Male



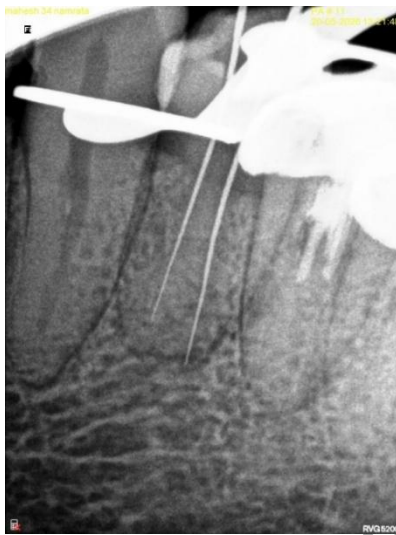

Working length and master cone radiograph irt 35



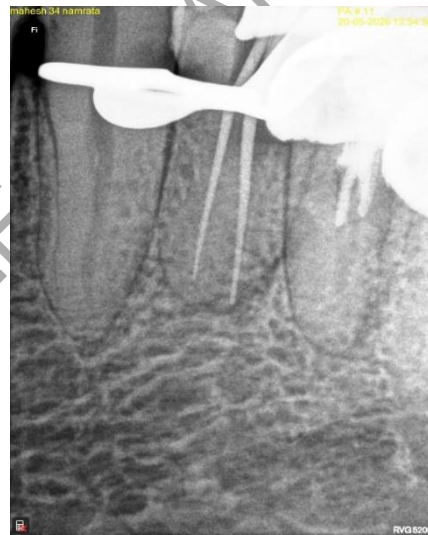

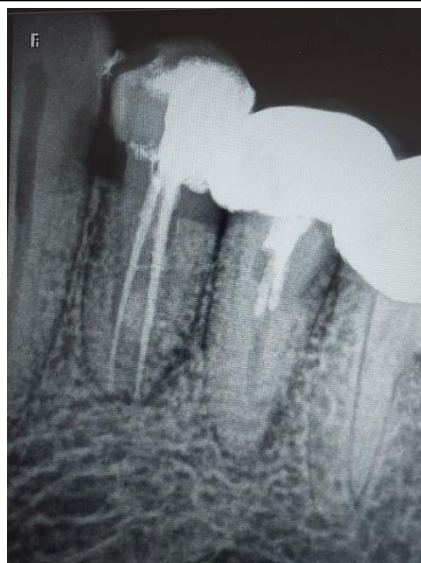

Obturation and post endo restoration radiograph irt 35