

SPECIAL CASES 1

**DEPARTMENT OF CONSERVATIVE DENTISTRY AND ENDODONTICS AMES DENTAL COLLEGE
AND HOSPITAL, RAICHUR**

c configuration canal with respect to 48



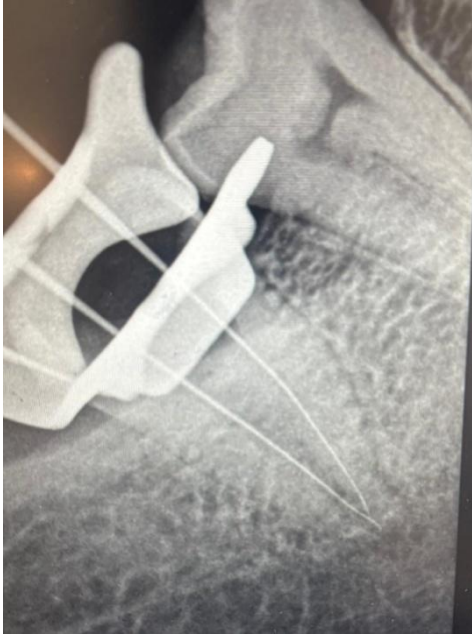

Access opening done and working
length determined irt 48



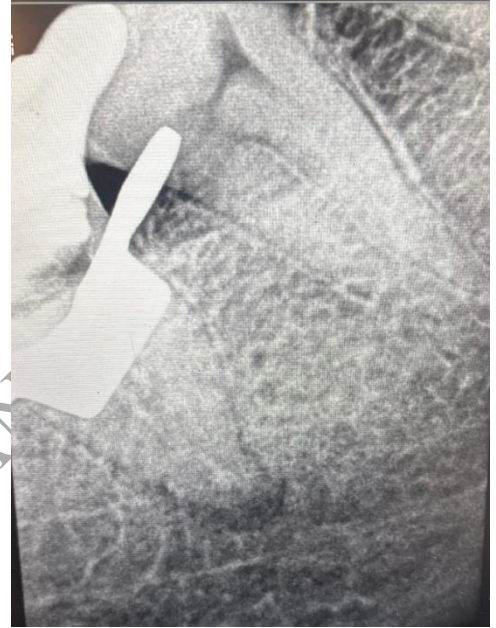

BMP done and intracanal medicament
placed irt 48



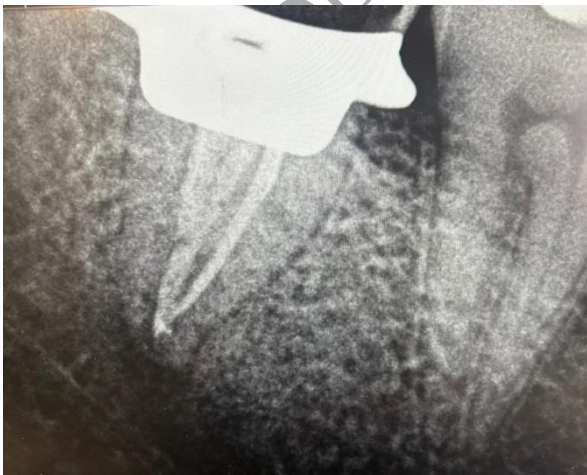

Obturation done with thermoplasticised
gutta percha irt 48

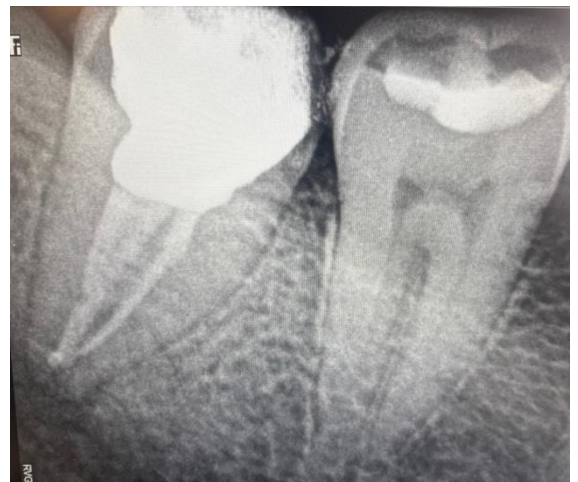

Post endodontic restoration done irt 48

SPECIAL CASES 2

DEPARTMENT OF CONSERVATIVE DENTISTRY AND ENDODONTICS AMES DENTAL COLLEGE AND HOSPITAL, RAICHUR

File retrieval with respect to 37



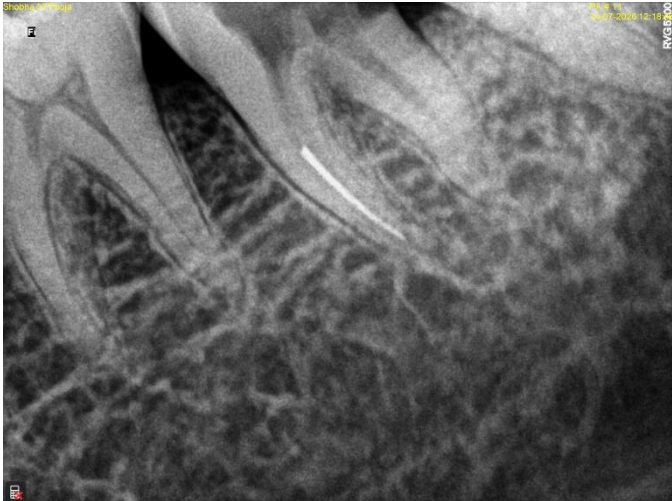

File separation with respect to 37



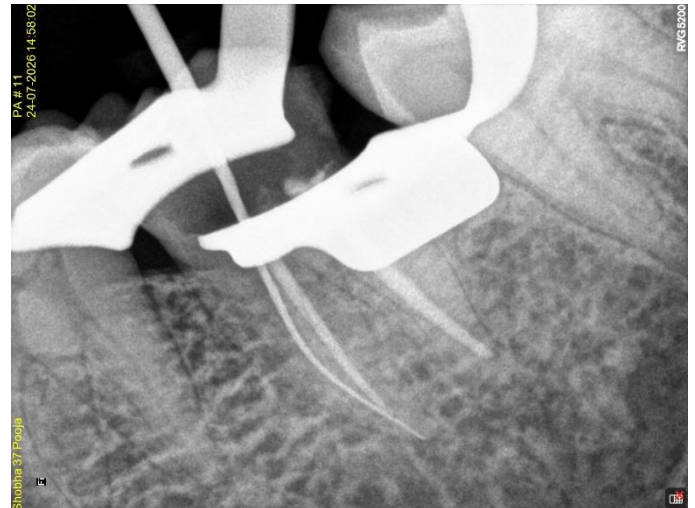

File retrieved and Working length determined



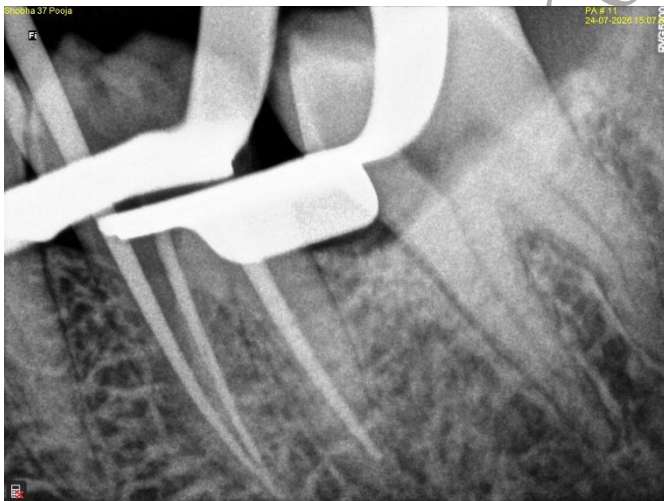

Mastercone selection with respect to 37



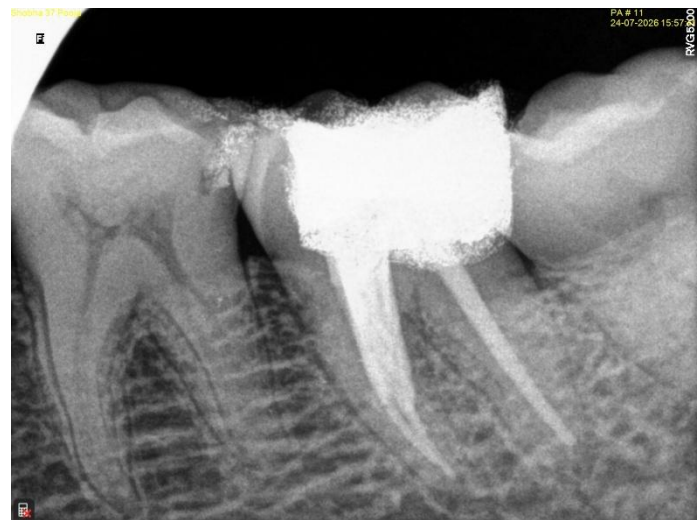

Obturation and Post endodontic restoration irt 37

SPECIAL CASES 3

DEPARTMENT OF CONSERVATIVE DENTISTRY AND ENDODONTICS AMES DENTAL COLLEGE AND HOSPITAL, RAICHUR

Internal Inflammatory resorption and perforation irt 46



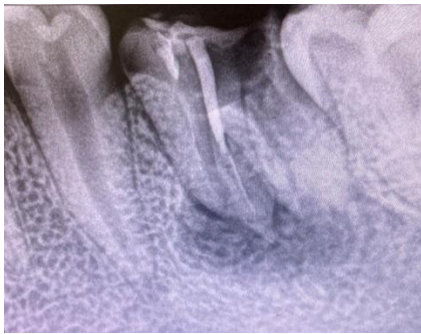

Perforation and Internal
resorption irt 46



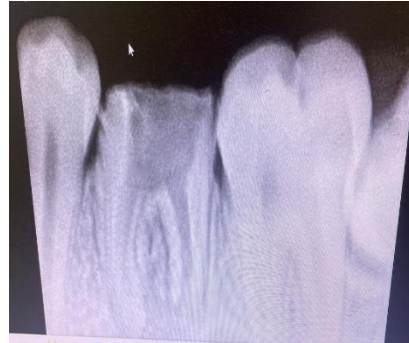

Gutta percha removal done irt 46

SPECIAL

CASES 1



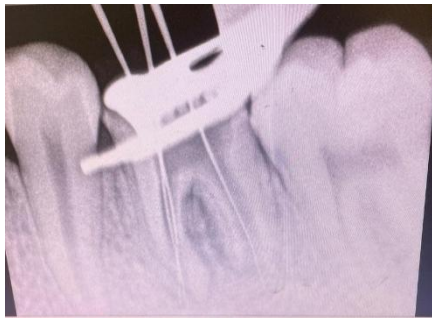

Working length determination
done irt 46



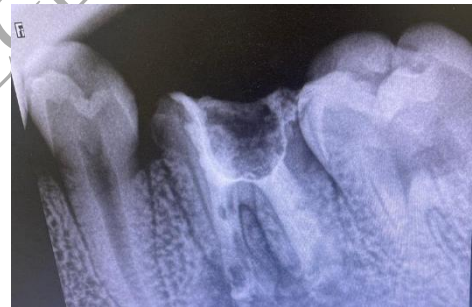

Intracanal medicament placed irt
46

DEPARTMENT OF CONSERVATIVE DENTISTRY AND

ENDODONTICS AMES



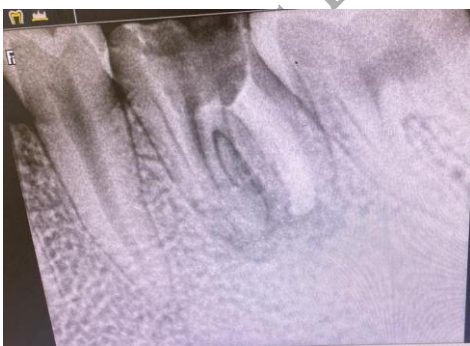

MTA obturation done in distal
canal irt 46



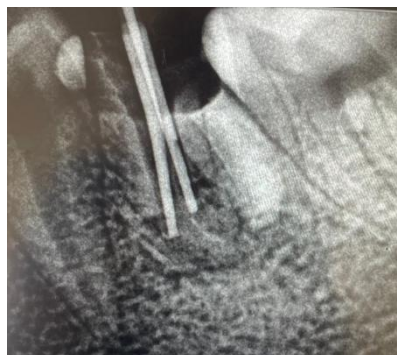

Master cone placed in mesial
canal irt 46



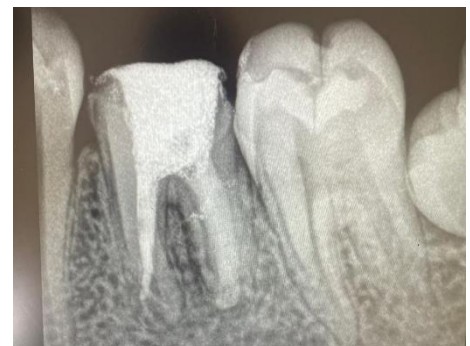

Obturation and post endo
restoration done irt 46

SPECIAL CASES 4

DEPARTMENT OF CONSERVATIVE DENTISTRY AND ENDODONTICS AMES DENTAL COLLEGE AND HOSPITAL, RAICHUR

Midline diastem closure irt 11 and 21



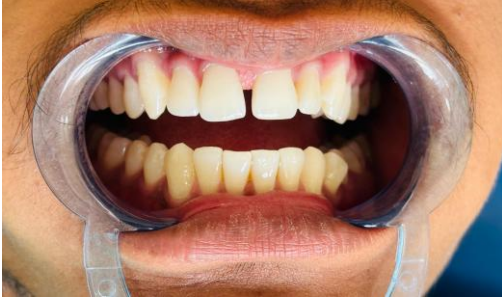

Preoperative photograph irt 11 and 21



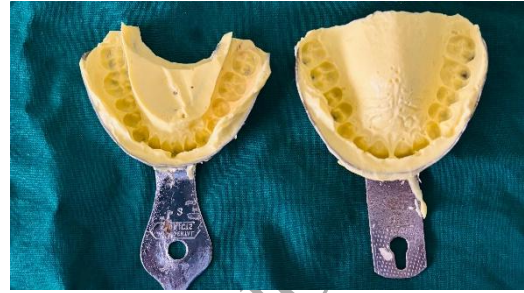

Maxillary and mandibular Alginate impression



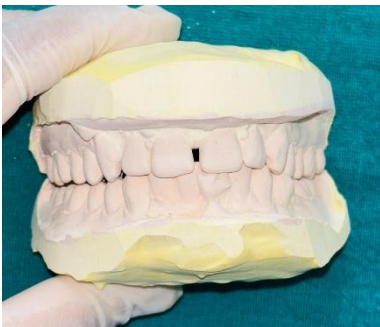

Articulated diagnostic casts showing the maxillary and mandibular arches



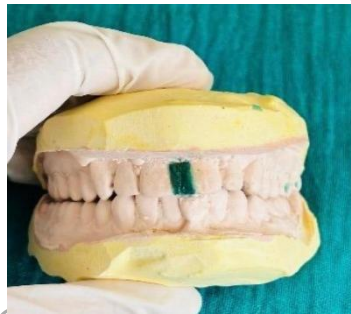

Mock buildup with inlay wax on diagnostic cast irt 11 and 21



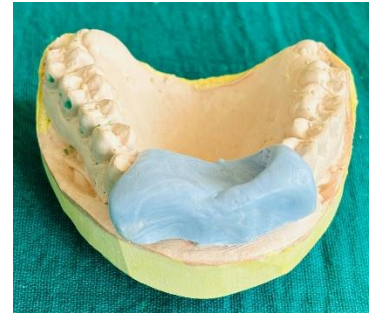

Palatal shelf preparation using putty impression irt 11 and 21

SPECIAL CASES 4



Palatal shelf fabricated on the diagnostic cast



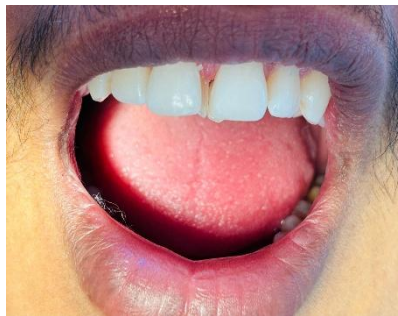

Palatal shelf build up with flowable composite irt 11 and 21



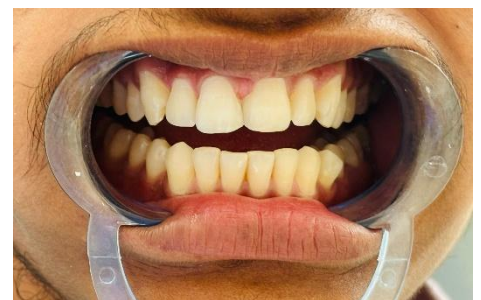

Postoperative photograph irt 11 and 21

SPECIAL CASES 5

DEPARTMENT OF CONSERVATIVE DENTISTRY AND ENDODONTICS AMES DENTAL COLLEGE AND HOSPITAL, RAICHUR

Anterior buildup w.r.t. 21,22,23:



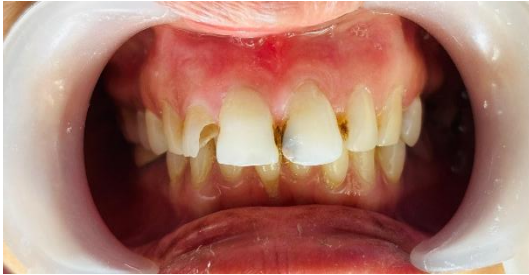

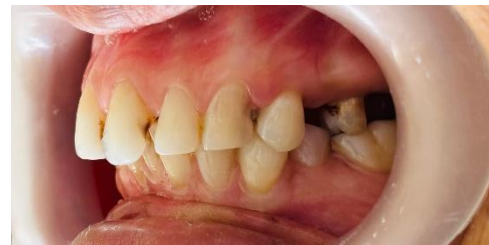

PREOPERATIVE PHOTOGRAPHS



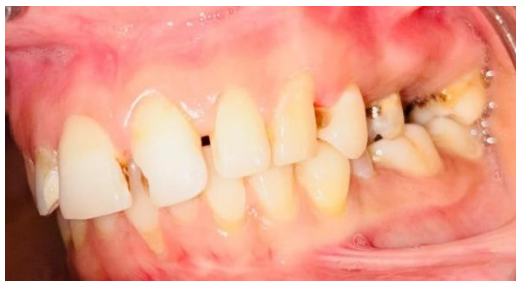

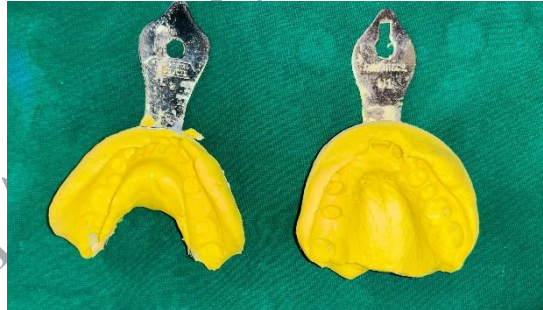

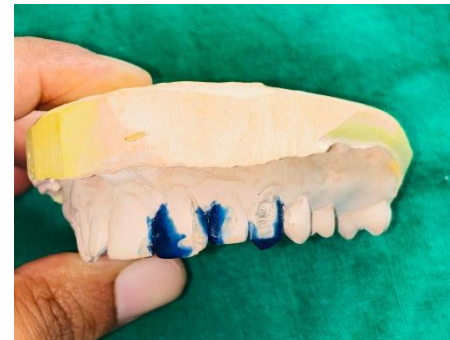

IMPRESSION AND DIAGNOSTIC MOCKUP



PUTTY INDEX



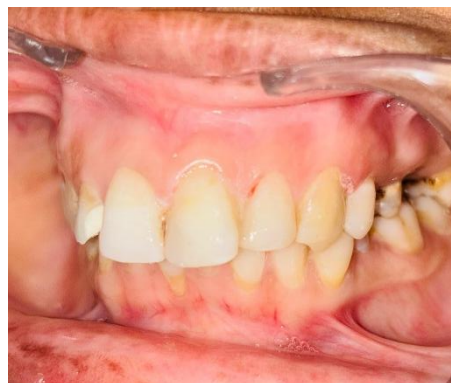

POSTOPERATIVE PHOTOGRAPH